

Myths vs. Realities: Root Coverage Grafting Drs. Edward P. Allen & W. Peter Nordland

Interdisciplinary Plan to Enhance Hard & Soft Tissue Profiles Drs. Sergio Rubinstein, Maurice Salama, Henry Salama, David Garber, and Mark Jacob

- T. M.M.

Net-"Working" Beyond Expectations Dr. Hamada Makarita

WINTER 2012

American Academy of Cosmetic Dentistry*

Bulk, Sculpt & Cure with Tetric EvoCeram[®] Bulk Fill

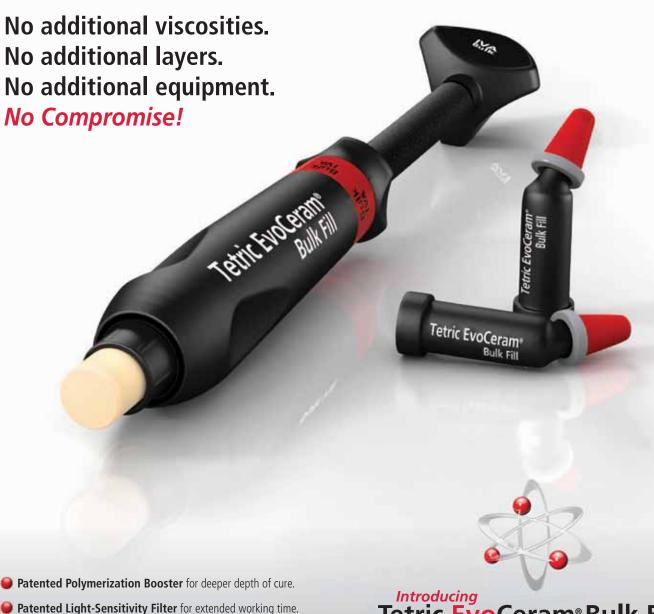

Tetric EvoCeram[®] Bulk Fill NANO-HYBRID COMPOSITE RESTORATIVE





Call us toll free at 1-800-533-6825 in the U.S., 1-800-263-8182 in Canada. © 2011 Ivoclar Vivadent, Inc. Tetric EvoCeram is a registered trademark of Ivoclar Vivadent.

ivoclarvivadent.com

Patented Shrinkage Stress Relievers ensure superior marginal integrity.



A PUBLICATION OF THE

AMERICAN ACADEMY OF COSMETIC DENTISTRY

EDITOR-IN-CHIEF

MANAGING EDITOR Tracy Skenandore, tracys@aacd.com EDITORIAL ASSISTANT Denise Sheriff, denises@aacd.com ART DIRECTOR Lynnette Rogers, lynnetter@aacd.com GRAPHIC DESIGNER Elizabeth Kiracofe, elizabethk@aacd.com EDITORIAL CONSULTANT Juliette Kurtz, publications@aacd.com MANUSCRIPT **DEVELOPMENT LIAISON** MEMBERSHIP AND MARKETING DIRECTOR Michael DiFrisco, michaeld@aacd.com ADVERTISING AND SPONSORSHIP DIRECTOR OF STRATEGIC PARTNERSHIPS Jeff Roach, jeffr@aacd.com

Edward Lowe, DMD, AAACD Vancouver, BC, Canada, edlowe@mac.com

Allison DiMatteo, MPS, adimatteo720@centrainy.twcbc.com

CONTRIBUTING EDITORS

Scott W. Finlay, DDS, FAGD, FAACD, Arnold, MD Julie M. Gillis, DDS, AAACD, Grand Junction, CO James H. Hastings, DDS, AAACD, Placerville, CA James H. Peyton, DDS, FAACD, Bakersfield, CA Nelson A. Rego, CDT, AAACD, Santa Fe Springs, CA Gregory B. Wright, DDS, FAACD, Southlake, TX

EDITORIAL MISSION

The mission of the Journal of Cosmetic Dentistry is to educate AACD members, as well as other professionals in the field, on the art and science of cosmetic dentistry. We will endeavor to do this by publishing well-researched, peer-reviewed articles accompanied by high-quality. comprehensive clinical imagery. The objective is to enhance readers' knowledge and skills while showcasing the latest cosmetic techniques and procedures. The Journal of Cosmetic Dentistry will strive to help readers become better clinicians, so they can offer their patients the bestand most responsible—treatment possible.

AACD OFFICE

CHIEF EXECUTIVE OFFICER **Fd** Simeone 402 West Wilson Street, Madison, WI 53703

800.543.9220 • 608.222.8583 fax 608.222.9540 • info@aacd.com • www.aacd.com

Advertising: 800.543.9220 • 608.222.8583 or jeffr@aacd.com Editorial: 800.543.9220 • 608.222.8583 or publications@aacd.com

EDITORIAL REVIEW BOARD

Pinhas Adar, MDT, CDT, Marietta, GA Naoki Aiba, CDT, Monterey, CA Gary Alex, DMD, AAACD, Huntington, NY Edward P. Allen, DDS, PhD, Huntington, NY Elizabeth M. Bakeman, DDS, FAACD, Grand Rapids, MI Oliver Brix, MDT, Kelkheim, Germany Christian Coachman, DDS, CDT, Sáo Paulo, Brazil Michael W. Davis, DDS, Santa Fe, NM Gerald E. Denehy, DDS, Iowa City, IA Newton Fahl Jr., DDS, MS, Curitiba-PR, Brazil Hugh D. Flax, DDS, AAACD, Atlanta, GA David A. Garber, DMD, Atlanta, GA Ronald E. Goldstein, DDS, FACD, FICD, Atlanta, GA Dan Holtzclaw, DDS, MS, Austin, TX Steve D. Hoofard, CDT, AAACD, Hermiston, OR Nelson Y. Howard, DDS, AAACD, San Marcos, CA Ronald D. Jackson, DDS, FAACD, Middleburg, VA Michael J. Koczarski, DDS, AAACD, Woodinville, WA John C. Kois, DMD, MSD, Seattle, WA Gerard Kugel, DMD, MS, PhD, Boston, MA Trevor R. Laingchild, RDT, AAACD, Burlington, ON, Canada Ernesto Lee, DMD, Bryn Mawr, PA David A. Little, DDS, San Antonio, TX Robert A. Lowe, DDS, Charlotte, NC Frank J. Milnar, DDS, AAACD, St. Paul, MN Ricardo Mitrani, DDS, MSD, Mexico D.F., Mexico Michael T. Morris, CDT, FAACD, Lexington, KY Carlos A. Munoz, DDS, MSD, Buffalo, NY Thomas W. Nabors Ill, DDS, AAACD, Nashville, TN W. Peter Nordland, DMD, MS, La Jolla, CA Paul S. Petrungaro, DDS, North Oaks, MN Gary M. Radz, DDS, Denver, CO Christopher D. Ramsey, DMD, AAACD, Jupiter, FL Nelson A. Rego, CDT, AAACD, Santa Fe Springs, CA Dwight G. Rickert, CDT, AAACD, Indianapolis, IN Robert G. Ritter, DMD, Jupiter, FL Matthew R. Roberts, CDT, AAACD, Idaho Falls, ID Jean-François Roulet, DDS, PhD, Schann, Liechtenstein Henry Salama, DMD, Atlanta, GA Maurice A. Salama, DMD, Atlanta, GA Michael R. Sesemann, DDS, FAACD, Omaha, NE Michael Sonick, DMD, Fairfield, CT Rhys D. Spoor, DDS, AAACD, Seattle, WA Thomas T. Teel, DDS, Fort Wayne, IN Thomas F. Trinkner, DDS, AAACD, Columbia, SC Eric Van Dooren, DDS, Antwerp, Belgium Marcos A. Vargas, DDS, Iowa City, IA Dennis J. Wells, DDS, AAACD, Brentwood, TN

Journal of Cosmetic Dentistry • Winter 2012 • Volume 27 • Number 4

A peer-reviewed publication and member benefit of the AACD

Features

- 42 Visually Speaking The Harmony of Pink & White & You Nino, DDS
- 52 Clinical Cover Story The Laboratory Ceramist: An Integral Team Member ↔ Hamada Makarita, DDS, MAGD, FAACD
- 64 Myths vs. Realities Root Coverage Grafting & Edward P. Allen, DDS, PhD W. Peter Nordland, DMD, MS
- 80 20 Tips: When You Refer, What Does Your Specialist Need from You? ↔ Dan Holtzclaw, DDS, MS Ernesto A. Lee, DMD, DCD Joel L. Rosenlicht, DMD David M. Sarver, DMD, MS John West, DDS, MSD
- 90 Periodontal Referral Tips for Cosmetic Dentists ↔ Dan Holtzclaw, DDS, MS
- 92 Creating Natural Beauty with Zirconia Restorations & Sang K. Jun, CDT Norm Rosene, DDS
- 102 Anterior Extraction & Implant Placement in a Severely Deficient Site (CE article) ♦ Sergio Rubinstein, DDS Maurice A. Salama, DMD Henry Salama, DMD David A. Garber, DMD Mark B. Jacob, DDS
- 112 AACD Self-Instruction Continuing Education *

114 Advertising Index

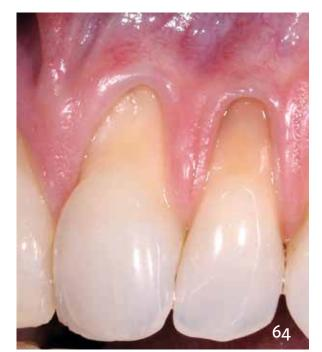

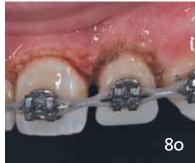

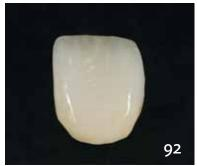

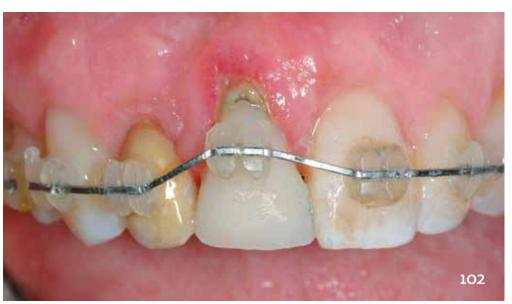

Columns

- 8 Guest Editorial 10 The Principles of Study Clubs Michael Cohen, DDS, MSD
- Up Front To Refer or Not to Refer, That is the Question Bernard Touati, DDS





the raft

Take Charge of your Marketing with Patient News

To grow your practice, you need a simple proven way to target your message and bring in patients, consistently and cost-effectively.

Our unique acquisition and retention programs are based on two decades of dental marketing experience with over 6,400 dental professionals in North America.

Call **877-779-2767** for a free 20-minute business assessment and marketing consultation.

Actual Independent Client Results:

- \$223,284 increase in annual revenue
- 10:1 return on investment
- \$10,000 increase in monthly revenue
- \$140,000 increase in annual revenue

Call for a quick 20-minute consultation today! 877.779.2767

> Print & Digital Solutions Acquire. Retain. Grow.



Journal of Cosmetic Dentistry • Winter 2012 • Volume 27 • Number 4

A peer-reviewed publication and member benefit of the AACD

Departments

- 12 Behind the Smile Net-"Working" ↔ Hamada Makarita, DDS, MAGD, FAACD
- 14 Scientific Session-DC 2O12 Insights from an Educator Who is Both Dentist and Ceramist ↔ An Interview with Christian Coachman, DDS, CDT
- 20 Give Back a Smile[™] A Bridge to a New Life ∻ Kevin P. Tolliver, DDS

- 24 Accreditation Essentials -Clinical Case Type III Emulating Nature with Dental Implants ∻ David K. Chan, DMD
- 34 Examiners' Observations Key Insights for Accreditation Case Type III ↔ Scott W. Finlay, DDS, FAGD, FAACD
- 38 Accreditation Tips Evaluate, Study, and Select & James H. Peyton, DDS, FAACD



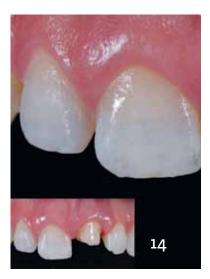



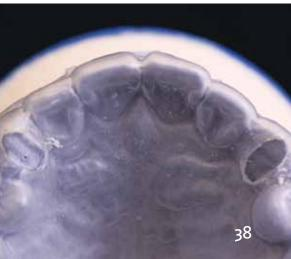



AACD MISSION STATEMENT

The American Academy of Cosmetic Dentistry is dedicated to advancing excellence in the art and science of cosmetic dentistry and encouraging the highest standards of ethical conduct and responsible patient care.





The *Journal of Cosmetic Dentistry*, ISSN # 1532-8910, USPS# 10452, published four times a year, January, April, July, and October. \$200 per year (U.S. & Canada) or \$240 per year (All other countries), single issues available upon request, by the American Academy of Cosmetic Dentistry®, 402 West Wilson Street, Madison, WI 53703. 800.543.9220 OR 608.222.8583. Periodicals postage paid in Madison, WI, and additional offices.

- POSTMASTER: send address changes to: Iournal of Cosmetic Dentistry
- American Academy of Cosmetic Dentistry
- 402 West Wilson Street
- Madison, WI 53703

Peer-reviewed articles are denoted with the following symbol 🗇

Statements of fact and opinion are the responsibility of the authors alone and do not imply an opinion on the part of the officers of the AACD. Materials may not be reproduced without written permission. Contents® 2012 American Academy of Cosmetic Dentistry®

The Journal of Cosmetic Dentistry maintains signed patient release forms for all articles featuring clinical or other patient photography.

Peace-of-Mind Guarantee^{*} For your Lava[™] Restorations.

Here's another reason to check out Lava restorations our Peace-of-Mind Guarantee.*

More than 10 years of clinical success and millions of cases¹ prove that the world loves authentic Lava[™] Zirconia. Here's another reason for YOU to love it, too! With our new "Peace-of-Mind Guarantee," your entire Lava restoration is warrantied.* That's what we call real peace of mind.

Lava Zirconia ... proven millions of times over.

For details on the Peace-of-Mind Guarantee visit www.3MESPE.com/LavaPeaceofMind

*Warrantied by 3M ESPE and participating Authorized Lava[™] Milling Centers and/or Authorized Lava[™] Design Centers. For details, call 3M ESPE Customer Care at 800-634-2249 or visit www.3MESPE.com/LavaPeaceofMind.



Lava[™] Zirconia



GUEST EDITORIAL

The Principles of Study Clubs



Michael Cohen, DDS, MSD Dr. Cohen is a visiting assistant clinical professor in the Department of Periodontics at the University of Washington. The founder of Seattle Study Club, he maintains a private practice limited to periodontics and implants in the Seattle, Washington, area.

Disclosure: The author did not report any financial compensation for this editorial. Study clubs are traditionally thought of as a group of individuals who meet on a regular basis to better their understanding of the art and science of dentistry. This certainly describes a very basic level of what study clubs do, but

they can be and in many cases are, much more than this. In my view, effective study clubs have three major principles. The first is the philosophy that neither ideal learning nor ideal dentistry can be attained by a random exposure to various techniques and treatment modalities, even if those techniques, taken individually, represent "state-of-the-art" treatment. Rather, the highest and most beneficial knowledge and treatment results from total case management—an appreciation of the "big picture" and a true understanding of the role any given technique or treatment plays in that picture.

The second principle is that we learn more by participation and clinical interaction than by observation. Through "hands-on" experience in clinical sessions, club members can enhance their treatment-planning skills and learn how to bring an "expert's" touch to the type of cases they treat every day.

In short, successful study clubs help members develop to their maximum potential. The third principle is the idea that learning with and from one's peers in a structured and supportive environment is the most effective way to master the challenges posed by the dental profession. The study club provides a forum for the delivery of a comprehensive curriculum incorporating all pertinent aspects of clinical dentistry, biology, medicine, the behavioral sciences, and practice and financial management.

When the core and essence of study club programming is interdisciplinary comprehensive treatment planning, the specialists and general practitioners in each club pool their vast knowledge and

experience in a collaborative setting to design multiple treatment options, ultimately, for the benefit of patients. Although lectures are an important part of any program, the power of the study club comes in the ability to draw on the greatest resource available—each other. Study clubs are most successful when members learn from members.

In short, successful study clubs help members develop to their maximum potential. It is not just about dentistry. It is about balance struck between professional and personal life experience. The two are intertwined and really cannot be separated.

Today, more than ever, we understand that running a successful dental practice is more than displaying technical expertise. In most cases, success is resultant from mastery in practice leadership, management, and making a real connection with people. The right study club experience will influence and foster personal as well as practice growth and success. Clinicians and staff find more enjoyment in practicing dentistry and patients benefit from the best possible treatment from a team of professionals who are empowered to deliver the most complete care. When study clubs are developed to their potential all of this comes together, benefiting everyone involved.

Editor's note: Although the AACD does not sponsor official study clubs, it provides ample opportunities for members to network, take classes, and virtually connect through various forums and interests, including Accreditation and the jCD.

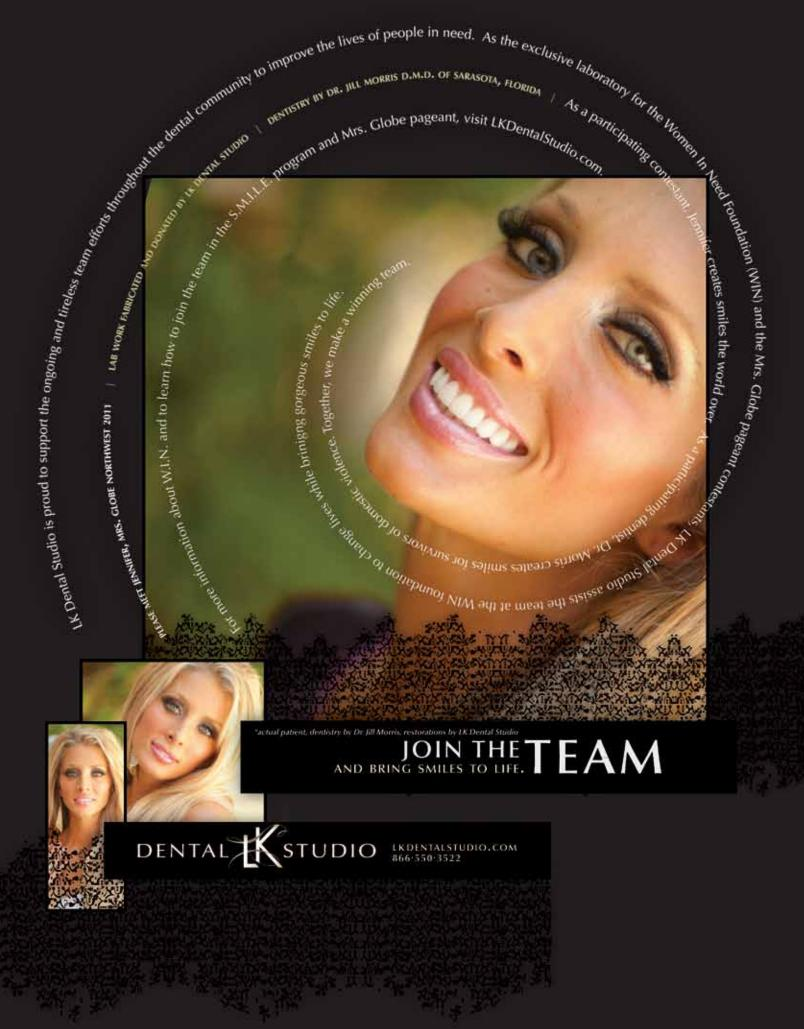

UP FRONT

...patients often feel safer when referred to a specialist-particularly in

complex situations.



To Refer or Not to Refer, That is the Question

Up Front provides a forum for influential leaders to share their opinions. In this issue, we welcome Dr. Bernard Touati. Dr. Touati is a visiting professor at the Hadassah Faculty of Dental Medicine, Jerusalem, and owns a private practice in Paris, France.

Bernard Touati, DDS

Disclosure: The author did not report any disclosures concerning this article.

Dentistry is a complex medical specialty, with multiple disciplines that have undergone significant developments in recent years. As a result, the body of knowledge and the experience required for one to practice "comprehensive" dentistry is so vast that no professional can truly be competent and up-to-date in every discipline. In fact, some disciplines have become "reserved" for dentists who pursue additional specialization, such as orthodontics, endodontics, oral surgery, and periodontics, to name but a few.

Given today's patients' ever-increasing demands for perfection, and the tendency of most dentists to err on the side of caution, it is now common for general practitioners to refer patients to a specialist during treatment. Furthermore, patients often feel safer when referred to a specialist—particularly in complex situations.

The general practitioner, however, plays a critical role even in the referral process. He or she is still responsible for making the proper diagnosis and coordinating communication among the specialists. The general practitioner also has to understand—whether or not he or she can actually perform the required procedure—the capabilities and role of the specialist(s) and must serve as a vital, involved member of the treatment team.

This is particularly true in implant dentistry and esthetic dentistry where, over the past three decades, considerable procedural and technological advances have occurred. In implant dentistry, although the overarching objective is to be minimally invasive, the perfect and natural integration of a prosthetic restoration to its surrounding tissues frequently requires grafting procedures and advanced prosthetic options. In cases involving tooth extraction and immediate implantation and/or temporization, the treatment must combine different surgical and prosthetic skills in order to be esthetic and absolutely inconspicuous.

Thus, implant dentistry can be the very embodiment of this challenge, as proper care often requires surgical and prosthetic procedures to be conducted simultaneously during one session.

Whenever implant stability is achieved, not only should the attending clinician understand the impact of the involved biological factors; but also, in the anterior zone, for example, their impact on staging of the procedure and the ability to provide immediate esthetics and prosthetic tissue support. Thus, the practitioner who masters multiple disciplines can achieve many goals, such as patient comfort, function, proper phonetics, and natural tissue integration in a single appointment. Implicit in the aforementioned is the experience of the operator in implantology, prosthodontics, and even periodontics since it is often mandatory in the esthetic zone to perform connective tissue grafting in conjunction with implant placement.

In managing edentulous patients, the experienced and well-read general practitioner should anticipate in each instance the ability to provide immediate function (i.e., an immediate temporary bridge) that respects occlusion, esthetics, phonetics, lip and cheek support, and last, but not least, soft tissue conditioning. Accordingly, while we do understand the need for a multidisciplinary approach involving different specialists, there are situations in implant dentistry when, in the best interests of the patient and of tissue integration, the general practitioner must have the commensurate skills and knowledge to blend together implant surgery, periodontics, and prosthodontics into a single, effective solution.

Esthetic implant dentistry is an ever-changing facet of our profession. The increasing predictability of immediate temporization following the connection of custom and definitive abutments has paved the way for "super" general practitioners, those with a steadily increasing grasp of the involved intangibles—able to achieve what writer Antoine de Saint-Exupéry described as, "What is essential is not visible to the eyes."



Straight Teeth. Less Time. Clear Braces

COSMETIC DENTISTS ARE LOVING SIX MONTH SMILES

"Six Month Smiles allows all of us to provide more ideal and more conservative results."

- Dr. Hugh Flax, AACD President 2010-2011

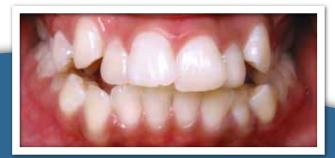

Before

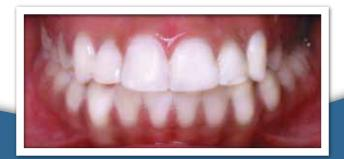

After Six Month Smiles

BECAUSE IT'S EASY...

Expertly positioned clear brackets come set in custom bonding trays ready for 1-step seating

→ ...DELIVERS QUICK RESULTS... → ...AND PATIENTS LOVE IT

More predictable tooth movements and shorter **treatment times** than aligners (average of just 6 months)

Unique, clear braces and tooth-colored wires gives patients the smiles they want quickly

Miami | Phoenix | San Francisco | Dallas | Washington, DC | San Diego | Orlando

Register at <u>SixMonthSmilesJCD.com</u> or Call 866-957-7645

BEHIND THE SMILE

NET-"WORKING"

It is incredible that a happy patient moved to another state and was able to continue to refer patients; this emphasizes the importance of treating all of our patients the best we possibly can.



It is fascinating to discover how patients learn about our practice for the first time. While my marketing budget serves a purpose, it is no surprise that a majority of patients are referred by an existing—and incredibly loyal—patient base. Dani was no exception. A former patient had had porcelain veneers placed in our office months earlier and, shortly thereafter, relocated to Miami, Florida, where she met Dani (this issue's cover patient). Dani admired her smile and was told that the work was done by our office, in Northern Virginia. I received an e-mail from Dani expressing interest in a smile consultation. After reviewing Dani's case (her e-mail had provided excellent photographs of her smile from different angles and she described her current smile and her desired changes), I wanted to steer her in the right direction with respect to appropriate treatment options and where she might seek similar treatment closer to her home in Miami.

After a lengthy discussion and reviewing cases on our Web site together, she decided to make the trip from Miami to my office.

On the day of her appointment, I reserved a significant amount of time to ensure that we would be able to deal with any unforeseen issues and to take the preoperative photographs and radiographs. Dani was the perfect patient—she came prepared to discuss her smile design both with images of smiles she loved, as well as smiles she disliked. She knew exactly what she wanted and how to convey that information, and she was happy to include my team in shade and shape selection. In short, everything worked out just as it should!

We were both more than pleased with the result. She said, "I appreciated that everyone involved listened to exactly what I wanted to accomplish, and this was communicated very effectively to the dental laboratory, which created the smile I had always dreamed of. I couldn't be happier with my smile makeover and the confidence it has given me!" Cases such as these can truly help to grow our practices. As a result of one happy patient moving to Miami, I was rewarded with the opportunity to meet and treat Dani—an ideal patient with an ideal outcome. It is marvelous that a happy patient moved to another state and was able to continue to refer to our practice; this emphasizes the importance of treating all of our patients the best we possibly can.

For information on the clinical aspects of this case, please turn to page 52.

Restorative dentistry and clinical images: Hamada Makarita, DDS, MAGD, FAACD (Oakton, VA). Laboratory technician: Ryan Chung (Golden Vertical Ceramics; Oakton, VA). Cover photography: Gary D. James (Miami, FL). Cover photos shot with a Canon (Lake Success, NY) EOS-5D Mark II camera.

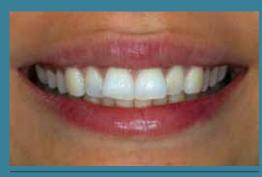

Preoperative

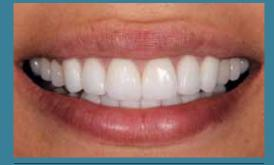

Postoperative



Social media sites make it easy to share experiences and opinions with people across the globe. Thanks to social media, Dr. Makarita's successful restoration for one loyal patient led to an unexpected and exciting chain of events.

A loyal patient moved to Miami, where she works with Dani. Dani admired her new co-worker's smile, which led to a referral to Dr. Makarita. Dani decided to travel from Florida to Virginia to have her smile restored by Dr. Makarita. Immensely pleased with the results, Dani posted pictures of her smile makeover on Facebook. Repeating the cycle, a complete stranger, Veronica (pictured below with Dani and Dr. Makarita), noticed her smile and asked where she had it done. Via e-mails and photographs, Dr. Makarita collaborated with Veronica, who also traveled to Virginia for a smile makeover.

As a result of one happy and loyal patient, Dr. Makarita acquired two more. Goodwill multiplies, and with the help of the Internet and social media sites, it multiplies even faster.

Acknowledgment: The author thanks Karsten Klimmek (MACSTUDIO by Microdental Laboratories; Dublin, CA) for fabricating the restorations for Veronica's smile.



13

DC 2012

Insights From an Educator Who is Both Dentist and Ceramist

An Interview with Dr. Christian Coachman

Christian Coachman, DDS, CDT

Christian Coachman, DDS, CDT, will be presenting at the 28th Annual AACD Scientific Session in Washington, DC. On May 2, 2012, his topic will be "Contemporary Approach to Smile Design—Conservative to Comprehensive." On May 3, he will discuss "Esthetics with Implants, Periodontal Plastic Surgery, and Ceramics." In this interview, Dr. Coachman answers thought-provoking questions from the *jCD* Editorial Review Board. Dr. Coachman will also be giving an AACD webinar in February, presented by the *jCD*, about his Digital Smile Design concept.



Christian Coachman: Dentist, technician, and educator.

- Q: It is obvious from your work that you know what "natural esthetics" is and your knowledge of its essential components lets you create it. Who and what inspire your work and daily life to get to this level?
- A: I think it is most important to have good mentors, teachers, and models to follow (Fig 1). At the beginning of our career we need to identify and try to create a good relationship with them, showing motivation, respect, and humility; and make them feel we are worth the time they are investing in us, and to share their knowledge. The other important inspiration comes from the patient, knowing that we are treating a human being and that we are enabling them to have a better smile.
- Q: How do you see the role of metal-ceramic restorations in the future, in light of the ever-growing metal-free technology that is currently embraced so widely by dentists worldwide? In your opinion, what are the major drawbacks of both the metal-based and the metal-free approaches and how do you work around them in the cases that you do?
- A: I think that metal-free restorations are the future (Fig 2), but there are still some issues to be resolved. I still do some metal-ceramic restorations, mainly on implant screw-retained restorations. When doing single units and small anterior bridges, my choice is always metal-free restorations. One of the gaps in restorative dentistry today is how to achieve resistance and long-term stability in large bridges with zirconia. The day that we achieve this we will probably eliminate the need for metal. The other factor is the cost. In many countries, it is still much cheaper to do nonprecious restorations than to do zirconia. So it is likely that when this technology becomes less expensive the metal will be eliminated from dentistry. I believe this will still take a couple of years or maybe a decade.
- Q: Most of us would agree that fabricating multiple ceramic units for the anterior segment (crowns or veneers) does not pose a major challenge with regard to form and color, as the ceramist has the ability to be creative and generate results that are very pleasing. The single unit is the "Achilles heel" for clinicians and ceramists alike. Being one who combines both areas of expertise, what recommendations do you have for our readers to help them minimize errors and achieve the highest percentage of success in both areas?
- A: I really don't agree with this statement. I believe that the most difficult thing in restorative dentistry is to make multiple anterior restorations look completely natural.



Figure 1: Dr. Coachman with Mr. Willi Geller, one of his mentors and sources of inspiration.

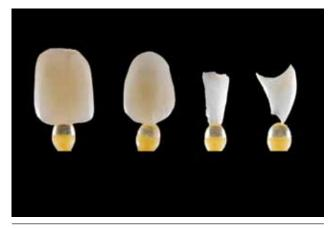

Figure 2: Metal-free restorations showing ideal light transmission.

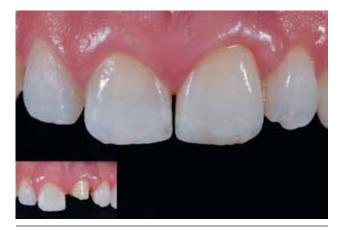

Figure 3: Single-unit ceramic restoration with its specific challenges of matching color and texture.

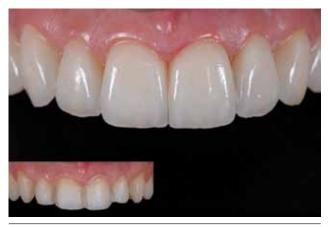

Figure 4: Full upper restored with ceramic veneers. On these cases, the main challenge is to create ideal tooth shape and smile design.

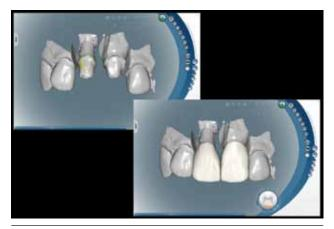

Figure 5: CAD/CAM technology. The computer will take over many steps in the lab, but the need for a designer will always exist.

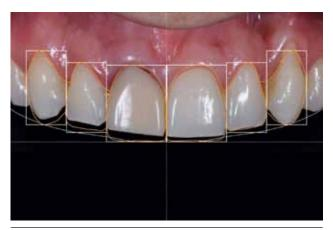

Figure 6: The Digital Smile Design protocol helps us with the esthetic planning process and with long-distance team communication.

On a single unit the challenge is the color (Fig 3); on a full upper case the challenges are shape and design (Fig 4). It is much more difficult to teach someone to see and achieve nice shapes than to work with color. The great ceramists are those that have a tri-dimensional vision of the smile; and the creativity, intuition, and hands-on skills to work with shapes and arrangements to become a "smile designer." People should think about that and change their focus. As a ceramist, I invest much more time in designing a smile that fits the patient's facial features and emotions.

- Q: Due to your international cooperation, did you find different philosophies or techniques in terms of cosmetic dentistry in the various countries, or is there a general consideration?
- A: I see both things happening. Most of the top dentists around the world have similar ways of working. The world is becoming smaller and smaller and information is very accessible. Therefore, the main techniques are similar everywhere among good dentists.

What I noticed are the different approaches to patients, and how esthetically driven these patients are. These factors depend more on the culture of each place. For example, in the United States and in Turkey, we usually see more patients asking for treatments purely because of esthetic reasons. In Europe, people are more conservative and it is harder to convince patients to have some procedures just because it will make them look better. I would say that in northern Europe people are more conservative and in southern Europe, for example, Italy, there is a slow move toward more esthetic treatments. Brazil is somewhere in between and I see a nice balance between functionally, biologically, and esthetically driven treatments.

- Q: Being a well-known ceramist and a dentist, what is the composition in your daily work? Does sharing the two worlds sometimes create conflicts?
- A: No conflicts... I consider myself more a ceramist than a dentist. This will probably change now as I've been doing less ceramics and moving toward more clinical work. I would say that today the composition in my daily work is onethird dentist, one-third ceramist, and one-third lecturer.
- Q: Dental manufacturers and many clinicians believe that the future is computer-assisted design/computer-aided manufacturing (CAD/CAM) and the digital ability to create lifelike ceramic restorations without using a master dental technician. What are your feelings on the future role of the dental technician, and will this job become obsolete in the future?

A: Great question. The future is definitely about the "digital world": CAD/CAM, digital impressions, digital design, guided surgery, planning software, etc. (Fig 5). The goal should be to use technology to make the whole process easier and allow more people to perform high-quality work, and I think that this is happening. But, technology will never substitute for an artist. Someone will always have to be behind the machine, interact with the patient, have the feeling for beauty, the eye for esthetics, imagine and envision the ideal design, and do final adjustments when it comes to forms and colors. The point is that the technician of the future will be different... maybe more a "digital designer" than a waxer or ceramist. Technicians shouldn't be scared, we just need to be ready to adapt and enjoy these changes. Good professionals will always have work and, when it comes to dental restorations, there will always be a huge need for people with artistic talent!

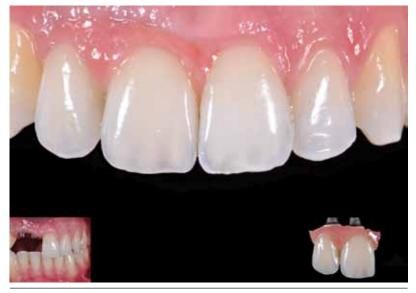

Figure 7: The pink hybrid restoration is a good alternative for very challenging ridge defect cases inside the esthetic zone.

- Q: The U.S. is increasingly outsourcing dental laboratory work to offshore operations. Educational facilities, which formerly trained U.S. dental ceramists, have closed in massive numbers. How do you think this will affect the future of dental care in the U.S.?
- Tough question. There are some things/processes that A: we just can't stop. The market will always demand better and cheaper products. When the issue of outsourcing started a number of years ago, the work coming from these places was very bad, but I have to admit that lately I've been seeing some very decent work with amazingly cheap prices. Some of these laboratories are very well equipped and have the quality control and the supervision of good and experienced European/Asian technicians. Again, as a ceramist, I'm absolutely not afraid of this. I think there is space for everybody and all levels of work. If a lab in China is doing less expensive work than I do with similar quality, congratulations to them! This should push people to do things differently. I do think there will be no room for average technicians working in average-size labs. Either you will have highly skilled technicians working in nice studios, or huge labs producing decent and less expensive work. So there are only two choices in my opinion: either you prepare yourself to be very good or you can work as an employee in one of these big labs.
- Q: You are able to achieve amazing esthetic results even when working with counterparts in locations around the world. Can you share with us the communication protocols and tools you utilize to get these results predictably?
- A: Yes, that's true. I've worked in different places around the world and the main issue was always how to manage the distance and communicate precisely, effectively, and quickly. This is so important that it became one of the main topics of my lectures. You have to develop protocols. In my case, digital communication became the answer. We developed the Digital Smile Design protocol to help us with that and it has been amazingly effective (Fig 6). The protocol consists of utilizing a simple slide presentation software in which to place patients' images, videos, notes, x-rays, etc. On top of these slides we develop some drawings and lines to better understand the esthetic issues and visualize the treatment options. These slide presentations are easily shared with the whole team through the Internet; it doesn't matter where the team members are. The key is to communicate visually instead of by writing or talking. In some situations we were able to do a case from A to Z in a very nice and smooth way without even talking among the team members because we had this online visual, digital communication.
- Q: What do you feel are some of the most innovative and new options for dealing with ridge deformities and lost dimensions?

DC 2012

- A: That's a delicate subject...The biggest challenge in esthetic dentistry is how to manage soft tissue defects inside the esthetic zone. As I learned working with some of the best surgeons in the world, there are huge surgical limitations when trying to vertically restore the ridge. Redeveloping papillae between two missing teeth is very difficult and sometimes impossible depending on the size of the defect. I hope that researchers and scientists will come up with a solution, but I don't see one in the near future. The problem is that the patients with these mutilations don't want to wait too long to be able to smile again and have a normal social life with confidence. For patients that are really looking for an esthetic solution and for whom more surgery is no longer the best option, we have been utilizing artificial pink materials to replace the missing soft tissue. We developed a technique that combines pink ceramics with direct pink composite to help us blend in these types of restorations (Fig 7).
- Q: What do you feel are some of the most exciting and new technologies present or emerging in the near future? What new materials show the most promise?
- A: I think that esthetic dentistry is very exhilarating. It is a stressful but captivating profession. Many exciting things are happening lately. I think one of the things that changed my professional life recently was the emergence of lithium disilicate (Fig 8). It really simplified my job in many different aspects. The improvement of zirconia is also very nice to see. Of course the CAD/CAM technology is amazing and it is now possible to do chairside CAD/CAM restorations in a couple of hours. Digital impressions and milled models also will completely change our restorative "life." jCD

Good professionals will always have work and, when it comes to dental restorations, there will always be a huge need for people with artistic talent!



Figure 8: Materials such as lithium disilicate and zirconia have changed the way we work, increasing treatment options and the esthetic quality of the restorations.



Dr. Coachman earned his DDS at the University of São Paulo, Brazil, in 2002, and his CDT in 1995. Dr. Coachman, who lectures and has been published internationally, is part of a family practice in São Paulo.

Disclosure: Dr. Coachman developed the Digital Smile Design protocol with the help of Dr. Marcelo Calamita and Mr. Livio Yoshinaga, both from São Paulo, Brazil.

2012 CENTER FOR ESTHETIC EXCELLENCE Composite Hands-On Courses



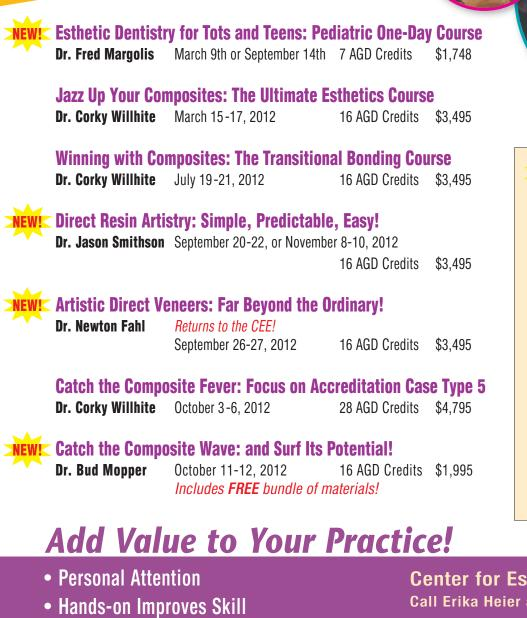

- Experienced Teachers
- Help with Individual Problems
- Network with Other Clinicians

Center for Esthetic Excellence Call Erika Heier and REGISTER TODAY! 800-837-2321

For additional program information, see our website: **WWW.COSMEDENT.COM**

Follow Us On FaceBook 🏼

"I really recommend the CEE for anyone who wants to do really awesome composites." — Dr. Mark Johnson

NEW 2 New Mini Courses: Maximum Learning in Minimum Time

2 Different Courses Offered on 2 Different Dates

3 ½ hours morning and afternoon: August 3rd or December 7th, 2012 4 CE Credits \$395 per course \$50.00 discount when you register for both!

Dr. Corky Willhite

Come and try these highly interactive lecture and hands-on modular ½ day courses featuring deeper learning on focused topics.

For 2012, these topics will be: Central Incisors — The Celebrities of the Smile (3 ½ hours morning) and Open Wide! Increasing Vertical Dimension (3 ½ hours afternoon).

A Bridge to a New Life

The Person Behind the Story

Kevin P. Tolliver, DDS

We all have a "story," and we should not presume things about others until we know the person behind the story.

Introduction

Scott was referred to the AACD's Give Back a Smile (GBAS) program by a social worker at the university where he was enrolled. I have been a GBAS volunteer for several years, and readily agreed to see Scott for an evaluation.



Figure 1: Preoperative, full-face view.

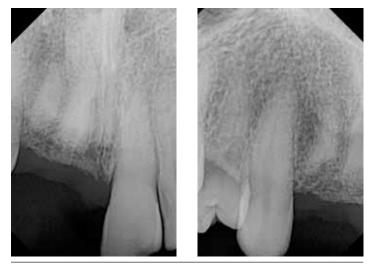

Figures 2a & 2b: Upper anterior, retained fractured roots, #7 and #8.

Background

Scott's GBAS application described a rather tumultuous background. He had recently been released from prison. Unlike most domestic violence issues, where the male is the abuser, Scott had been abused by his ex-wife. He reported she had bit him, cut him, burned him with cigarettes, and thrown things at him. However, what eventually brought him to my office was that she hit him in the mouth with a baseball bat, knocking out the two upper and two lower incisors.

Although I expected a tough, hardened person, I was surprised to find Scott to be very friendly, engaging, and appreciative. Trying to put his life back together, he had enrolled in a university and was looking for a job. He was suffering from extremely low self-esteem. In addition to a rocky history of which he was embarrassed, he felt that people, particularly his new wife's family, looked down on him due to his lack of front teeth, causing him to never smile.

I was touched by his sincerity, and told him I would love to help him get his smile and self-esteem back. My initial encounter with Scott reinforced what I knew, but had obviously forgotten—we all have a "story," and we should not presume things about others until we know the person behind the story.

Findings, Diagnosis, and Treatment Plan

Scott definitely needed dental help (Fig 1). Examination and radiographs showed the retained roots of teeth #7 and #8, which Scott had reported were causing significant pain (Figs 2a & 2b). In addition, the trauma had caused a significant alveolar fracture, resulting in a large defect in his maxillary ridge (Fig 3). Fortunately, teeth #25 and #26 were totally missing, with no remaining roots and no alveolar defects.

Did You Know

- 1 out of 14 men have been physically assaulted by an intimate partner or spouse
- It is estimated that 835,000 men are physically assaulted by an intimate partner or spouse each year in the United States.
- According to the National Center for Victims of Crime, men experience many of the same psychological reactions to violence as women, including:
 - guilt, shame, and humiliation
 - anger and anxiety
 - depression
 - withdrawal from relationships.

Source: National Coalition Against Domestic Violenc http://www.ncadv.org/files/MaleVictims.pdf

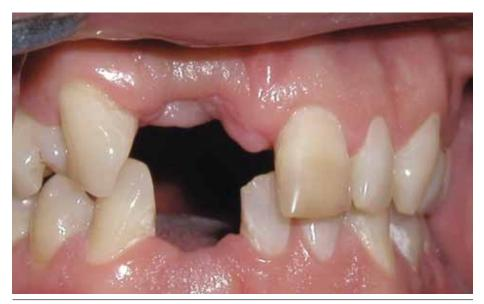

Figure 3: Preoperative, close-up of anterior teeth.

Tooth #9 was dark, and Scott reported there was pain in that tooth. Fortunately, all other teeth in the area were caries-free and periodontally sound. Due to the overall health of Scott's mouth and his good oral hygiene, I felt comfortable with the long-term success of restoring Scott's dentition. I emphasized the importance of continued meticulous hygiene for long-term prosthetic success.

Several treatment options were considered and discussed with Scott. These included implant-supported restorations, fixed bridges, and removable partial dentures. Scott preferred not to have to wear anything removable, with which I concurred. Implants, while feasible for the mandibular arch, were not a good option for his maxillary arch due to the large bony defect. Since he and I agreed that a fixed bridge seemed to be his best option in the upper arch, Scott said that he did not want to wait the required time for integration of lower implants, and would prefer a lower fixed bridge as well.

Of necessity, Scott's treatment plan was multi-phased. First, we needed an evaluation and consultation to deter-

mine whether endodontic treatment would be required on dark #9. Second, a surgical consultation was required for the removal of the residual root fragments of #7 and #8, which appeared to be the source of Scott's lingering pain. Finally, assuming no surprises from the endodontic and surgical plans, I would place a four-unit Lava bridge veneered with porcelain (3M ESPE; St. Paul, MN) bridge on the upper arch (which might have had to be expanded to five units if endodontics was required on #9), and a five-unit Lava/porcelain lower anterior bridge (Glidewell Laboratories; Newport Beach, CA). Preoperative models and records were taken for a diagnostic wax-up1 and a Sil-Tech (Ivoclar Vivadent; Amherst, NY) temporary stent to ensure "Golden Proportion,"² proper lip support, and ideal phonetics, and to maintain control of optimal esthetics throughout the case.

Limitations and Challenges

Scott had faced many challenges and was ready and motivated to make some major, positive changes in his life. He had been without his front teeth for seven years, and knew that never being able to smile would be a definite hindrance, career-wise and socially. He felt that regaining his smile was an integral part of turning his life around. I was highly motivated to partner with him in this phase of his life change.

The biggest challenge in restorative terms was the large bony defect from the trauma to his maxillary ridge. Fortunately, he had a low lip line and would rarely, if ever, show any gingivae, even in full smile. Nonetheless, I fully discussed this challenge with Scott, and went over the possible treatment options for handling the defect. I told him we would make a final determination after viewing his provisional restorations in place.

In most other respects, Scott made my job fairly easy. He was a very motivated, eager, cooperative, and grateful patient. He said he was "putting his smile in my hands," and would trust my judgment.

Treatment

The first step was obtaining an endodontic evaluation for dark tooth #9, which looked necrotic. Dr. John Slavens (Northside Endodontics; Indianapolis, IN) very graciously evaluated Scott free of charge. His determination was that #9 was, surprisingly, vital and required no treatment.

Next, we had the residual root fragments of #7 and #8 surgically removed. Dr. Denise Flanagan (Indianapolis, IN) removed both root fragments, and we let Scott heal for eight weeks to allow for stabilization of his maxillary ridge, and for esthetic pontic placement. Dr. Flanagan's fees were paid through the GBAS program.

Eight weeks after the residual root fragments were removed, I determined that Scott's maxillary ridge was stable, and we could proceed with his prosthetics. The day of his scheduled preparations, he came to the office and was extremely excited that the big day had finally arrived. I anesthetized him, and just as I was about to begin the preparation, I received an urgent call that necessitated my having to leave immediately. I dreaded telling Scott that I had to leave, forcing me to reschedule him, after he had looked forward to this day; however, he was great about it!

Two weeks later, we were finally able to begin Scott's prosthetics. Preparations for an upper Lava bridge from teeth ##6-9, and ##23-27 were done. A Sil-Tech guide was used to ensure preparations that were ideal to facilitate the end esthetic result I had envisioned. Another Sil-Tech stent was used to fabricate the provisional restorations with Luxatemp bis-acryl (DMG America; Englewood, NJ), shade A2. Some adjustments were made to allow for a proper smile line³; once that was accomplished, the provisionals looked great and blended beautifully with Scott's facial structure, lip drape, and the rest of his arch structure. We also determined that, because of Scott's low lip line, it would not be necessary to add pink porcelain to the cervicals of the two upper pontics.

Glidewell Dental Laboratories kindly donated their services and expertly and artistically crafted Scott's case. The final restorations were tried in, the fit verified, and the esthetics and phonetics were approved. Both Scott and I were very pleased with the results.

Rewards

Seeing the glow on Scott's face when he first saw his new smile was amazing (Figs 4 & 5). He told me he had believed he would *never* have a nice smile again. However, he said now he would never hesitate to smile.

It is hard to fully express how rewarding this experience was for my dedicated team and me. Scott could not have been more appreciative and was a pleasure to work with. I feel blessed to have had some part in his life transformation. Not only does GBAS give us a chance to impact the lives of those who have suffered domestic violence, but it also impacts our lives. Dentistry is a wonderful profession because it allows so much opportunity for us to give back, if we are only willing to open ourselves to the possibilities to serve.

References

- Kelly L, Olivier J. An advanced diagnostic wax-up. J Cosmetic Dent. 2010;26(2):56-9.
- Al-Johany SS, Alqahtani AS, Alqahtani FY, Alzahram AH. Evaluation of different esthetic smile criteria. Int J Prosthodont. 2011 Jan-Feb;24(1):64-70.
- Berland L. Lorin library smile style guide. Available from http:// smilepix.com/lorin_library. jCD

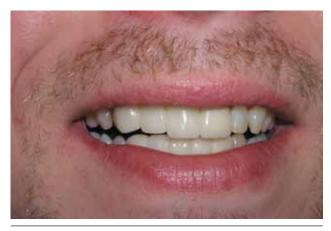

Figure 4: Postoperative, close-up of anterior teeth.



Figure 5: Postoperative, full-face view.



Dr. Tolliver is an instructor for Dental Careers Foundation in Indianapolis, Indiana, where he also maintains a practice.

Disclosure: The author did not report any disclosures.

Emulating Nature with Dental Implants

Diagnosis, Planning, and Communication for a Predictable Esthetic Outcome

David K. Chan, DMD

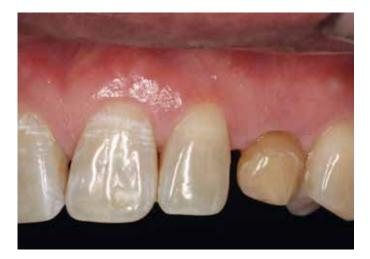

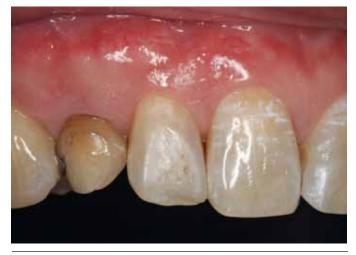

Figures 1a & 1b: Preoperative retracted 1:1 lateral views.

Introduction

The undetectable replacement of missing anterior teeth can be considered the ultimate challenge for the cosmetic dentist.

Such treatment demands that the clinician possess a thorough understanding of the biologic principles of the interaction of hard and soft tissues. The management of missing anterior teeth with endosseous dental implants is often the most conservative treatment of choice for the patient, and dental implants can provide a predictable esthetic result.

However, a successful outcome depends on scrutiny of a number of key points, such as implant position (buccal/lingual/incisal), gingival biotype, tissue contours, restoration emergence profile, and laboratory and specialist communication. Incorporation of these key points may often involve different clinical disciplines and members of the clinical team.¹

Case History

The patient was a 48-year-old, non-smoking male in excellent health, with two congenitally missing maxillary canine teeth and failing, retained maxillary deciduous canines. He had sought regular preventive dental care over the years. The patient's goal was an esthetic, conservative, and permanent solution for his congenitally missing canines (Figs 1a & 1b). His oral soft tissue health and oral hygiene were in excellent condition. Radiographic, occlusal, and temporomandibular examinations were also unremarkable.

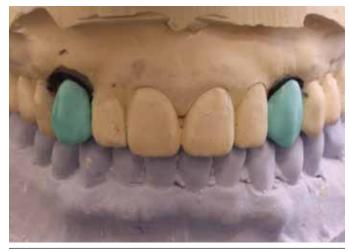

Figure 2: Diagnostic wax-up of the canines to identify the location of the free gingival margins and the buccal/lingual orientation of the restorations.

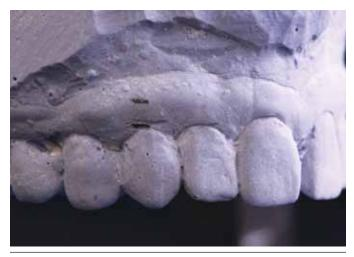

Figure 3: The top of the implant fixture was to be placed 3 mm apical to the free gingival margin.

Clinical Findings

The patient received a comprehensive clinical examination. He presented with a Class I occlusal relationship with a 25% overbite and 3-mm overjet. His permanent maxillary canines were congenitally missing and the retained deciduous canines were failing, both esthetically and functionally. A thorough radiographic examination utilized a full-mouth series and a CT scan (i-CAT Imaging Sciences International; Hatfield, PA), which revealed excellent bone morphology in the area of teeth C and H.^{2,3} During the examination it was noted that there were recurrent caries in tooth C, and both deciduous maxillary canines had Class II mobility. It was also apparent that C and H were very dark and did not blend or harmonize with the patient's smile.

The clinical examination indicated the following conditions:

- retained deciduous maxillary canines, C and H
- congenitally missing maxillary canines, #6 and #11
- thick gingival tissue biotype
- ideal bone/tissue contours in area of C and H.

Treatment Plan

From the diagnostic data, the following treatment plan was formulated:

- 1. mounted study models
- diagnostic wax-up of teeth #6 and #11 for implant-supported crowns
- 3. extraction, C and H
- 4. enamelplasty, distal #7
- 5. endosseous dental implants, #6 and #11 (immediate placement)
- 6. bone graft, #6 and #11
- 7. Essix retainer (Dentsply Raintree Essix Glenroe; Sarasota, FL)
- 8. custom provisional crowns, #6 and #11
- 9. custom UCLA abutments, #6 and #11
- 10. porcelain-fused-to-metal (PFM) crowns, #6 and #11.

Treatment

The primary goal of the treatment was based on the least invasive option for replacement of the missing canines #6 and #11. One of the key factors in choosing an implant-based solution for this care is the ability to obtain an esthetic result without involvement of the adjacent teeth. Digital photographs and radiologic imaging were used to evaluate the tissue contours, papillae height, bone morphology, and free gingival margin location of the final restorations before commencing any treatment. In the planning phase, clear communication with any specialists should take place with these key points in mind:

- 1. The location of the teeth that are to be replaced. This criterion can easily be met using diagnostic wax-ups that allow previewing the esthetics and location of the teeth. A few things to consider are the location of free gingival margins and buccal/lingual orientation of the restorations (Fig 2).
- 2. The required depth of placement of the implant. This criterion can be met by using a surgical guide fabricated from a duplicate stone model of the diagnostic wax-up. A very simple method to fabricate a surgical guide is to make a vacuum-formed stent over the duplicate stone model. The information provided by the stent will give the surgeon the depth required at the gingival level for implant placement as well as its

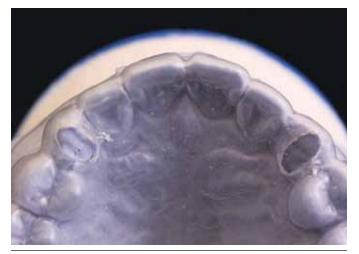

Figure 4: A clear surgical guide to aid the surgeon in orienting the trajectory of the implant osteotomy.

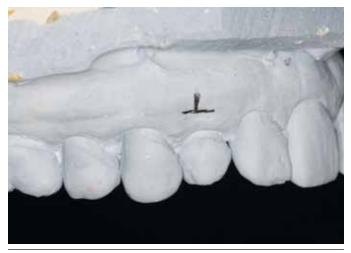

Figure 5: The implant is to be placed apical to the height of the native osseous crest.

buccal/lingual orientation. In this particular case, the top of the implants were placed 3 mm apical to the free gingival margin (Fig 3). The buccal/lingual trajectory of the implants was determined by drilling holes through the surgical guide to allow the surgeon to visualize the orientation of the drill in relation to the final restoration (Fig 4).

- Photographs to evaluate the threedimensional contours of the hard and soft tissues. This will aid the surgeon in determining whether any hard or soft tissue augmentation will be required for successful implant placement and esthetic outcome.
- 4. The entire clinical team must understand the periodontal interactions between implants, natural teeth, soft, and hard tissues.

Study Models and Diagnostic Wax-up

The diagnostic casts were mounted in maximum inter-cuspation position (MIP) with a Kois facebow (Panadent; Colton, CA) and evaluated to confirm there were no major occlusal factors present that might interfere with the proposed treatment. It should be noted that the restorations over the two implants were restored to include some canine guidance versus a group function scenario. However, it is paramount that for a canine guidance set-up to be successful, the patient must not have any posterior occlusal dysfunction. The current thinking on this matter is that canine guidance over restored implants is acceptable as long as there is bilateral equal/and simultaneous posterior contacts.^{4,5}

A full-contour diagnostic wax-up of #6 and #11 was performed on the maxillary mounted cast. The purpose was two-fold: to identify the free gingival margins of the permanent crowns and to serve as a template for fabrication of the provisional crowns. It should be emphasized that the free gingival margin location in the wax-up is of paramount importance since it determines the optimal depth of the implant placement. This step will ensure the distance needed to develop ideal emergence profiles for the final restorations (to have the top of the implant fixtures positioned 3 mm apical to the proposed free gingival margin).

In this case, the ideal free gingival margin of the restoration was at or

close to the level of the osseous crest (Fig 5); therefore, the implant needed to be placed deeper to meet the 3-mm implant-gingival margin distance rule. At the same time it was critical that the abutment not place any excessive facial or apical pressure on the soft tissue as this might cause undesirable apical migration of the gingival margin. Unlike the root of a natural tooth, it is best to keep the abutment as parallel as possible to the dental implant until it is just about to emerge from the tissue. The clinician can therefore customize and develop the gingival scallop around an implant-supported crown by modifying only the gingival one-third of the provisional crown.

Implant Placement and Bone Allograft

Prior to the surgery appointment, a surgical guide was made from a duplicate stone model of the diagnostic wax-up. The surgical guide was fabricated to have the top of the implants placed 3 mm apical to the free gingival margins of #6 and #11 (Figs 6a & 6b).⁶ The surgical guide also assisted the surgeon in angulation of the long axis through the incisal edge of the final restoration (Figs 7a & 7b). The areas of #6 and

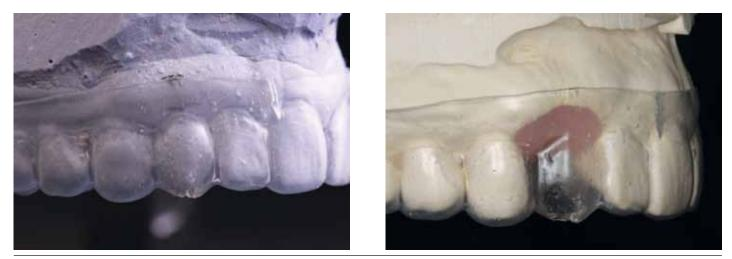

Figure 6a & 6b: A surgical guide made from a stone model of the diagnostic wax-up confirms the depth and angulation for implant placement.

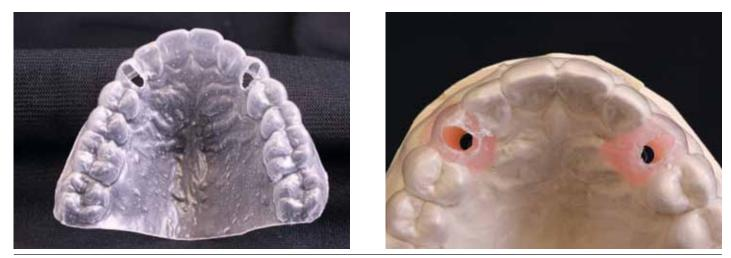

Figures 7a & 7b: Surgical guide placed over the master implant model demonstrating proper implant depth and angulation.

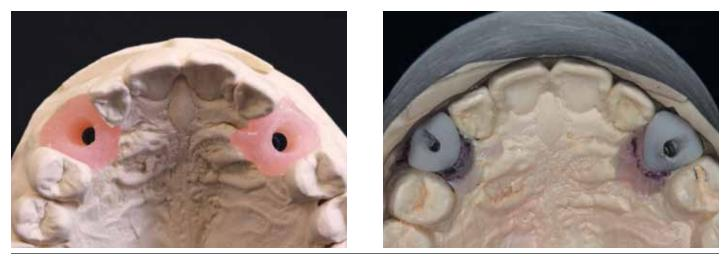

Figures 8a & 8b: Master implant model with custom screw-retained provisional crowns.

Figures 9a-9d: Emergence profile being developed by shaving the silicone away, based on the parameters established from the diagnostic wax-up.

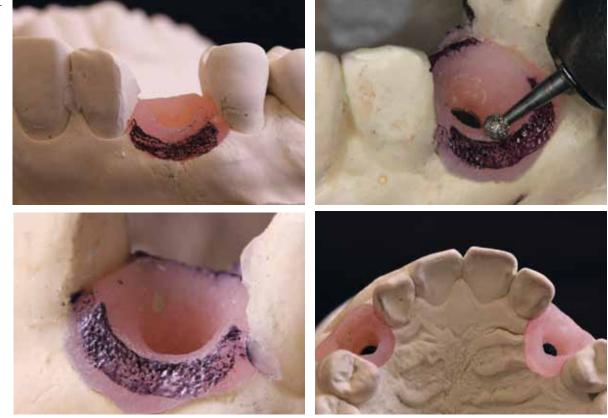

#11 were anesthetized with 2% lidocaine 1:100,000 epinephrine (Septodont; Saint-Maur-des-Fossés, France). Once the anesthesia was successful, #6 and #11 were atraumatically extracted with the use of periotomes. Approximately 0.25 mm of enamelplasty was performed on the distal of #7 with a carbide bur, in order to obtain width symmetry when compared to #10. The sockets were then thoroughly curetted and rinsed with sterile saline. The implants chosen were 3.5-mm diameter x 11-mm length two-piece implants (Astra Tech Dental; Waltham, MA). With the aid of the pre-made surgical guide, the implants were then placed into the extraction sockets to the correct depth and buccal/lingual angulations. Particulate 250-1000 micron-sized mineralized cortical-cancellous freeze-dried bone allograft (AlloOss, Ace Surgical; Brockton, MA) was then placed into

the sockets to fill in any space between the implant and the socket walls.⁷⁻¹⁰ The purpose of a particulate bone allograft is to promote host bone formation by providing a scaffold for native bone cells to migrate in for regeneration and to act as a barrier to prevent migration of granulation tissue into the healing socket.

An index of the implants was taken after their placement to facilitate the laboratory fabrication of both a working model with the implant locations and the screw-retained provisional crowns (Figs 8a & 8b). The indexing process simply involves inserting opentray impression copings into the placed implants and taking an open-tray full impression at the time of surgery. Indexing the implants at placement allows the laboratory to make an ideal wax-up on a soft tissue model, which can be used to fabricate a very accurate provisional crown. Using a marker, the soft tissue model was marked at the free gingival margin around the wax-up, then the wax-up was removed and the silicone was shaved away to the ink border with a diamond bur. This allowed for the initial stages of developing the emergence profile of the provisional crown (Figs 9a-9d).

Two healing abutments were then attached to the implants and torqued to place (Fig 10). The patient was then fitted with a previously made Essix retainer as an interim prosthesis.

Custom Provisional Crowns

Custom provisional crowns were inserted after four months of healing using local anesthesia for patient comfort. The healing abutments were removed, and then the provisional crowns fabricated from the indexed implant model were torqued to place. The tissue around the implants was then allowed to heal for two weeks. During this appointment, the bone level of the teeth proximal to the implants was evaluated. The bony crest was sounded using a periodontal probe to ensure that the proximal contacts of both provisional and final crowns were within 4.5 mm to the interdental bone of the adjacent natural tooth. This will minimize occurrence of black triangles interproximally (Fig 11).^{11,12}

Using flowable composite, the provisional crowns were removed and their shape altered multiple times in order to influence or "train" the peri-implant soft tissue for a proper emergence profile and gingival architecture according to smile design principles. The tissue training process can be repeated weekly to achieve the desired contours, but should be kept to a minimum because the sulcular epithelium is disturbed every time the custom temporary crowns are removed. By using the flowable composite technique, it is actually the scallop and papilla height of the gingival tissue that is being influenced. Examples of influencing the peri-implant tissue with a custom provisional crown include:

- location of the contact points with the adjacent teeth as it relates to the interdental bone
- shape of the gingival scallop
- location and shape of the gingival zenith.

The final tissue contours were achieved by customizing the gingival one-third of the provisional crown. The provisional crown phase to develop the tissue in this case required a total of two attempts over two weeks.¹³

Once the ideal tissue contours were developed with the provisional crowns, the tissue was allowed to mature for three weeks. Then the provisional crowns were removed and their gingival third was duplicated by taking an impression of the provisional crown's gingival third. This approach involves screwing the provisional crown onto an implant analog that has been embedded in stone and flowing impression material around it, submerging the lower third of the provisional crown (Figs 12a & 12b).

After the impression material set, the provisional crown was unscrewed; there was now a perfect impression of the peri-implant tissue contour. The laboratory technician used this impression to fabricate a custom abutment and the final crown.

Custom impression copings were made from the impression of the provisional crowns by screwing the stock implant impression copings onto the analogs described previously, and by adding flowable composite into the impression and around the stock impression copings to capture the exact tissue contour developed by the provisional crowns (Figs 13a & 13b). These custom impression

The management of missing anterior teeth with endosseous dental implants is often the most conservative treatment of choice for the patient.

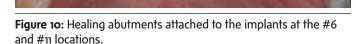

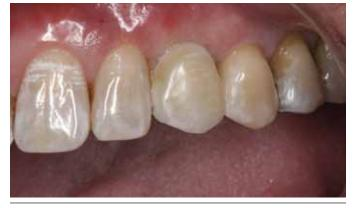

Figure 11: The proximal contacts of the custom provisional crown was placed no more than 4.5 mm from the interdental bone of the adjacent natural tooth.

Chan

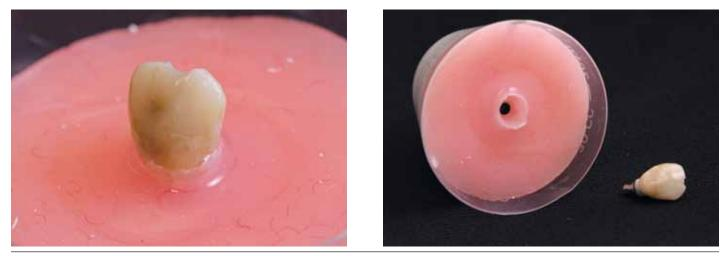

Figure 12a & 12b: The shape of the soft tissue is captured by using the apical one-third of the custom provisional crown.



Figures 13a & 13b: Custom-made implant impression copings.

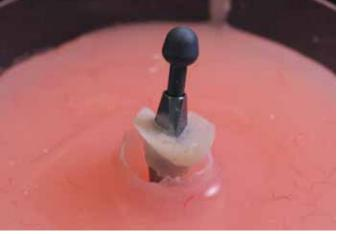

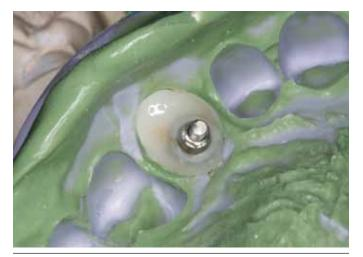

Figure 14: Custom implant impression coping used to fabricate the master implant model with the ideal tissue contours duplicated.



Figure 15: The shape of the peri-implant soft tissue is transformed to a custom UCLA abutment.

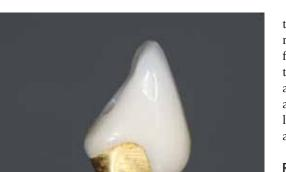

Figure 16: The final crown placed over the custom UCLA abutment.

sion copings were then removed and screwed onto the patient's implants and a full arch open-tray impression was taken using Imprint-2 PVS (3M ESPE; St. Paul, MN). The full arch impression and custom impression copings allow the laboratory to fabricate the master implant model with precise tissue emergence profiles as well as the implant location. This method provides an accurate means of laboratory communication regarding the true tissue contour. Using this method, the ceramist has all the information needed to fabricate an ideal emergence profile for the final restoration (Fig 14).

Custom UCLA Abutments

The laboratory then fabricated customshaped UCLA abutments from the master implant model (Fig 15). UCLA abutments were chosen over preparable, milled titanium or zirconium abutments for two reasons: the patient presented with a very thick gingival biotype that would mask any tissue showthrough; in addition, they would offer more precise control of margin location, abutment shape, and any abutment fine tuning.14,15 This allowed the proper angulation development and cutback of the abutment in order to create the ideal crown contours and emergence profile (Fig 16). Once the UCLA abutments were fabricated, they were tried onto

the patient's implants and radiographs taken to confirm complete seating. Photographs of the abutments along with the adjacent teeth and shade tabs were taken for laboratory communication and shade mapping.

Restoration

The restorative material of choice was PFM crowns. This particular material was chosen to allow the ceramist to efficiently take control of the abutment design described previously,

and to take advantage of the fact that canines can appear extremely natural with slightly elevated chroma and lower value.

Cementation

On the day of cementation, the patient had the provisional crowns removed and the implants rinsed with chlorhexidine gluconate .012%. The custom abutments were torqued to place (20 Ncm) and complete seating was verified with radiographs. The permanent crowns were tried onto the abutments to be evaluated for fit, shade, and shape, to be presented to the patient for final approval.

To prepare for cementation, the crowns were cleaned using a PrepStart unit (Danville; San Ramon, CA) on the internal surfaces with 27-micron aluminum oxide powder and then rinsed thoroughly with water. The abutments were cleaned with fine pumice using a prophy cup and rinsed well with water. Air was used to dry the inside of the crowns and abutments respectively. With the use of warm gutta percha from an Obtura II unit (SybronEndo; Orange, CA), the screw access holes of the abutments were sealed. A thin layer of cement (Improv, Alvelogro Inc.; Snoqualmie, WA) was applied to cover all the internal surfaces of the crowns. The crowns were seated onto the implant abutments and held in place firmly for three minutes to allow the cement to set. The excess cement around the crowns was removed and checked thoroughly for any remaining cement with dental floss and radiographs. Finally, the occlusion of the crowns was verified to be in proper alignment with the rest of the dentition.

Conclusion

The replacement of missing teeth with implant-supported restorations can provide patients with a very conservative treatment option that does not involve any adjacent teeth. The constant evolution of dental implants and soft/ hard tissue management guidelines has revolutionized their use in the esthetic zone with very predictable outcomes (Figs 17a-18b).

Acknowledgments

The author thanks his ceramist, Mr. Brady Fellman (Fellman Dental Laboratory; La Center, WA), for the skill and time he dedicated to this case; and his many mentors at the AACD for their ceaseless encouragement of his journey toward Accreditation. He also gives special thanks to his wife, Liann, and to his wonderful staff for their never-ending support.

References

- Spear FM, Mathews DP, Kokich VG. Interdisciplinary management of single-tooth implants. Semin Ortho. 1997;3(1):45-72.
- Chen ST, Darby IB, Reynolds EC, Clement JG. Immediate implant placement post extraction without flap elevation. J Periodontol. 2009;80:163-72.
- Chan HL, Misch K, Wang HL. Dental imaging in implant treatment planning. Implant Dent. 2010 Aug;19(4):288-98.

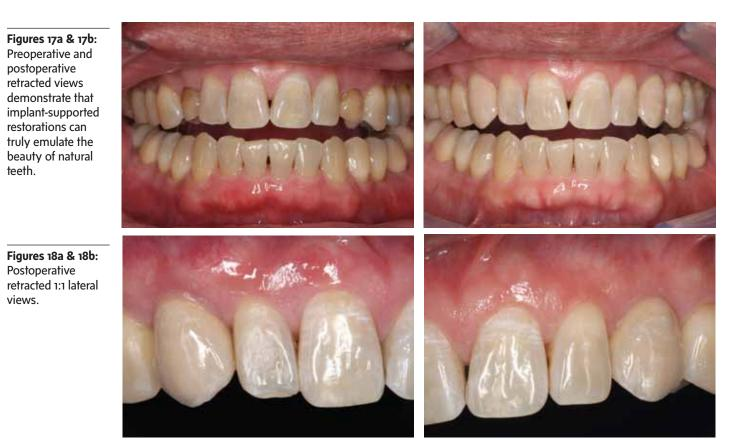

- 4. Kois J. Restorative/periodontal interface. (Lecture). Seattle (WA): Kois Center; 2010.
- Kois J. Implants: fixed retained. (Lecture). Seattle (WA): Kois Center; 2009.
- Priest G. Predictability of soft tissue form around single-tooth implant restorations. Int J Periodontics Restorative Dent. 2003;23(1):19-27.
- Abrams L. Augmentation of the deformed residual edentulous ridge for fixed prosthesis. Compend Contin Educ Gen Dent. 1980;1(3):205-13.
- 8. Chen ST, Wilson TG, Hammerle HF. Immediate or early placement of implants following tooth extraction: review of biologic basis, clini-

cal procedures, and outcomes. Int J Oral Maxillofac Implants. 2004;19 Suppl:12-25.

- Becker W, Goldstein M, Becker BE, Sennerby L. Minimally invasive flapless implant surgery: a prospective multicenter study. Clin Implant Dent Relat Res. 2005;7 Suppl 1:S21-7.
- Juodzbałys G, Wang HL. Socket morphologybased treatment for implant esthetics: a pilot study. Int J Oral Maxillofac Implants. 2010 Sep-Oct;25(5):970-8.
- Tarnow D, Elian N, Fletcher P, Froum S, Magner A, Cho SC, Salama M, Salama H, Garber DA. Vertical distance from the crest of bone to the height of the interproximal papilla between adjacent implants. J Periodontol. 2003 Dec;74(12):1785-8.
- 12. Elian N, Jalbout ZN, Cho SC, Froum S, Tarnow DP. Realities and limitations in the management of the interdental papilla between implants: three case reports. Pract Proced Aesthet Dent. 2003 Nov-Dec;15(10):737-44; quiz 746. Review.
- Bakeman E. Replacing a missing tooth in the esthetic zone—av focus on AACD Accreditation Case Type III. (Lecture). 25th AACD Annual Scientific Session, Honolulu, HI; April 2009.
- 14. Sclar A. Soft tissue and esthetics considerations in implant therapy. Hanover Park (IL): Quintessence; 2003. p. 75-8, 93-9.
- Kois JC. Predictable single tooth peri-implant esthetics: five diagnostic keys. Compend Contin Educ Gen Dent. 2001;22:199-206. jCD



Dr. Chan is an instructor at Clark College and is instructor/president of the Northwest Academy of Cosmetic Dentistry, both in Vancouver, Washington State. He owns a private practice in Washington State.

Disclosure: The author did not report any disclosures.

The PERIO TRAY®

Effective, Non-Invasive and Easy to Use

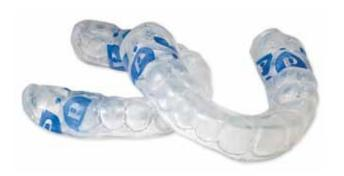

- Delivers prescribed medications directly to the periodontal pocket.
- Provides an easy-to-use option for earlier, non-invasive intervention.
- •Soft, flexible, comfortable, and custom-fitted to the individual patient.
- Patients appreciate the convenience of using the doctor prescribed trays in their own homes.

Practices prescribing the Perio Tray are reporting greater patient retention and treatment acceptance. That's good news for your practice. Clinical research demonstrates significantly improved outcomes for patients delivering medication with the Perio Tray in combination with SRP. That's good news for everyone.

Register today for a live webinar or seminar at **perioprotect.com/doctor_info.asp** and learn all the details. Enroll up to three hygiene team members and get started the next day!





periotray.com | 1-877-434-**GUMS** (4867) support@perioprotect.com

Examiners' Observations

Key Insights for Accreditation Case Type III

Scott W. Finlay, DDS, FAGD, FAACD Illustrations by Dave Mazierski

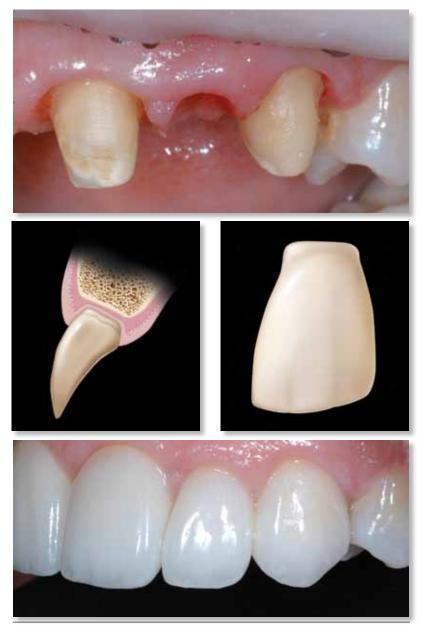

Figures 1-4: An ovate pontic design presents the illusion that the missing tooth is actually erupting from the tissue.

n Case Type III, the candidate is challenged to replace a missing maxillary incisor or cuspid to a level of Accreditation excellence. The operator is given the option of replacing the missing dental components with either a bridge or an implant. If a bridge is selected, the accepted standard of excellence is the use of an ovate pontic (Figs 1-4). Replacement of a crown on a pre-existing implant is not acceptable for Case Type III.

The edentulous space must be documented preoperatively with a radiograph (Figs 5a & 5b).¹ The examiners' focus is limited by definition to the replacement tooth and any areas that the candidate has treated. It is not necessarily a case type in which comprehensive smile design criteria are heavily weighed, unless the treatment rendered encompasses a broader field in the smile zone. The candidate must keep in mind that if a limited scope of treatment is selected, the balance of the smile zone should not be visually distracting, as it might indicate the need for additional management. A common problem in this case type is underestimating the time required to establish ideal tissue architecture.

The candidate's case selection and ability to treatment plan are particularly magnified in this case type. It is in the candidate's best interest to find a patient with reasonable periodontal architecture that presents the optimal environment to create excellence. Our goal is to achieve a result so naturallooking it is hard to discern that a natural tooth does not occupy the edentulous space. It is strongly recommended that candidates for every Accreditation case type work with a mentor, especially one who has been calibrated as an examiner.

Successful management and treatment planning demands mastery not only of prosthetic concepts,

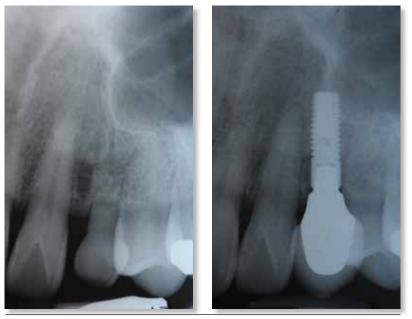

Figures 5a & 5b: Preoperative and postoperative radiographs must document the edentulous space or failing tooth to be replaced.

A common problem in this case type is underestimating the time required to establish ideal tissue architecture.

but also of the parameters of health imposed by the periodontal architecture.² Although some restorative dentists may provide advanced surgical procedures to their patients, in many cases effective treatment involves an interdisciplinary team. This team typically consists of the restorative dentist and the surgeon, who may be involved in site development or the placement of the implant. Regardless of who performs the surgery (if it is indicated), the key responsibility remains the orchestration of the treatment planning by the restorative dentist with a protocol that will provide predictable, durable, and esthetic results.^{3,4}

A predictable protocol begins with a complete understanding of the options to restore the patient's health and function. This protocol starts with a visualization of the desired solution; this is then studied and modulated in three dimensions through the use of diagnostic models and a wax-up of the intended result. From this dental "blueprint," stents can be fabricated and utilized in both the surgical and restorative phases to effectively reproduce the anticipated results.⁵ The restorative dentist will find great value in methodically and patiently manipulating the prototype restorations to help establish the best possible periodontal architecture.^{6,7}

Dr. Chan should be commended for his fine demonstration of each of these elements of case management and the final result. His conservative approach in limiting the treatment to the edentulous areas of ##6-11 was well within the parameters of this case type (Fig 6). His model analysis and diagnostic waxup allowed him to make key decisions in managing the spaces and developing the appropriate stents to be used during treatment. His understanding of the biology of the system facilitated his planning in the ideal placement of the implant in three dimensions. His attention to detail in managing the prototype ensured the predictability of the

tissue architecture and what appears to be a healthy and sustained result. His keen eye identified those elements of macro- and micro-esthetics that allow the restorations to "disappear" into the surrounding dentition.

The examiners as a group identified very limited criteria that had faults. Most examiners awarded the case a plus one because of the excellence that was demonstrated. The case passed unanimously. Those criteria that accounted for minor deductions included:

Criterion 53: The opacity was slightly high in the cervical one-third of the cuspids.

Criterion 87: Minor asymmetries were noticed in the contralateral teeth #6 & #11

The Accreditation process represents the ultimate challenge in the mastery of dental esthetics. Achievement of this gold standard of excellence will provide immeasurable rewards for you and your patients.

References

- American Academy of Cosmetic Dentistry. Accreditation examination criteria. Madison (WI). Available from: http://www.aacd. com/proxy.php?filename=files/Dental%20 Professionals/Accreditation/Criteria%20 Sheet%20March%201,%202009%20-%20 Current(1).pdf.
- Garg AK, Finley J, Dorado LS. Single-tooth implant-supported restorations in the anterior maxilla. Pract Perio Aesthet Dent. 1997 Oct;9(8):903-10, quiz 912.
- Hu XL, Li H, Luo J, Qiu LX, Lin Y. Multidisciplinary management of congenitally missing teeth with osseointegrated dental implants: a long-term report. Chin J Dent Res. 2011;14(1):29-36.
- Simeone P, De Paoli C, De Paoli S, Leofreddi G, Sgrò S. Interdisciplinary treatment planning for single-tooth restorations in the esthetic zone. J Esthet Restor Dent. 2007;19(2):79-88, discussion 89.
- Dawson PE. Functional occlusion: from TMJ to smile design. St. Louis: Mosby; 2007. p. 366-77.
- Jansen CE. Guided soft tissue healing in implant dentistry. J Calif Dent Assoc. 1995 Mar;23(3):57-8, 60, 62 passim.
- Lewis S, Parel S, Faulkner R. Provisional implant-supported fixed restorations. Int J Oral Maxillofac Implants. 1995 May-Jun;10(3):319-25. jCD

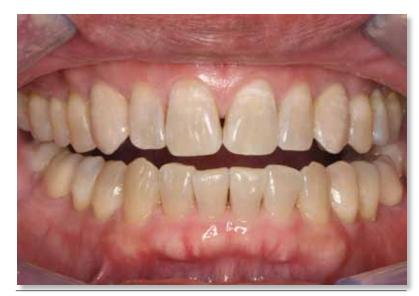

Figure 6: Although smile design deficiencies existed in the balance of the patient's smile, these criteria were not judged because they are not the primary focus of this case type, they were not treated, and they represented a normal state of health.



Dr. Finlay is an AACD Accredited Fellow and has been an AACD Accreditation Examiner since 2008. A 1986 graduate of the University of Maryland, Baltimore College of Dental Surgery, Dr. Finlay practices in Arnold, Maryland.

Disclosure: The author did not report any disclosures.

The #1 most comprehensive Botox/dermal filler training course in dentistry! Over 5000 dental professionals trained from 46 states and 25 countries!

BOTOX® & DERMAL FILLER THERAPY

American

Academy FACIAL

ESTHETICS

For Every Dental Practice

Join the AAFE today

and save an extra

\$200 on tuition

PACE CE

Credits

Featuring: Dr. Louis Malcmacher, Dr Peter Harnois. and the faculty of the American Academy of Facial Esthetics

Limited Attendance! Sign up before March 1 - save up to \$500 plus bring a team member for free!

Upcoming Courses:

- February 3-4 Newark, NJ
- February 10-11 Cleveland, OH
- February 17-18 Louisville, KY
- February 17-18 Denver, Co (Level | & ||)
- February 23-24 Chicago, IL Chicago Dental Society
- March 2-3 Dallas, TX
- March 8-9 Philadelphia, PA Valley Forge Dental Meeting
- March 16-17 Minneapolis, MN
- March 23-24 New York, NY (Levels I, II & III)
- March 30-31 Orlando, FL

*More 2012 dates can be found on our website

Call Today! 1-800-952-0521 or visit: www.FacialEsthetics.org

OUR #1 SELLING BOTOX® AND DERMAL FILLER THERAPY DVD'S

BOTOX AND DERMAL FILLER THERAPY FOR TOTAL FACIAL ESTHETICS These powerful and authoritative over the shoulder treatment DVD's will give you a solid foundation of minimally invasive total facial esthetic techniques.





Special to these DVD's! Two hours of AGD PACE CE credit for each DVD! Order now and save \$150 on the 3 volume DVD set!

Limited Time Offer - Order before March 1, 2012.

Evaluate, Study, and Select

12 Tips for Accreditation Case Type III (Implant or Bridge)

James H. Peyton, DDS, FAACD

Tell both the laboratory technician and the implant surgeon what you are specifically looking for in an Accreditation case.

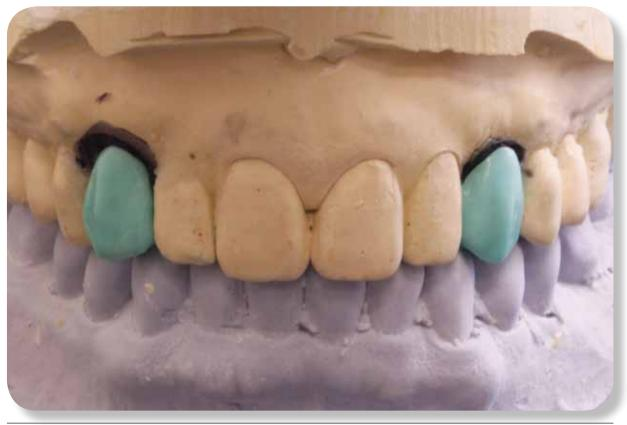

Figure 1: Diagnostic wax-up of the canines to identify the location of the free gingival margins and the buccal/lingual orientation of the restorations.



READ ARTICLES ON CASE TYPE III (especially those in the *Journal* of *Cosmetic Dentistry*), attend lectures, and take hands-on courses.

SELECT A CASE THAT IS FAIRLY STRAIGHTFORWARD and choose a patient who is willing to go through all the procedures and appointments necessary to achieve Accreditation-level results.

SELECT A CASE THAT HAS HEALTHY GINGIVAL TISSUE and that has sufficient contour to recreate the lost gingival architecture.

USE A GREAT LABORATORY TECHNICIAN. Involve the technician on the case from an early stage and plan the case together. The implant surgeon should also be excellent and involved in the case at an early stage. Tell both the laboratory technician and the implant surgeon what you are specifically looking for in an Accreditation case.

TAKE IMPRESSIONS FOR STUDY MODELS. From the study models, create a diagnostic wax-up. With the wax-up, the intended contours can be evaluated (Fig 1).

.

CREATE A SURGICAL STENT TO HELP the surgeon place the implant (Fig 2).

EVALUATE THE SOFT TISSUE CONTOUR and evaluate the need for augmentation (connective tissue graft or bone graft).

STUDY RADIOGRAPHS OR CT SCANS and determine whether the case can be done properly to create an esthetic and functional restoration.

FABRICATE IMPLANT TEMPORARIES THAT ARE SHAPED in the same gingival contour as planned for the final restorations (Fig 3). Similarly, for the bridge case, shape the pontic site to replicate the shape of the final restoration.

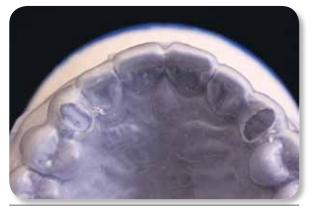

Figure 2: A clear surgical guide to help the surgeon orient the trajectory of the implant osteotomy.

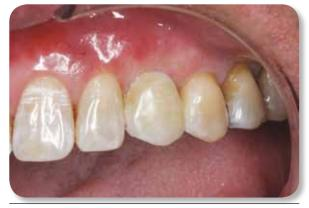

Figure 3: The proximal contacts of the custom provisional crown is placed no more than 4.5 mm from the interdental bone of the adjacent natural tooth.

CUSTOM IMPRESSION COPINGS CREATED from the actual

temporary can give the laboratory technician valuable information about the intended shape of the gingival contour of the implant crown. A custom impression coping is made from an impression of the gingival area of the provisional crown by screwing the implant coping onto the analog. The analog, sometimes referred to as the "implant replica," was used twice in this case. It was first used in the plastic cup embedded in plaster and pink silicone (Gingitech, Ivoclar Vivadent; Amherst, NY) to capture the shape of the custom provisional crown. The second time the analog was used was in the master model that the ceramist utilized to make the custom UCLA implant abutment and final crowns. The pink silicone was used to capture the contours of the apical one-third of the provisional crown. It is commonly used as a soft tissue replica that helps the lab technician visualize the shape of the soft tissue around an implant. Flowable composite is added around the impression coping (Figs 4a-5b).

FOR THE BRIDGE CASE, IT IS IMPORTANT to create a very natural-appearing connector. Avoid making the connector too wide.

ALSO IN A BRIDGE CASE, MAKE SURE to create an ovate pontic. This should be established with the temporary; this information must be passed on to the laboratory technician.

Acknowledgment

.

The author thanks Dr. David Chan for the use of his images for this article.

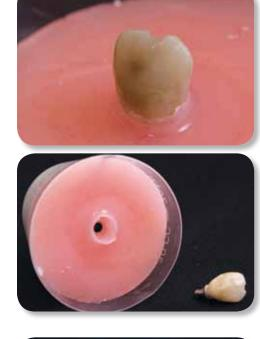

Figures 4a & 4b: The shape of the soft tissue is captured by using the apical onethird of the custom provisional crown.



Figures 5a & 5b: Custom-made implant impression copings.





Dr. Peyton is an AACD Accredited Fellow and has been an AACD Accreditation Examiner for six years. A part-time instructor at the UCLA School of Dentistry, he practices in Bakersfield, California.

Disclosure: The author did not report any disclosures.



Knight Dental Group Nothing Compares to Knight

Uncompromising excellence in every implant case... you deserve the best.

> For details about our implant restorations and any special offers, scan this ad or call us at: 800-359-2043

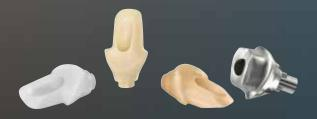

Implant Solutions



Rauliara Monser 22 den , Cot, AAACD

American Academy of Cosmetic Dentistry[®] ACCREDITED MEMBER

Knight Dental Group, CDL, DAMAS I (800) 359-2043 I www.knightdentalgroup.com

The Harmony of Pink



& White

The Beauty and Renewal of Gingivae

You Nino, DDS

INTRODUCTION

Advances in technology have created many options in dental therapy. Implant therapy is becoming widely used to improve patients' oral function and make them satisfied. Clinicians are discovering the anatomical relationship of implant and soft tissue with the limitations of implant therapy. On the other hand, patients are demanding more beautiful smiles. Therefore, it is necessary to consider the harmony of pink and white in esthetic and functional restorative therapy.

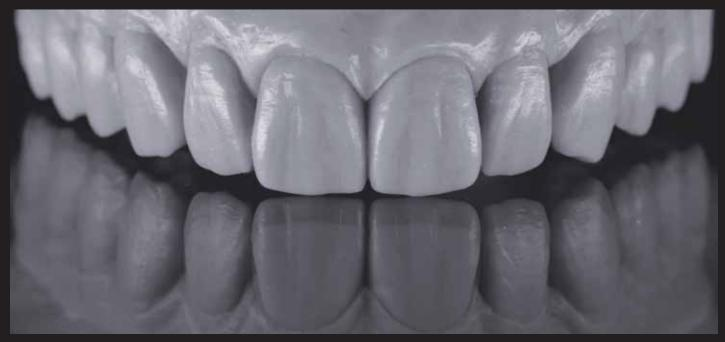

A goal was to improve the gingival levels and harmonize with the coronal portion.

"In implant therapy for edentulous cases, it is difficult to

The Things We Know

class	Restorative environment	Proximary limitation	Vertical soft tissue limitation
1	Tooth-tooth	1mm	Smm
2	Tooth-pontic	N/A	6.5mm
3	Pontic-pontic	N/A	6.0mm
4	Tooth-implant	1.5mm	4.5mm
5	Implant-pontic	N/A	5.5mm
6	Implant-implant	3mm	3.5mm

Classification of predicted height of interdental papillae. (Table adapted with permission.¹)

Key Points of Diagnosis and Planning in Smile Design

The position of central incisors is a point of reference that depends on front face assessment, vertical proportions, and lip-tooth relationship.²

- decide the position of central incisors' edge for lip
- change the position of upper molars for one of central incisors
- set position of lower dentition to fit with upper one
- improve the gingival levels and harmonize with the coronal portion.

recover esthetically when the lip line is high."

The Things We Pay Attention To

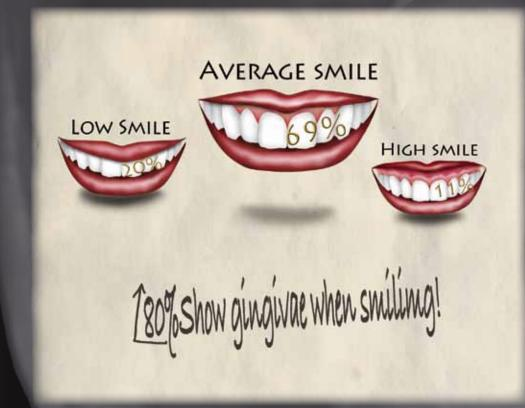

The percentages of different smile types (low smile 20%, average smile 69%, high smile 11%).³

In implant therapy for edentulous cases, it is difficult to recover esthetically when the lip line is high.

Esthetic problems for prostheses in implant therapy include the following:

- incorrect dental proportion
- inverted smile line
- rectangular teeth and long contacts
- incorrect tooth axis and zenith position.

VISUALLY SPEAKING

The Esthetic Quadrant Concept

In view of the four points shown in the Esthetic Quadrant Concept, it is important to make artificial gingivae to improve esthetics in the following areas:

- a. lip
- b. hard, soft, and implant-surgical zone
- c. restorative zone
- d. visible zone.4

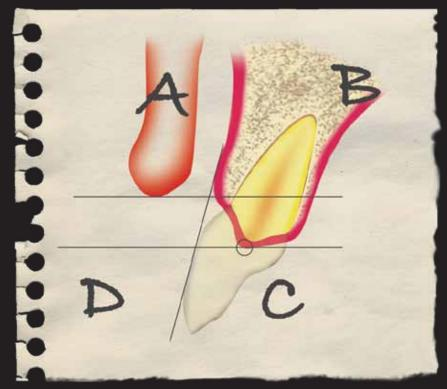

Esthetic Quadrant Concept.

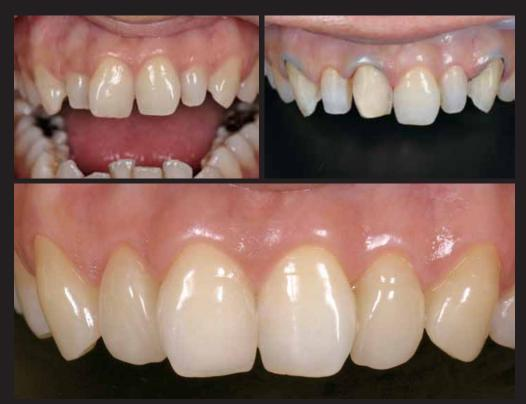

Veneers provide natural-looking beauty (teeth restored: #6, #7, #8, #10, #11).

Case 1: Veneers' Natural Beauty

Veneers provide natural-looking beauty. Pink in normal soft tissue enhances beauty. The shape of the teeth depends on the level of dental papillae.

Case 2

The patient, a 22-year-old female, was very self-conscious about her appearance. She had many cavities and had had orthodontic treatment, which failed. New treatment included extraction of all upper teeth except #16. The oral surgeon placed seven implants in her upper jaw because she rejected a self-removable denture. The author elevated the lower occlusal plane and set a denture with gingivae for the upper. The shape in the bottom of the pontic is flat or convex, making it easier to keep clean. She now has an attractive smile.

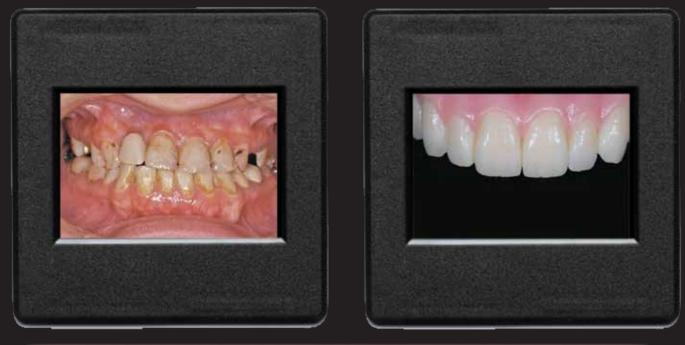

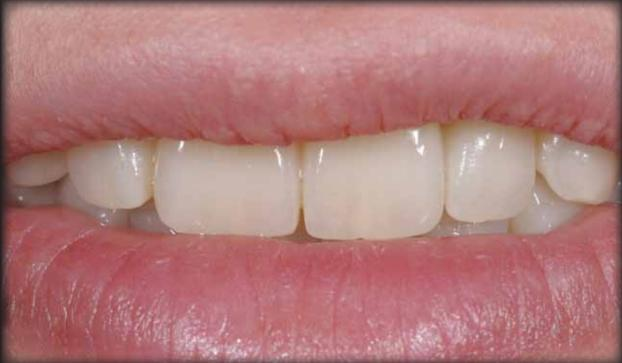

New treatment included extraction of all upper teeth except #16.

VISUALLY SPEAKING

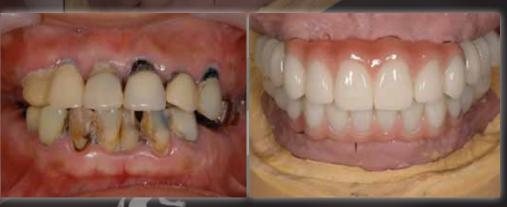

The shape in the bottom of the pontic is flat or convex, making it easier to keep clean.

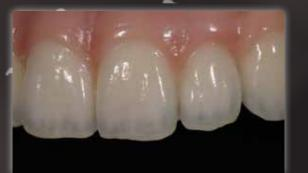

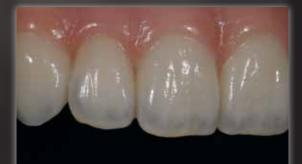

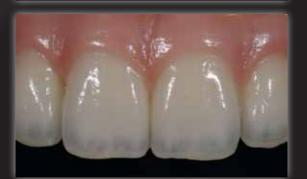

Case 3

The patient, a 50-year-old female, had been unhappy with the appearance of her smile for several years. She presented with periodontitis and cavities. Treatment included extraction of all teeth. An oral surgeon performed a sinus lift and placed nine implants in the upper jaw. The author looked for stable position because the mandibular position was imbalanced. Then the oral surgeon placed eight implants in the lower jaw. Thanks to the full-mouth implant restoration, the patient now has a brilliant smile.

Setting provisional restorations with gingivae can harmonize the shade of pink with the lips.

Note the artistic gingivae.

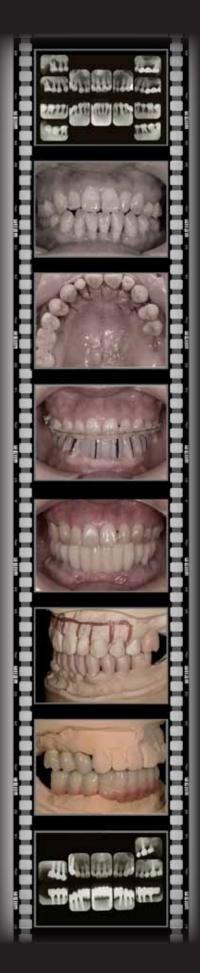

Case 4

The author diagnosed whether the 31-year-old patient's teeth were good or failing after the patient had a primary treatment for aggressive periodontitis. The author extracted all failing teeth and an oral surgeon placed four implants in the upper jaw. An orthodontist moved teeth to decide the incisal position. After that was completed, the oral surgeon placed eight implants in the patient's lower jaw. Making artificial gingivae was necessary to improve the overall outcome and esthetics.

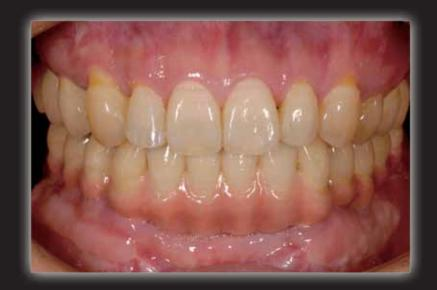

Making artificial gingivae was necessary to improve the overall outcome and esthetics.

Acknowledgments

The author sincerely thanks Dr. Masatoshi Matsukawa (Tokyo, Japan) for his surgical work and Dr. Hatsuhiko Kaji (Tokyo, Japan) for his orthodontic work. He also thanks Yasuhiro Odanaka, CDT (Oral Design; Tokyo, Japan), for the case shown on page 47; Yoshimi Nishimura, CDT (Dental Creation Art; Osaka, Japan), for the case shown on page 48; and Takayuki Kobayashi, CDT (Dental Design Basis; Kanagawa, Japan), for the case shown on page 49. He also expresses special gratitude to Dr. Thomas Trinkner for his kindness.

References

- 1. Salama H, Salama MA, Garber D. Adar P. The interproximal height of bone: a guidepost to predictable aesthetic strategies and soft tissue contours in anterior tooth replacement. Pract Perio Aesthet Dent. 1998;10:1131-41.
- Spear FM, Kokich VG, Mathews DP. Interdisciplinary management of anterior dental esthetics. J Am Dent Assoc. 2006 Feb;137(2):160-9.
- Tjan AHL, Miller GD, The JG. Some esthetic factors in a smile. J Prosthet Dent. 1984;51:24-8.
- Coachman C, Salama M, Garber D, Calamita MA, Salama H, Cabral G. Prosthetic gingival reconstruction in the fixed partial restoration. part 3. Int J Periodontics Restorative Dent. 2010;30:19-29.

Other Sources

Barzilay I, Tamblyn L. Gingival prostheses—a review. J Can Den Assoc. 2003;69:74-8.

Edelhoff D, Yildirim M. A review of esthetic pontic design options. Quintessence Int. 2002;33:736-46.

Goodacre CJ. Gingival esthetics. J Prosthet Dent. 1900;64:1-12.

Lynn BD. The significance of anatomic landmarks in complete denture service. J Prosthet Dent. 1964;14:456.

Rosa DM, Zardo CM, Souza Neto J. Protese fixa metalo-ceramica dento-gingival: uma alternativa entre as solucoes esteticas. Sao Paulo: Artes Medicas; 2003.

Salama M, Coachman C, Garber D, Calamita MA, Salama H, Cabral G. Prosthetic gingival reconstruction in the fixed partial restoration. part 2: diagnosis and treatment planning. Int J Periodontics Restorative Dent. 2009;29:S73-S81.

Salama H, Salama M, Garber D, Adar P. The interproximal height of bone: a guidepost to predictable aesthetic strategies and soft tissue contours in anterior tooth replacement. Pract Perio Aesthet Dent. 1998;10(9):1131-41; quiz 1142.

Spear FM, Kokich VG, Mathews DP. Interdisciplinary management of anterior dental esthetics. J AM Dent Assoc. 2006 Feb;137(2):160-9. **jCD**



Dr. Nino practices in Tokyo, Japan. He can be contacted via e-mail at ninonino2380dd@yahoo.co.jp

Disclosure: The author did not report any disclosures.

A perfect fit... for strength, precision and aesthetics

Implant-based Innovation - Exclusively from Aurum Ceramic

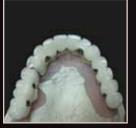

EASI-ACCES[™] Technique - Where Art Meets Science

- Lingual screw access, designed where necessary.
- Vastly improved hygiene compared to traditional frameworks.
- From simple single units to complex full arch situations.



Custom Milled Bars, Overdentures and Hybrids

- Digitally created, patient specific, custom designs.
- Precision-milled from solid titanium and Zirconia
- (with titanium interface, if specified).
- Exceptionally strong. Just screw in place!
- Suitable for all implant indications.
- Surface finished according to prescription.
- Protected by 10 year Warranty.*

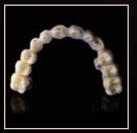

Opalite[®] Screw-Retained Bridges

- Full Arch, Full Contour.

- Custom CAD designed from your fixture level impression.
- Precision-milled from solid Zirconia for unparalleled strength, perfect fit and easy seating.
- Amazing translucency for perfect balance throughout the mouth.
- Full spectrum of shades available. Added aesthetics with cutback technique.

* NOTE: All Aurum Ceramic titanium bars milled by Core 3d Centres™ are protected by a 10 year Warranty.





Call your closest Aurum Ceramic Laboratory TOLL FREE

IN NEVADA, UTAH, COLORADO AND ARIZONA: 1-877-254-5334 IN WASHINGTON, OREGON, MONTANA AND IDAHO: 1-800-423-6509 OTHER NORTH AMERICAN LOCATIONS: 1-800-661-1169

www.aurumgroup.com

CLINICAL COVER STORY

The Laboratory Ceramist: An Integral Team Member

A Successful Collaboration Creating Veneer Restorations

Abstract

Dental materials and techniques continue to evolve, especially in response to the surge in cosmetic procedures. Dentists are being inundated with material advances and time-saving techniques. Amidst all these developments, however, the interdisciplinary importance of the laboratory ceramist/technician can sometimes be neglected. This article highlights the collaborative relationship between dentist and ceramist, the significance of their partnership, and the relevance of the scientific knowledge and artistic skills possessed by laboratory personnel in the outcome of predictable and esthetic restorations.



CLINICAL COVER STORY

Droducing esthetically pleasing and predictable restorations is a creative process requiring input from the patient, dentist, and ceramist.



Figure 1: Full-face preoperative view of the patient's dentition.

Introduction

The armamentarium of restorative materials available today help make dental procedures faster, easier, and more predictable but can also be somewhat bewildering. Often designed with specific characteristics useful for particular modalities—whether superior esthetics for anterior dentition, strength and durability for posteriors, ease of use, or any myriad of advanced properties—each material has its advantages and disadvantages. Producing esthetically pleasing and predictable restorations is a creative process requiring input from the patient, dentist, and ceramist.

While the roles of the patient and dentist are a given, inclusion of the ceramist during treatment planning can sometimes be overlooked. Dentists should rely on laboratory technicians and ceramists for their knowledge and expertise as important members of the interdisciplinary team. Trained to combine artistic skill with their knowledge of material handling properties, tooth anatomy, stains, glazes, and substrates,¹⁻³ laboratory ceramists specialize in recreating tooth color, form, and function according to the patient's and dentist's desired specifications.³⁻⁵ Simultaneously, they are fabricating long-lasting, functional, and lifelike restorations indistinguishable from natural dentition. ^{1,2,3}

In many cosmetic cases, there will be more than one material and technique suitable for treatment. For instance, conservative smile makeovers with worn and/or misshapen dentition could be treated with porcelain laminate veneers created from feldspathic porcelain layering techniques or with a pressable ceramic using the cut-back technique.⁶⁻¹⁰ An assessment of patient expectations, esthetics, tooth position, color, shape, angulation, and substrate, as well as functional considerations and occlusal relationships, all help dictate the appropriate material and procedure.⁶⁻¹⁰ The importance of communication between dentist and ceramist becomes apparent when the number of factors affecting achievement of a successful restoration are considered.

Also to be considered are the experience levels of the dentist and ceramist. It may be advisable for a less experienced dentist to collaborate with an experienced laboratory partner. Together, a design plan is created to maximize material selection and technique, deliver the patient's anticipated results, and ensure the predictability of the restorative outcomes.^{11,12}

Case Presentation

A 29-year-old female presented with crowding of the anterior teeth and rotation of the central incisors, which she felt were too square (Figs 1-3). She presented with an uneven gum line, and her smile did not represent the desired Golden Proportion. The comprehensive examination revealed an overall healthy dentition with excellent periodontal health, a stable occlusion, and no presence of decay. However, in addition to the rotated and crowded teeth, the patient had slightly worn anterior central incisors; an old, stained, and worn composite resin restoration on the facial of tooth #10; and a deficient buccal corridor. She also presented with flat incisal edges on the cuspids that gave a worn appearance, and teeth #6 and #7 were longer than their contralateral counterparts (Fig 4). Dissatisfied with her condition, the patient desired a brighter and whiter smile with straight, slightly longer teeth, and a "fuller" appearance.

Treatment Planning

The possibility of orthodontics was discussed with the patient as an option, but she wanted longer, whiter teeth with a different shape. Therefore, porcelain veneers were the treatment of choice for teeth ##3-14 and ##19-30. The goal was to improve the proportions, rotations, and length. To achieve proper gingival symmetry, a gingivectomy was required on teeth ##7-10 (WaterLase YSGG hard/soft tissue laser, Biolase Technology; Irvine, CA) (Fig 5).

To minimize the patient's travel between Miami, where she lived, and our office in Northern Virginia, a wax-up was not prepared in advance. Therefore, as the patient wanted a slightly lengthened dentition, a resin mock-up was performed intraorally to determine the proper length, width, and general proportions of the new smile. The patient was left unanesthetized to evaluate her overall smile, as well as the length of her teeth with her upper lip at rest. Details of the design were noted and included as part of the laboratory prescription.

However, to better visualize teeth proportions and determine central incisor length and width, bulk reduction of proximal line angles of the central incisors was completed prior to the composite mock-up (Fig 6). The patient chose treatment up to and including the first molars to avoid a noticeable shade difference in her smile. Slice preparations between the central and lateral incisors were necessary to straighten

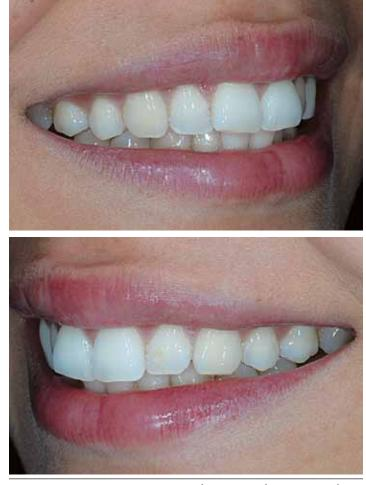

Figures 2 & 3: Preoperative 1:2 views showing overlapping, crowding, and rotation of the short central incisors.

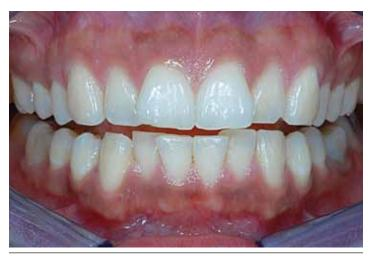

Figure 4: Preoperative 1:2 retracted view of the gingival asymmetry in *##*7-10.



Financing as advanced as the care you provide.

Sometimes the best surprise is getting exactly what you expect.

ChaseHealthAdvance takes the complexity out of patient financing.

Give your patients just what they need from financing – a straightforward plan with affordable monthly payments. Patients choose a plan and know exactly what to expect from the first payment to the last. No surprises.

- 12, 18 and 24 month no interest plans
- Convenient online application
- Generous credit lines for comprehensive care
- No Surprise financing

OUR NEW, EASIER-TO-USE WEBSITE IS NOW AVAILABLE.

Give your patients a trusted payment option to start their care: ChaseHealthAdvance.com/JCD 1-888-388-7633





Information above is for providers and not for patient distribution. ©2012 JPMorgan Chase & Co. All rights reserved JC0112

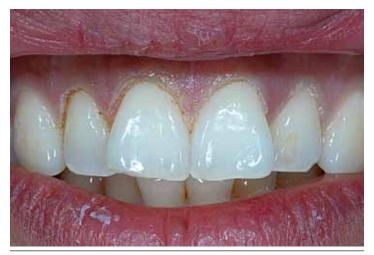

Figure 5: Gingival recontouring was performed using a hard/soft tissue laser to achieve proper gingival heights and zenith.

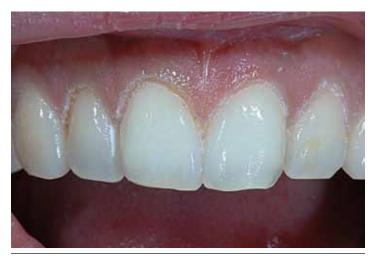

Figure 6: Bulk reduction of the proximal line angles of the central incisors was performed to better visualize teeth proportions prior to the intraoral composite mock-up and to determine the appropriate central incisor length and width.

the central incisors, eliminating both overlap and crowding while simultaneously creating the proper spacing and height-to-width ratio required for the ceramist to produce the desired Golden Proportions (Figs 7 & 8). Minimal preparation was required on the premolars and molars.

To attain the desired difference in length between the incisal edges of the central and lateral incisors, a measurement was taken and included with the laboratory instructions. Adding porcelain to the facial aspect of the premolars would increase the buccal corridor; therefore, the proper information was relayed to the ceramist.

Material Selection

Due to the generally conservative nature of the restorations, several available materials were suitable for use. The feldspathic porcelain layering technique and the cut-back technique using pressable ceramic (IPS Empress, Ivoclar Vivadent; Amherst, NY) were both options. However, high-translucency lithium disilicate (IPS e.max HT)—using the cut-back and layering technique—was the material of choice primarily due to its translucent optical properties and material strength. Featuring a relatively low refractive index, lithium disilicate mimics the light transmission observed in natural dentition¹³⁻¹⁷ and provides a distinct advantage in translucency over other materials, particularly opaque zirconia.¹⁷

Produced with varied optical properties (i.e., high opacity [HO], medium opacity [MO], low translucency [LT], and high translucency [HT]), lithium disilicate ingots display true-to-nature properties and exceptional esthetics, making it ideal for this case due to the patient's preparation shade of A1/B1.¹³⁻¹⁷ Darker teeth would have shown through the translucent lithium disilicate material.

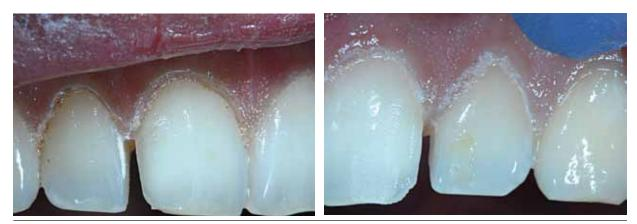

Figures 7 & 8: Slice preparations between ##7-10 were required to create proper spacing and achieve Golden Proportions.

CLINICAL COVER STORY

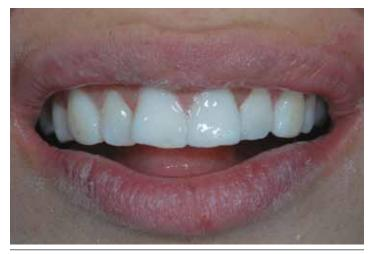

Figure 9: Provisional restorations were created from the preoperative dentition because a prior wax-up had not been created.

Strength-wise, lithium disilicate contains approximately 70% by volume needle-like crystals in a glassy matrix^{13,14} and is uniquely designed with a controlled size, shape, and density to demonstrate greater strength and durability.¹³⁻¹⁵

After considering all factors involved, the interdisciplinary team agreed to create 24 IPS e.max HT veneers for teeth ##3-14 and ##19-30. To attain optimal esthetics, an OM2.5/OM3 blend (Vita 3D-Master Shade Guide, Vident; Brea, CA), medium translucency in both volume and intensity, with a light to medium texture, was chosen for the final shade.

Provisionals

As previously mentioned, an intraoral composite diagnostic mock-up was prepared in place of a pre-fabricated wax-up to minimize the patient's trips between Florida and Virginia. An impression was made of her existing dentition to use as a matrix for her provisional restorations once her preparations and final impressions were completed (Fig 9). Prior to placing the provisional restorations, a symmetry bite was taken to verify midline and avoid canting, and a photograph of this in place was sent to the laboratory, along with a photograph of the preparation shade.

A bleach shade was selected for the provisional restorations, which were placed with a resin-based temporary luting material (Telio CS, Ivoclar Vivadent), which was chosen for its high translucency to ensure esthetic results as well as its adhesive properties.¹⁸ As an important step in the treatment process, the provisionals enabled the patient to maintain function and esthetics while protecting exposed surfaces. They also allowed her to preview the planned final restorations and suggest changes in esthetics, size, shape, etc. Serving the dentist as a diagnostic tool, provisionals provide the clinician with an opportunity to evaluate the proposed esthetic design and function before fabricating the final restorations.¹⁸

Occlusal adjustments were completed, and the provisional restorations were finished utilizing a selection of fine diamond burs, followed with a finishing cup (Enhance, Dentsply; Milford, DE). A thin layer of provisional glaze (BisCover, Bisco; Schaumburg, IL) was brushed onto the restorations, after which they were light-cured. The patient was given home care instructions and provided with an electric toothbrush (Philips Sonicare, Philips Oral Healthcare; Snoqualmie, WA) to maintain optimal tissue health.

Laboratory Protocol

It is imperative for dentists to effectively communicate to the ceramist what the patient wants to accomplish. The dentist and his or her laboratory colleague then collaborate on how best to meet the patient's esthetic expectations while delivering optimal function and longevity.¹² Pre-preparation aspects of the dentition, including mathematical measurements needed to attain the proper proportions, number of teeth involved, preparation design, functionality, and materials all need to be considered by both dentist and ceramist.¹⁹ In this case, detailed instructions relayed to the laboratory included material selection, width-to-length ratios of central incisors, shade selection, value, tooth morphology, surface texture, cervical/body preparation shades, and incisal translucency (volume and intensity).

Photographs are an essential communication tool to be included with the laboratory prescription and should include preoperative, preparation, and preparation shade views. An incisal view of the teeth in occlusion is also beneficial for verifying the mounting of the case. To ensure precision mounting on the articulator and prevent canting and midline discrepancies, a symmetry bite should also be included (Fig 10). Such detailed instructions serve as a "recipe" to enable the ceramist to apply his or her skills and expertise in the fabrication of longlasting, functional, and esthetic restorations.

In this particular case, due to the patient's distant residence, a review of the final wax-up was preferred for evaluating the smile design and making any final changes before pressing (Fig 11). The case was then returned to the laboratory with a detailed request to shorten the laterals slightly and round off the distal incisal corners of the upper central incisors.

Working with IPS e.max ingots HT BL3, the ceramist cut back from the incisal third onto the labial surface and layered the fabrications with porcelain powder (IPS e.max Ceram) (Figs 12-15). The case was then fired in a Programat P500 oven and mounted on a Stratos articulator (both Ivoclar Vivadent).

As the cervical part of prepared teeth is naturally warmer, and because the veneer was thin, some natural color would show through the translucent veneer. Therefore, preparation shade A1/B1, similar to the ND2 shade referenced in the IPS

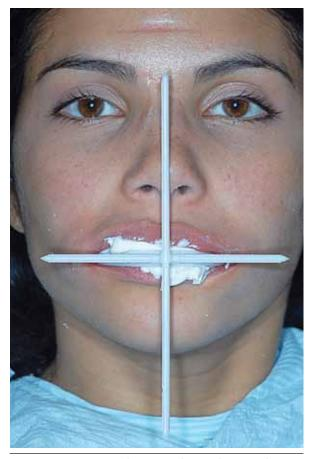

Figure 10: A symmetry bite was taken and sent to the laboratory with a photograph to verify midline and cant.

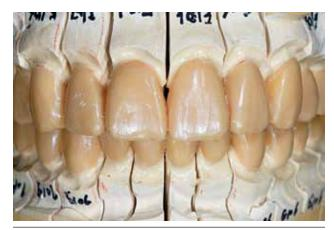

Figure 11: The dentist performed a review of the final wax-up prior to pressing to ensure that it represented his and the patient's desires.

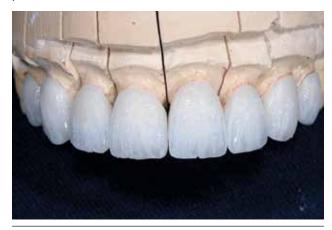

Figure 12: View of the full-contour lithium disilicate veneers prior to cutback.

Natural Die Material Shade Guide, was chosen to obtain a seamless match. When layering was complete, the veneers were treated with a 9% hydrofluoric acid etch (Porcelain Etch, Ultradent; South Jordan, UT) to prepare them for cementation.

Cementation

Upon return from the laboratory, the veneers were placed on the model to verify proper fit. The patient was anesthetized and the provisional restorations removed. The teeth were cleaned with a pumice and peroxide slurry, followed by a chlorhexidine gluconate disinfecting scrub (Consepsis, Ultradent) before the veneers were tried in to evaluate fit and esthetics.

Once the patient approved her smile makeover, the restorations were removed, cleaned with 37% phosphoric acid (Ultradent) and rinsed. The veneers were then treated with a primer (Silane Primer, Kerr; Orange, CA) and set aside.

To complete the adhesive protocol, the teeth were treated with a 37% phosphoric acid etch for the required 15 seconds, then rinsed. A thin layer of Excite bonding resin (Ivoclar Vivadent) was applied to the etched teeth and lightcured for 10 seconds. The restorations were bonded with a light-cured resin luting cement (Variolink Veneer Cement, Ivoclar Vivadent) in shade +1. No catalyst was used. After initial cleanup, a Cerisaw (Denmat; Santa Maria, CA) was used to remove residual cement interproximally, and a sharp sickle scaler was utilized to eliminate excess cement from the margins.

Occlusion was verified using articulating paper (Accufilm, Parkell; Edgewood, NY) with a light coat of petroleum jelly applied to prevent the recorded ink marks from being erased by saliva. To evaluate excursive movements, the patient was asked to chew on rope wax on one side, with the articulating paper placed on the opposite side. The procedure was performed for both sides. Evaluated in this fashion,

59

search SMARTER

Tap into the incredible network of the **American Academy of Cosmetic Dentistry** with the Cosmetic Dentistry Marketplace. The Marketplace is the premier search tool for dentists professionals worldwide. Find the supplies and services you need, within the network of the association you trust.

Start your search today at cosmeticdentistrymarketplace.com



It may be advisable for a less experienced dentist to collaborate with an experienced laboratory partner.

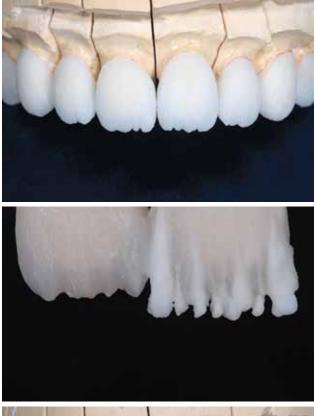

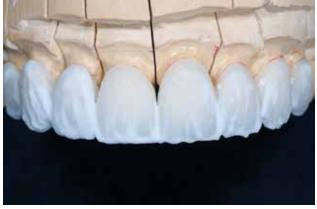

Figures 13-15: The cutback allowed for internal incisal staining and layering of the porcelain powder (e.max Ceram).

occlusion was observed during a true chewing cycle to eliminate any excursive interferences. This was especially important in this patient's case to prevent tenderness and potential fractures caused by occlusal interferences.

A fine, football-shaped diamond was used to smooth the lingual surface, followed with an Enhance finishing cup to avoid leaving a discernible margin. The next day, the patient's occlusion was reevaluated to guarantee proper fit and function and eliminate any discomfort. Postoperative photographs were also taken (Figs 16-18).

Conclusion

Clear and direct communication between the dental team, laboratory personnel, and the patient is essential in order to routinely and predictably achieve consistent esthetic results.²⁰ Laboratory ceramists are specially trained as skillful artisans to conceive and construct dental restorations with the goal of satisfying the expectations of both dentist and patient.²⁰ Dentists rely upon their laboratory colleagues' knowledge of dental anatomy and function, coupled with a mastery of materials and their handling properties, to translate their meticulous clinical and esthetic parameters into functional and esthetically pleasing restorations. Ceramists, due to their skills in combining the above with artistic creativity and their ability to foresee superior esthetic results, are an indispensable and integral part of the dental team.^{21,22}

Acknowledgment

The author thanks the patient in this case for entrusting him to complete her beautiful smile makeover and for her willingness to travel from Florida to Virginia to complete the case. He also thanks Ryan Chung (Golden Vertical Ceramics; Oakton, VA) for his talent and attention to detail.

References

- Heymann HO. The artistry of conservative esthetic dentistry. J Am Dent Assoc. 1987 Dec;Spec. No:14E-23E.
- 2. Carlson RS. Dental artistry. Gen Dent. 2003;54(4):326-30.
- Sockwell C. Clinical evaluation of anterior restorative materials. Dent Clin North Am. 1976;20(2):403-22.
- 4. Bauer J, Chiappelli F, Spackman S, Prolo P, Stevenson R. Evidence-based dentistry: fundamentals for the dentist. J Calif Dent Assoc. 2006;34(6):427-32.
- Friebel M, Povel K, Cappius HJ, Helfmann J, Meinke M. Optical properties of dental restorative materials in the wavelength range 400 to 700 nm for the simulation of color perception. J Biomed Opt. 2009;14(5):054029.

CLINICAL COVER STORY

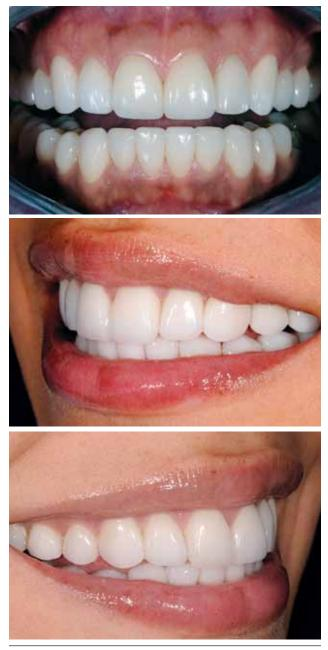

Figures 16-18: Postoperative views of the final restorations show a natural-looking, beautiful, and harmonious smile.

- Giordano R. A comparison of all-ceramic restorative systems. J Mass Dent Soc. 2002;50(4):16-20.
- Magne P, Douglas WH. Porcelain veneers: dentin bonding optimization and biomimetic recovery of the crown. Int J Prosthodont. 1999;12(2):111-21.
- Calamia JR. Etched porcelain facial veneers: a new treatment modality based on scientific and clinical evidence. NY J Dent. 1983;53(6):255-9.

- LeSage B, Milnar F, Wohlberg J. Achieving the epitome of composite art: creating natural tooth esthetics, texture, and anatomy using appropriate preparation and layering techniques. J Cosmetic Dent. 2008;24(3):132-41.
- Weston JF. Conservative, simple, efficient: no-prep smile design, using a single shade, modern, direct material. J Cosmetic Dent. 2011;27(3):50-60.
- Kahng LS. Patient-dentist-technician communication within the dental team: using a colored treatment plan wax-up. J Esthet Restor Dent. 2006;18(4):185-93; discussion 194-5.
- Nanchoff-Glatt M. Clinician-patient communication to enhance health outcomes. J Dent Hyg. 2009;83(4):179.
- McLaren EA, Phong TC. Ceramics in dentistry—part I: classes of materials. Inside Dentistry. 2009;5(9):94-103.
- 14. Tysowsky GW. The science behind lithium disilicate: a metal-free alternative. Dent Today. 2009;28(3):112-3.
- 15. Reynolds JA, Roberts M. Lithium-disilicate pressed veneers for diastema closure. Inside Dentistry. 2010;6(5):46-52.
- Horowitz JC. Lithium disilicate: masking discolored teeth. Dent Today. 2011;30(10):114-8.
- 17. Culp L, McLaren EA. Lithium disilicate: the restorative material of multiple options. Compend Contin Educ Dent. 2010;31(9):716-5
- Völkel T. Telio everything for provisionals: scientific documentation. Schaan, Liechtenstein: Ivoclar Vivadent; 2010. p. 1-12.
- Ohyama H, Nagai S, Tokutomi H, Ferguson M. Recreating an esthetic smile: a multidisciplinary approach. Int J Periodontics Restorative Dent. 2007;27(1):61-9.
- 20. Rieder CE. The role of operatory and laboratory personnel in patient esthetic consultations. Dent Clin North Am. 1989 Apr;33(2):275-84.
- Corciolani G, Vichi A, Louca C, Ferrari M. Color match of two different ceramic systems to selected shades of one shade guide. J Prosthet Dent. 2011 Mar;105(3):171-6.
- 22. Hatai Y. Reproducing nature: understanding the composition of natural dentition. Eur J Esthet Dent. 2008;3(4):372-80. **jCD**



Dr. Makarita is an Accredited Fellow of the AACD and maintains a private practice in Oakton, Virginia.

Disclosure: The author did not report any disclosures.

IS YOUR WEB STRATEGY Workinc FOR YOU?

Comain? What is the best

Words? How do I get What do I do with reviews? Do 1 get media? What about

Colory creating ROI for my

higi

Page video? Hou return? Is this

creating ROI for my k Do I own my domain? Wi

the best budget for Google Ad

Words? How do I get maps

positioning? What do I do

with negative online

reviews? Do I get involved

with social media? What

about Twitter? Why is

my competitor

ranking higher than me? What is Page

At Rosemont Media, style and substance are not mutually exclusive. We combine traditional advertising with unparalleled search engine marketing strategies, extensive experience in the aesthetic healthcare industry, and exclusive rights to your market. From custom design to social media marketing, SEO to online reputation management, we have the tools to harness the friends, fans, likes, links, follows, and patient reviews that will bring your vision to life and new patients to your practice.



BUDGET





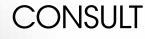

Performance based web strategies.





1010 Turquoise Street, Suite 201, San Diego, CA 92109 Ph. 800.491.8623 www.rosemontmedia.com info@rosemontmedia.com www.facebook.com/rosemontmedia

Call Today: 800.491.8623

Myths vs. REALITIES

ROOT COVERAGE GRAFTING



Edward P. Allen, DDS, PhD W. Peter Nordland, DMD, MS

As options for treatment planning continue to increase, it is critical for clinicians to stay on top of the ever-changing techniques. It is important for us to recognize the dynamics of grafting for root coverage and the options available in order to make a more educated referral to a periodontist when necessary. The *jCD* asked two well-respected educators in the field to share their perspectives and experiences in regard to common myths and realities about such procedures. We are pleased to present in this Myths vs. Realities section, Drs. Edward P. Allen and Peter Nordland, who discuss important reasons why soft tissue grafting is the new reality. The absence of blood and cells prevents graft rejection and also eliminates the capacity of this allograft to carry pathogens.

Dr. Allen's Experience Using AlloDerm for Root Coverage Grafting

Gingival recession presents both an esthetic and a functional concern for patients. With current techniques, coverage of exposed roots can be achieved predictably provided there is no loss of interdental bone or soft tissue.¹ Connective tissue grafts, introduced in the 1980s, are considered to be the "gold standard" for treatment of gingival recession. However, this procedure requires harvesting palatal donor tissue, and in spite of significant refinements in surgical techniques, many patients remain fearful of palatal surgery and resist recommendations for treatment of root exposure and gingival deficiencies. Additionally, there may be inadequate palatal tissue volume as well as anatomical or medical concerns that rule out this area as an acceptable donor source. For these reasons, a substitute for palatal donor tissue is desirable.

AlloDerm (LifeCell, Branchburg, VA), an acellular dermal graft introduced in 1994 for treatment of burn patients, has been demonstrated to be an effective alternative to palatal connective tissue for root coverage grafting. In producing AlloDerm from donated human skin, all blood and cells are completely removed without damaging the connective tissue matrix. The absence of blood and cells prevents graft rejection and also eliminates the capacity of this allograft to carry pathogens. The remaining undisturbed fibrous matrix of natural biological components enables the recipient to mount its own tissue regeneration process.

Myths and Realities

Myth

All acellular dermal grafts are the same.

Reality

AlloDerm is considered the industry standard allograft for soft tissue grafting. Numerous studies, including case series, randomized controlled clinical trials, systematic reviews, and meta-analyses published over the past 17 years document the clinical and histologic efficacy of AlloDerm in root coverage procedures.²⁻¹³ These studies demonstrate root coverage and gain in tissue thickness equivalent to palatal connective tissue grafts. Thus, AlloDerm has a long history of documented success in both medical and dental applications.

Other acellular dermal allografts have become available more recently. Puros Dermis (Zimmer Dental; Carlsbad, CA), introduced in the United States and Canada in 2006, is derived from human skin and undergoes a process of chemical extraction that includes immersion in 1N sodium hydroxide at room temperature for one hour followed by solvent dehydration. The result is a denatured collagen matrix. Additional acellular dermal allografts, such as PerioDerm Acellular Dermis (Dentsply Tulsa Dental Specialites; Tulsa, OK), processed by the Musculoskeletal Transplant Foundation, have been introduced within the past year, most with little to no evidence to support their efficacy in root coverage procedures. While all of these allografts are acellular dermal grafts, their processing methods vary considerably, resulting in different tissue components, different structural integrity, and inconsistency in removal of nuclear fragments. These differences, a result of different proprietary processing methods, result in a potential immune response leading to rejection and varying levels of cytokine production; this can cause resorption or encapsulation of the graft rather than tissue integration as has been demonstrated with AlloDerm.¹⁴ More recently, xenogenic products derived from porcine tissues, such as DynaMatrix (Keystone Dental; Burlington, MA) and Mucograft (Osteohealth; Shirley, NY) have entered the market. These products are resorbable collagen membranes with, in this author's experience, inferior handling characteristics; and to date there is little to no evidence supporting the efficacy of these allograft substitutes for root coverage grafting.

Myth

Palatal connective tissue grafts gain more keratinized gingiva than AlloDerm.

Reality

Gain of keratinized gingiva is an outcome parameter appropriately applied to a surface graft such as a free gingival graft. Gain of keratinized tissue serves as a measure of graft survival and success of that procedure. Current root coverage grafting techniques utilize a coronally advanced flap to partially or completely cover the graft, whether it is palatal connective tissue or AlloDerm. With this technique, most or all of the graft is submerged beneath the original marginal tissue, thereby reducing graft exposure and improving graft survival over root surfaces. Only the portion of the graft left exposed at surgery, or exposed secondarily by retraction of the overlying flap, will result in a gain of keratinized tissue.

Figure 1a: Gingival recession and absence of attached gingiva facial to a maxillary canine with a shallow cervical notch in the exposed root.

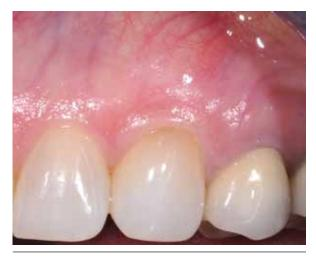

Figure 1b: Optimal esthetics and complete root coverage maintained five years after AlloDerm grafting using the tunneling technique.

Thus, gain of keratinized tissue is not reflective of survival or success of submerged grafts. Studies of submerged grafts, both palatal connective tissue and AlloDerm, show a gain of only 1 to 2 mm of keratinized tissue, with no difference between the two graft types.^{2-9,15-17} There is a greater gain of dense, stable connective tissue beneath the overlying flap than indicated by the nature of the surface with both graft types.⁴ While the overlying tissue masks the graft, it allows for a perfect match of the grafted site with adjacent sites, thereby providing optimal esthetics (Figs 1a & 1b).

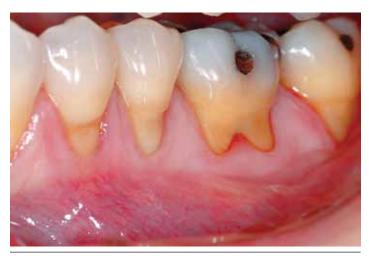

Figure 2a: Miller Class III gingival recession involving four mandibular posterior teeth. The marginal tissue is thin and there is minimal keratinized tissue.

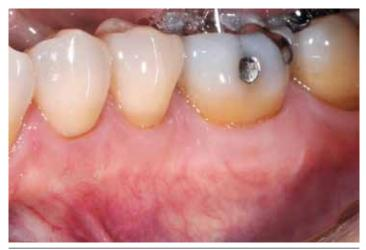

Figure 2b: A thick, wide zone of functional tissue and nearly complete root coverage maintained six years after AlloDerm grafting.

Myth

AlloDerm has limited applications.

Reality

There is a misperception that AlloDerm may not be used in sites with less than 2 to 3 mm of keratinized tissue, and that it is less successful in the mandibular arch, particularly the mandibular anterior region. Actually, all root coverage procedures perform better in the presence of 2 to 3 mm of keratinized tissue, and the mandibular anterior area often presents additional complications of aberrant frenal attachment and reduced vestibular depth.

Root exposure is commonly associated with a deficiency of gingival thickness and width, thus an important objective of root coverage grafting is to enhance the thickness and width of marginal functional tissue (Figs 2a & 2b). As described above, the current technique of totally submerging the graft beneath coronally advanced existing tissue masks the gain of dense functional collagenous connective tissue below the surface. While the submerged graft procedures result in better esthetics than surface grafts, they result in a minimal gain of keratinized tissue. This characteristic is attributable to the technique rather than to the graft material. A totally submerged palatal connective tissue graft, like a totally submerged AlloDerm graft, results in a minimal gain of keratinized tissue. While this surface appearance is pleasing to the patient, it is disturbing to dentists accustomed to seeing the distinct surface change typical of partially or completely exposed grafts.

AlloDerm grafts used for root coverage perform best when completely or almost completely covered by coronally advanced existing tissue (Figs 3a-3c). When more than 1 mm of AlloDerm is left exposed over a root during a root coverage procedure, it is subject to loss.¹⁸ A palatal connective tissue graft can survive with up to a 3-mm exposure over a root.¹⁹ In some sites, particularly the mandibular anterior region, it may be difficult to passively advance and stabilize existing tissue over a graft, leading to excessive graft exposure. This may account for the impression that AlloDerm cannot be used in this region. However, use of a tunneling technique rather than a flap technique for recipient site preparation allows for both passive advancement and control of retraction. The tunneling technique is the preferred recipient site preparation method for either an autograft or an allograft, and it may be used successfully in the presence of an aberrant frenum and/or a shallow vestibule (Figs 4a-4c).



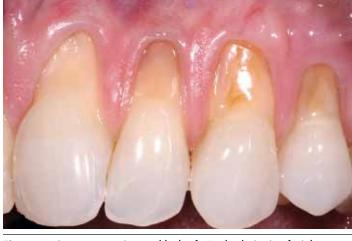

Figure 3a: Severe recession and lack of attached gingiva facial to multiple teeth in the maxillary arch. Cervical lesions are present with minimal involvement of the enamel.

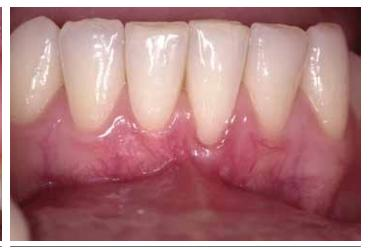

Figure 4a: Shallow recession and absence of attached gingiva facial to the mandibular left central incisor, and thin attached gingiva facial to the right central incisor, complicated by an aberrant frenal attachment and shallow vestibule.

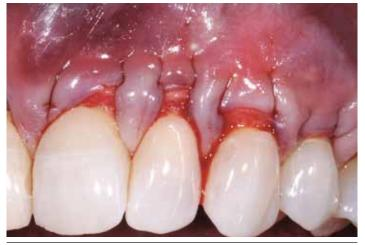

Figure 3b: An AlloDerm graft was placed in a tunnel and the overlying tissue and graft were simultaneously advanced coronally to technique, there is minimal swelling and redness, with rethe cemento-enamel junction with a single continuous sling suture. A establishment of a normal vestibular form. minimal amount of the graft remained exposed.

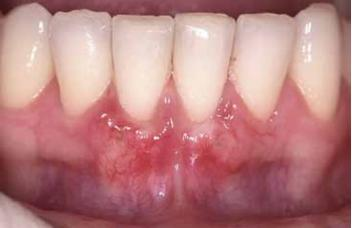

Figure 4b: Two weeks after AlloDerm grafting with the tunnel

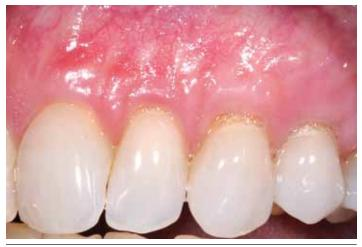

Figure 3c: Eight months after surgery, complete root coverage has been achieved. The enamel defects at the canine and premolar may be restored if desired.

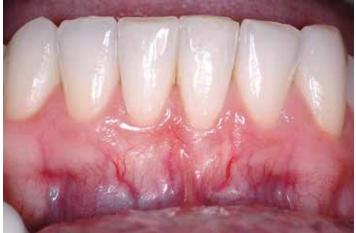

Figure 4c: Thickened marginal tissue, absence of a frenal pull, and normal vestibular depth maintained two years after AlloDerm grafting surgery.

Myth

AlloDerm is too technique-sensitive.

Reality

A more accurate way to state this point is to say that AlloDerm is less forgiving than palatal tissue. AlloDerm performs best when completely covered in root coverage applications. Early graft exposure due to flap retraction leads to greater postoperative problems with AlloDerm than with palatal connective tissue. Thus, the surgical technique must be more precise with AlloDerm than with palatal tissue to achieve good outcomes.

This need for precision has led to the development of a minimally invasive surgical grafting technique that is more stable and heals faster than the traditional open flap procedures. The best recipient site preparation technique for AlloDerm is the tunnel technique, which effectively controls retraction and prevents graft exposure. Special microsurgical instruments, including an Allen end-cutting intrasulcular knife, Allen microsurgical elevators, and an Allen-modified Orban knife (all Hu-Friedy; Chicago, IL) have been developed to facilitate the performance of this technique.

Conclusion

Use of AlloDerm means there is no need to harvest a graft from the palate, a procedure that itself can be technique-sensitive and result in complications. The handling characteristics of AlloDerm are superior to palatal connective tissue, and multiple teeth and sites can be treated in a single visit with AlloDerm. When using the proper instruments and the tunneling technique, root coverage grafting with AlloDerm is actually easier to perform than root coverage grafting with palatal tissue. Following training in the technique, many general dentists with surgical experience routinely perform successful root coverage grafting with AlloDerm (Figs 5a & 5b). Patient acceptance of treatment is higher due to the ability to correct unsightly root exposure without the need to harvest tissue from the palate and without the need for multiple surgical visits when multiple teeth need treatment.

References

- 1. Miller PD. A classification of marginal tissue recession. Int J Periodontics Restorative Dent. 1985;5(2):8-13.
- Aichelmann-Reidy, ME, Yukna RA, Evans GH, Nasr HF, Mayer ET. Clinical evaluation of acellular allograft dermis for the treatment of human gingival recession. J Periodontol. 2001 Aug;72(8):998-1005.
- Chambrone L, Sukekava F, Araújo MG, Pustiglioni FE, Chambrone LA, Lima LA. Rootcoverage procedures for the treatment of localized recession-type defects: A Cochrane systematic review. J Periodontol. 2010 Apr;81(4):452-78.
- 4. Cummings LC, Kaldahl WB, Allen EP. Histologic evaluation of autogenous connective tissue and acellular dermal matrix grafts in humans. J Periodontol. 2005 Feb;76(2):178-86.
- Dodge JR, Henderson R, Greenwell H. Root coverage without a palatal donor site, using an acellular dermal graft. Periodontal Insights. 1998;5(4):5-9.

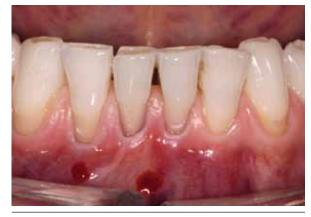

Figure 5a: Vigorous tooth brushing in the presence of a thin periodontium resulted in Miller Class III recession with no attached gingiva facial to the mandibular incisors. (*Image courtesy of Dr. Elizabeth Bakeman, Grand Rapids, MI*.)

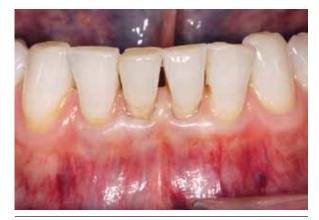

Figure 5b: A thick zone of immobile tissue with nearly complete root coverage 17 months after grafting with AlloDerm. (*Surgery by Dr. Elizabeth Bakeman, Grand Rapids, MI*.)

- Gapski R, Parks CA, Wang H-L. Acellular dermal matrix for mucogingival surgery: a meta-analysis. J Periodontol. 2005 Nov;76(11):1814-22.
- Harris RJ. A comparative study of root coverage obtained with an acellular dermal matrix versus a connective tissue graft: results of 107 recession defects in 50 consecutively treated patients. Int J Periodontics Restorative Dent. 2000 Feb;20(1):51-9.
- Henderson RD, Greenwell H, Drisko C, Regennitter FJ, Lamb JW, Mehibauer MJ, Goldsmith LJ, Rebitski G. Predictable multiple site root coverage using an acellular dermal matrix allograft. J Periodontol. 2001 May;72(5):571–82.
- Novaes AB Jr., Grisi DC, Molina GO, Souza SL, Taba M Jr., Grisi MF. Comparative 6-month clinical study of a subepithelial connective tissue graft and acellular dermal matrix graft for the treatment of gingival recession. J Periodontol. 2001 Nov;72(11):1477-84.

- Oates TW, Robinson M, Gunsolley JC. Surgical therapies for the treatment of gingival recession: a systematic review. Ann Periodontol. 2003 Dec;8(1):303-20. Review.
- 11. Paolantonio M, Dolci M, Esposito P, D'Archivio D, Lisanti L, Di Luccio A, Perinetti G. Subpedicle acellular dermal matrix graft and autogenous connective tissue graft in the treatment of gingival recession: a comparative 1-year study. J Periodontol. 2002 Nov;73(11):1299-307.
- 12. Papageorgakopoulos G, Greenwell H, Hill M, Vidal R, Scheetz JP. Root coverage using acellular dermal matrix and comparing a coronally positioned tunnel to a coronally positioned flap approach. J Periodontol. 2008 Jun;79(6):1022-30.
- Woodyard JG, Greenwell H, Hill M, Drisko C, Iasella JM, Scheetz J. The clinical effect of acellular dermal matrix on gingival thickness and root coverage compared to coronally positioned flap alone. J Periodontol. 2004 Jan;75(1):44-56.
- Orenstein SB, Qiao Y, Kaur M, Klueh U, Kreutzer DL, Novitsky YW. Human monocyte activation by biologic and biodegradable meshes in vitro. Surg Endosc. Epub 2009 Aug 21.
- Han JS, John V, Blanchard SB, Kowolik GJ, Eckert GJ. Changes in gingival dimensions following connective tissue grafts for root coverage: comparison of two procedures. J Periodontol. 2008 Aug;79(8):1346-54.
- Bouchard P, Etienne D, Ouhayoun JP, Ouhayoun JP, Nilvéus R. Subepithelial connective tissue grafts in the treatment of gingival recessions: a comparative study of 2 procedures. J Periodontol. 1994 Oct;65(10):929-36.
- Maurer S, Hayes C, Leone C. Width of keratinized tissue after gingivoplasty of healed subepithelial connective grafts. J Periodontol. 2000 Nov;71(11):1729-36.
- Allen EP. Subpapillary continuous sling suturing method for soft tissue grafting with the tunneling technique. Int J Periodontics Restorative Dent. 2010 Oct;30(5):479-85.



Dr. Allen is founder and director of the Center for Advanced Dental Education in Dallas, Texas, where he teaches surgical technique courses. He has a private periodontics practice in Dallas.

Disclosure: Dr. Allen is a consultant for and receives honoraria from BioHorizons, the distributor of AlloDerm. He also is a consultant and has developed products for Hu-Friedy. He does not receive any royalties from the sale of any products discussed in this article. 19 Allen AL. Use of the supraperiosteal envelope in soft tissue grafting for root coverage. II. clinical results. Int J Periodontics Restorative Dent. 1994 Aug;14(4):302-15. **jCD**

Yeah, it's kinda like that. But totally worth it.

Our members say that AACD Accreditation is a challenge, but it's also a life-changer.

Take the first step toward earning your credential and sign up for the written examination today.



www.aacd.com/firststep



In the past it was thought that soft tissue could not be restored once it was lost and that if it was restored, a periodontal pocket might develop.

Dr. Nordland's View on Why Connective Tissue Grafting for Root Coverage is Still Considered the "Gold Standard"

Just as cosmetic restorative dentistry has undergone significant changes in the past 20 years, so has the specialty of periodontics. Periodontal plastic surgery has become a great friend to cosmetic restorative dentists, with its ability to predictably raise or lower gingival contours to meet the restorative demands to create entirely new framing of smiles. In the past it was thought that soft tissue could not be restored once it was lost and that if it was restored, a periodontal pocket might develop. Root coverage grafting has been mistakenly thought to be painful, unpredictable and unesthetic.

Myths and Realities

Myth

Connective tissue grafts are not predictable.

Reality

Connective tissue grafts are predictable today, and for several reasons. First, because the success of tissue grafting is dependent upon the availability of a blood supply, earlier experiences have led to the belief that tissue grafting is not a predictable procedure. This author believes, however, that they are successful today due to advances in procedures and techniques. In the past, when a surface graft was placed upon the donor bed, 30% of tissue cells were in contact with a vascular supply; thicker grafts increased that to 40%. Later, surface grafts were replaced with subepithe-lial connective tissue grafts, making it possible to "sandwich" the donor tissue into the recipient site, increasing the blood supply to 80%. Now, with the advent of the modified tunnel technique, the graft vascularity is increased to nearly 100%.

In the 1980s, the treatment of gingival recession evolved from mucogingival surgery into periodontal plastic surgery.¹⁻³ A variety of techniques were used to produce root coverage in areas of gingival recession, including placing the graft directly on the denuded root, and utilizing free gingival grafts alone or combined with a coronally positioned flap.^{1,4} Increased success of these grafts was due to the double blood supply resulting from the connective tissue base and the overlying recipient flap.⁵ The donor site remains a closed wound, producing little postoperative discomfort. The modified tunnel technique provides a larger supply of blood vessels surrounding the graft cells, thereby increasing predictability of the connective tissue graft.^{6,7}

The advancement of microsurgery has also contributed to the success of connective tissue grafts with the advent of microsurgical instruments.^{8,9} Microscopic vision and microsuturing techniques allow for non-traumatic wound closure and accelerated healing.¹⁰ The surgical microscope provides increased illumination and visual acuity to perform tissue grafts with superior precision.^{9,10} Microsurgical instruments decrease trauma, pain, healing duration, postoperative morbidity, and visible scarring while increasing predictability and providing superior cosmetic results (Figs 1-4).^{8,10}

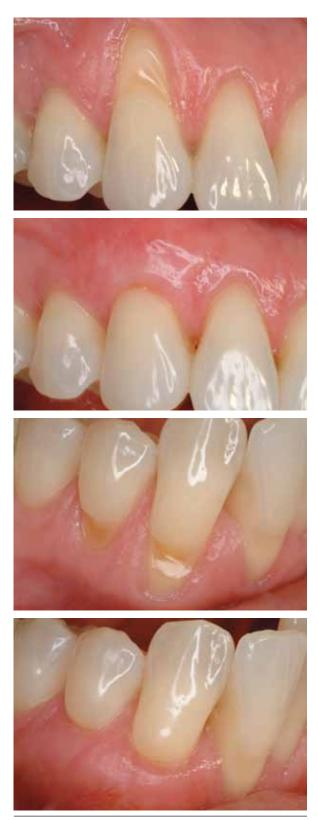

Figures 1-4: Severe recession with root abrasion for teeth #5, #6, #27, and #28 was conservatively treated with connective tissue grafts.

Seattle Study Club presents A UNIVERSITY WITHOUT WALLS



The Seattle Study Club, in conjunction with world-class clinicians Drs. Gerard Chiche, Tyler Lasseigne and Ariel Raigrodski, is offering intensive hands-on courses. These specialized programs led by masters in aesthetic dentistry will not be offered anywhere else.

COURSES AVAILABLE IN 2012

Mastering the Art of Anterior Aesthetics

DR. GERARD CHICHE ASSISTED BY DR. TYLER LASSEIGNE

> March 9-11, 2012 Limited to 18 Participants \$3495

Advanced Provisionals: Part 1

DR. ARIEL RAIGRODSKI

September 14-16, 2012

Limited to 15 Participants **\$2795**

Tuition for these courses include two-and-a-half days of programming (up to 18.5 CE credits available), three breakfasts, two lunches and one dinner event. To view a PDF of the brochure or to register online visit our website at www.seattlestudyclub.com. For more information or to register over the phone, please call the Seattle Study Club.



SEATTLE STUDY CLUB: 425.576.8000 OR EVENTS@SEATTLESTUDYCLUB.COM

....connective tissue grafting for root coverage can help the cosmetic restorative dentist achieve a better and

longer-lasting outcome.

Myth

If roots are covered with grafted tissue, a pocket will result.

Reality

Research in the 1980s showed that new connective tissue attachment to a previously diseased root surface was possible using acid demineralization of the root during the surgical procedure. The goal was to expose collagen of the root, promote new cementum formation, and recreate a functional attachment of collagen fibers back to the root.¹¹ It followed that if new attachment to a root surface was shown to be possible, then incorporation of these concepts could allow for root coverage procedures to cover roots without creating a periodontal pocket.

After that original regeneration research, numerous articles have appeared in the literature detailing techniques to incorporate demineralization with root coverage grafting.^{1-3,12} It has also been shown that gingival grafting tissue regeneration procedures can be used to cover previously carious roots and be as predictable as treatment of intact roots.¹³ Periodontal root coverage should now be considered a viable alternative to Class V restorations for better esthetics, predictability, and longevity.

Myth

Tissue grafting or augmentation is a painful procedure.

Reality

The old free gingival grafts were indeed painful at the donor site, where an open wound exposed nerve endings and severed blood vessels. With today's procedures, connective tissue grafting is not painful. As previously mentioned, microsurgery diminishes postoperative pain and discomfort. Less pain and rapid healing is attributed to the dramatically reduced incision size made with a scalpel less than 1 mm wide.^{4,8,10,13} In the past, a conventionally sized scalpel was used to remove tissue from the roof of the mouth. The healing process was extensive because it healed in from the sides. Now, tissue is harvested from beneath the surface, resulting in a minimally traumatic, closed wound.² Minimizing the wound accelerates healing and reduces pain.^{13,14} Many times surgeons fabricate a palatal stent, similar to a retainer but without wires, to help protect the palatal donor site so that the donor site is not disturbed by the tongue or food.

The author performed a pain study on 100 consecutively treated patients who ranked their pain immediately after multiple tissue grafts. On a scale of one to 10 (one indicating no pain and 10 signifying maximum pain) the average score was 1.8, characterizing the procedure as nearly painless.

Myth

A Class V restoration can be a good treatment option for recession.

Reality

Although cervical lesions are commonly treated using restorative materials, esthetics and durability of the restoration can be problematic. Clinically, it has never been shown that Class V restorations can prevent recession; on the contrary, they might promote bacterial accumulation and exhibit microleakage.

Unfortunately, clinical observations suggest that the bond efficacy to root structure is questionable. Weak adhesion can allow bacteria to undermine the restoration. Unabated bacterial colonization can lead to root caries, halitosis, and cervical sensitivity. Often, retentive grooves and undercuts are made that require preparing the tooth, thereby making the procedure invasive and irreversible.

Numerous laboratory studies have reported that the initial bond of resin to dentin degrades substantially over time.¹⁵⁻¹⁹ Even with the most effective adhesives, bonding of resin-based restorations in the cervical area can be compromised by sclerotic dentin, which is commonly present and less receptive to bonding than normal dentin.²⁰ Paolantonio has shown that Class V restorative materials can have a negative effect on the bacterial flora, causing a shift in flora toward gram negative anerobes.²¹

Some investigators working with dentinal bond strengths suggest that a periodontist should be consulted before placement of restorative materials on the roots, to assess the potential for future use of gingival grafts for root coverage (Figs 5-7).²²

After root surface caries is removed, the exposed root presents with a similar clinical challenge to noncarious root surfaces for root coverage grafting and the treatment is equally predictable.¹⁴ Modern gingival augmentation techniques can offer predictability in root coverage, regeneration of attachment, and esthetics.²

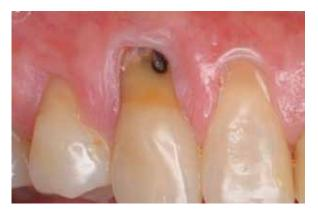

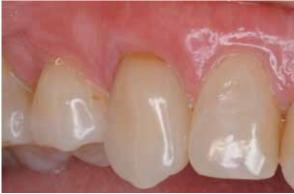

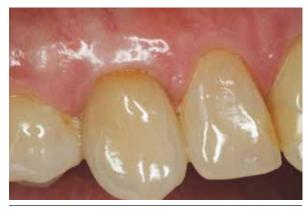

Figures 5-7: This patient presented with deep recession and root caries. Postoperative images show six-week and three-year results.

Successful root coverage grafting has been well documented.^{23,24} According to Winter and Allen,²⁵ restorations of cervical lesions should be avoided, thus circumventing the dilemma of restoring the pathologic dentin. Periodontal root coverage procedures are the preferred method of treatment because of the high predictability for complete root coverage. The outcome of current procedures using a connective tissue graft or an acellular dermal matrix graft is highly esthetic and the surgical site is often undetectable.²⁵

The need for, and usefulness of, root surface restorations is minimal because current alternatives are available not only to restore the lost gingivae but also to protect the root from sensitivity and caries while providing a natural-looking esthetic result. Because root coverage grafting has proven to be predictable, the benefits of replacing the missing tissue with gingivae should be considered a treatment option when recession exists. Along with soft tissue root coverage, cervical sensitivity, exposure for risk of root caries, esthetics, and longevity are associated with soft tissue grafting. In this author's experience, once a protective band of attached keratinized tissue is created, future recession or breakdown should be eliminated or greatly reduced (Figs 8 & 9).

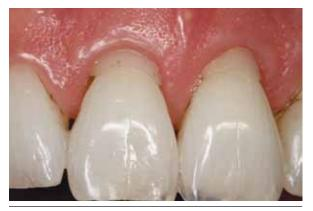

Figure 8: Preoperative view shows dark, undermined Class V restorations.

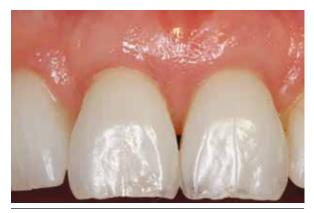

Figure 9: Postoperative view shows healing once composite was removed and connective tissue grafts were placed.

Conclusion

The use of connective tissue grafting for root coverage is considered the "gold standard." Allogenic tissues could be considered as a second option when palatal tissue is unavailable or when a patient has a problem with hemostasis. Connective tissue grafts are predictable, essentially painless, can create new attachment to a previously diseased root surface, and can be considered an alternative to Class V restorations. Dentists should consider root coverage procedures even when the root surface is carious. Because root coverage is predictable, virtually painless, and creates an ideal framing of the smile (Figs 10 & 11), connective tissue grafting for root coverage can help the cosmetic restorative dentist achieve a better and longer-lasting outcome.

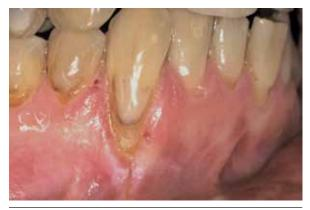

Figure 10: Tooth #27 had a failing composite root filling, 7 mm of root exposure, and another 4-mm cleft, for a total of 11 mm of recession.

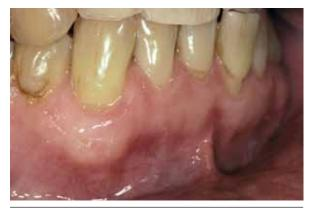

Figure 11: Following removal of the old restoration, a connective tissue graft was performed, providing coverage and protection without a deep pocket.

References

- Miller PD Jr. Using periodontal plastic surgery techniques. J Am Dent Assoc. 1990 Oct;121(4):485-8.
- Nordland WP. Periodontal plastic surgery: esthetic gingival regeneration. J Calif Dent Assoc. 1989;17(11):29-32.
- 3. Nordland WP. The role of periodontal plastic microsurgery in oral facial esthetics. J Calif Dent Assoc. 2002;30(11):831-7.
- Nordland WP, Sandhu HS. Microsurgical technique for augmentation of the papilla: three case reports. Int J Periodontics Restorative Dent. 2008;28:543-9.
- Langer B, Langer L. Subepithelial connective tissue graft technique for root coverage. J Periodontal. 1985 Dec;56(12):715-20.
- Tözüm TF, Dini FM. Treatment of adjacent gingival recessions with subepithelial connective tissue grafts and the modified tunnel technique. Quintessence Int. 2003 Jan;34(1):7-13.
- Allen AL. Use of the supraperiosteal envelope in soft tissue grafting for root coverage. II. clinical results. Int J Periodontics Restorative Dent. 1994;14:303-15.
- Hegde R, Sumanth S, Padhye A. Microscope-enhanced periodontal therapy: a review and report of four cases. J Contemp Dent Pract. 2009 Sep 1;10(5): E088-96.
- Belcher MJ. A Perspective on periodontal microsurgery. Int J Periodontics Restorative Dent. 2001;21(2):191-6.
- Tibbetts LS, Shanelec D. Periodontal microsurgery. Dent Clin North Am. 1998 Apr;42(2):339-59.
- Cole RT, Crigger M, Bogle G, Egelberg J, Selvig KA. Connective tissue regeneration to periodontally diseased teeth: a histological study. J Peridontal Res. 1980; 15(1):1-9.
- 12. Miller PD Jr. Root coverage using a free soft tissue autograft following citric acid application. part 1: technique. Int J Periodontics Restorative Dent. 1982;2(1):65-70.
- 13. Schmidt R, Boudro M. The dental microscope. Medford (OR): S&B Publishing; 2011. p. 41-64.
- Goldstein M, Nasatzky E, Goultschin J, Boyan BD, Schwartz Z. Coverage of previously carious roots is as predictable a procedure as coverage of intact roots. J Periodontol. 2002;73:1419-26.
- Armstrong SR, Vargas MA, Fang Q, Laffoon JE. Microtensile bond strength of a total-etch 3-step, total-etch 2-step, self-etch 2-step, and a self-etch 1-step dentin bonding system through 15-month water storage. J Adhes Dent. 2003;5:47-56.

CUSTOM DENTAL BROCHURES AT YOUR FINGERTIPS!



With the AACD Print Shop, you can add your logo and contact info to brochures on whitening, veneers, and much more. Show your patients the important services you provide and increase your case acceptance!

Visit **www.aacd.com/printshop** and personalize materials for your practice now!



Also Available: Custom Stationery, Accreditation Photo and Criteria Guides!



- 16. Frankenberger R, Strobel WO, Lohbauer U, Krämer N, Petschelt A. The effect of six years of water storage on resin composite bonding to human dentin. J Biomed Mater Res. Part B: Appl Biomater. 2004;69:25-32.
- 17. DeMunck J, Shirai K, Yoshida Y, Inoue S, Van Landuyt K, Lambrechts P, Suzuki K, Shintani H, Van Meerbeek B. Effect of water storage on the bonding effectiveness of 6 adhesives to class I cavity dentin. Oper Dent. 2006;31:456-65.
- Osorio R, Pisani-Proenca J, Erhardt MC, Osorio E, Aguilera FS, Tay FR, Toledano M. Resistance of ten contemporary adhesives to resin-dentine bond degradation. J Dent 2008;36:163-9.
- 19. Hashimoto M, Fujita S, Nagano F, Ohno H, Endo K. Ten-years degradation of resin-dentin bonds. Eur J Oral Sci. 2010;118:404-10.
- 20. Kwong SM, Cheung GS, Kei LH, Itthagarun A, Smales RJ, Tay FR. Micro-tensile bond strengths to sclerotic dentin using a self-etching and total-etching technique. Dent Mater. 2002;18:359-69.
- Paolantonio M, D'Ercole S, Perinetti G, Tripodi D, Catamo G, Serra E, Bruè C, Piccolomini R. Clinical and microbiological effects of different restorative materials on the periodontal tissues adjacent to subgingival class V restorations. J Clin Periodontol. 2004;31:200-7.
- 22. Pashley DH, Tay FR, Haywood VB, Collins MA, Drisko CL. Dentin hypersensitivity: consensus-based recommendations for the diagnosis and management of dentin hypersensitivity. Inside Dent. 2008;4(9):1-5.
- 23. Harris RJ. A comparative study of root coverage obtained with an acellular dermal matrix versus a connective tissue graft: results of 107 recession defects in 50 consecutively treated patients. Int J Periodontics Restorative Dent. 2000;20:51-9.
- 24. Hirsch A, Goldstein M, Goultschin J, Boyan BD, Schwartz Z. A 2-year follow-up of root coverage using sub-pedicle acellular dermal matrix allograft and subepithelial connective tissue autografts. J Periodontol. 2005;76:1323-8.
- 25. Allen EP, Winter RR. Interdisciplinary treatment of cervical lesions. Compend Cont Educ Dent. 2011 Nov/Dec;32(5):16-20. **jCD**



Dr. Nordland is an assistant professor of periodontics at Loma Linda University School of Dentistry in Loma Linda, California. He maintains a private practice limited to oral plastic microsurgery in La Jolla, California and teaches hands-on surgical technique courses at the Newport Coast Oral Facial Institute in Newport Beach, California.

Disclosure: The author did not report any disclosures.

Restored after tripping in class. At her debut, it will still be dazzling.

She'd been dancing since she was a little girl. They said she was good enough to go pro.

Her mom sewed her costumes. Her brother gave her rides to rehearsal. Her instructors pushed and praised her.

She'd trained through it all, be it broken shoes or broken toes. Then she tripped during warm-ups. And while it's hard to smile with a broken tooth, it's even harder to dance with a broken heart.

Suddenly, it was her dentist's turn to help support her dream.

To restore her smile and her confidence, he chose Filtek[™] Supreme Ultra Universal Restorative, so that years from now, when she receives her bouquet and standing ovation, it will still be beautiful. Then he can also take a bow.

Restore a smile. Change a life.

www.EveryoneHasAShade.com



Share your Filtek story and get a FREE REFILL (Up to a \$116 value) www.EveryoneHasAShade.com

Filtek[™] Supreme Ultra

Ultra Universal Restorative



SPF(



Dr. Holtzclaw is co-editor-in-chief of the Journal of Implant & Advanced Clinical Dentistry. He owns a private practice in Austin, Texas. Disclosure: The author did not report any disclosures.



Dr. Lee is a clinical professor at the University of Pennsylvania School of Dental Medicine. He has a practice in Bryn Mawr, Pennsylvania. Disclosure: The author did report any disclosures relevant to the content of this article.



Dr. Rosenlicht teaches live surgical and didactic programs at his office and teaching center, the Connecticut Dental Implant Institute, in

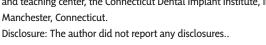

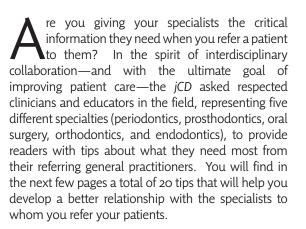

20

TIPS

D005 N

 \mathcal{M}^{2}

Specalist

Need From

When You Refer, What

Dr. Sarver is an adjunct professor at the University of North Carolina Department of Orthodontics in Chapel Hill, North Carolina; and at the University of Alabama Department of Orthodontics in Birmingham, Alabama. He practices in Vestavia, Alabama. Disclosure: The author did not report any disclosures.



Dr. West is an affiliate associate professor at the University of Washington and a clinical faculty member at Boston University's Henry M. Goldman School of Dentistry. Disclosure: The author did not report any disclosures relevant to the content of this article.

Tips from a Periodontist

by Dan Holtzclaw, DDS, MS

Periodontics has a very intimate relationship with restorative dentistry. In many cases, one cannot function properly without the other. Communication is one of the most critical factors in the dentist-periodontist referral process. Although time-consuming and sometimes cumbersome, open lines of communication are one of the most important facets of my practice. All too often, the communication I receive from referring dentists is a simple one-sentence explanation of what they want. The tips below will help to improve communication with your periodontist and thereby help to improve patient outcomes.



Consider communicating to your periodontist by sending them a letter that fully explains your treatment plan. All too often, the communication I receive from referring dentists is a simple onesentence statement of what they want. For example, a letter may simply say, "Evaluate maxillary anterior teeth" or "Crown lengthen #19." While this does provide some very basic information, it leaves much to be desired and often results in the periodontist needing to assume certain things the referring provider wants. A detailed letter explaining your plan will provide a much higher level of communication and better explain your desires. Provide as much detail

Do not become complacent—once the communication lines have been established, keep them open!

as you can, otherwise you may end up with a completely different result from what you envision. Whether it is by letter, e-mail, fax, or phone, communicate!

2. Send us images! Most of you take images of your patient; please share them with your referring specialist. It will help us envision where you are and where you want to be. E-mails also provide the ability to send attachments such as photographs and diagrams. Most cosmetic dentists have computer programs that manipulate photos to show a patient prospective "before and after" images for certain treatments. Both clinical and simulated images are helpful. It is simple, effective, and visual...a great combination.

3 If at all possible, have a face-to-face meeting. This type of communication is very effective in that dentist and specialist can share ideas, evaluate radiographs together, handle models, etc. In terms of sheer effectiveness, this is probably the best manner of communication. However, meeting face to face is often difficult in light of the busy schedules most providers maintain. Try to make time.

Avoid failures. Periodontists and restorative dentists have an intimate relationship. In many cases, we cannot function without each other. A fixed partial denture placed on teeth with moderate to severe periodontal disease is often doomed to fail. Communicating with your periodontist could avoid this. No matter which form of communication you settle upon, the important thing is to not allow the communication process to break down. Do not become complacent—once the communication lines have been established, keep them open!

Editor's Note: For more detailed information about communicating with your periodontist, see Dr. Holtzclaw's article, "Periodontal Referral Tips for Cosmetic Dentists," on page 90.

See Page 90

Periodontal Referral Tips Full Article

Cosmetic Dentistry Never Looked So Good!



Dear Doctor features articles endorsed by the



American Academy of Cosmetic Dentistry[®] BUSINESS PARTNER

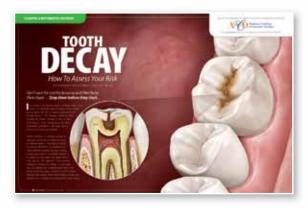



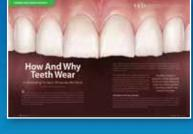



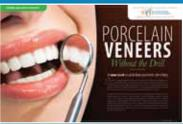

Promote Your Practice While Educating Patients.

The American Academy of Cosmetic Dentistry (AACD) has partnered with *Dear Doctor – Dentistry & Oral Health* magazine to provide the very best in patient education. Now your practice can impress and educate patients while they are in your treatment room, reception area or at home with easy-to-understand articles, illustrations and answers to questions from real-world patients. But best of all, the magazines will feature your image on the cover immediately followed by full-page ads showcasing your practice.

Call (866) 799-5014 today to receive *Dear Doctor* magazine in your office!



Learn more at www.DearDoctor.com/aacd

Tips from a Prosthodontist

by Ernesto A. Lee, DMD, DCD

study conducted by the American College of Prosthodontists¹ Arevealed that only 9% of the general dentists surveyed referred to prosthodontists, compared to 69% that refer to oral surgeons, 63% to endodontists, 44% to periodontists, and 26% to orthodontists. The primary reason for not referring patients to prosthodontists was that 70% of general dentists said that they do the work themselves. There are certain cases however, that are better managed when referred to a prosthodontist. Although referrals often are made on the basis of case complexity, additional consideration should be given to factors such as patient expectations, potential liability, and the efficiency of delivering prosthodontic therapy within a general practice model.

Specialists are the general dentist's partners in the delivery of interdisciplinary care, and prosthodontists are no exception. Following are considerations to help optimize prosthodontic referrals.

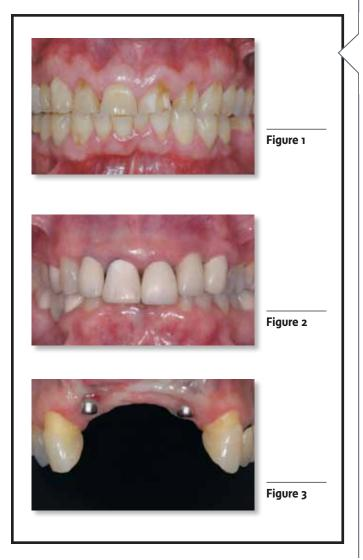

Specialists are the general dentist's partners in the delivery of interdisciplinary care, and prosthodontists are no exception.

 ${\tt L}_{ullet}$ Do not attempt to take additional diagnostic records for the sake of the referral. The reality is that most specialists have their own standards when it comes to diagnostic records, and mutual emphasis should be made to avoid redundant procedures and charges to the patient.

 ${f 2}_{ullet}$ Patient education is perhaps the most important contribution to the referral process. By making sure the patient understands the reasons why they are being referred, you will become their advocate. Invest some time in explaining the scope and potential costs associated with prosthodontic therapy. Even if patients opt not to pursue it, you will still be perceived as a knowledgeable and caring practitioner.

5 Treat the types of cases that are within your level of comfort. Although the dental laboratory may assist in navigating through a difficult situation, by law (at least in the U.S.), technicians follow instructions from the dentist, therefore making you solely responsible for the outcome. Patients exhibiting certain risk factors are best referred to a prosthodontist. These risk factors include parafunctional habits (Fig 1), occlusal disharmonies, inadequate vertical dimension (Fig 2), complex implant reconstructions (Fig 3), and patients with high esthetic demands. Your referral is based on your scope of practice, and is not a reflection of knowledge or technical ability. If a prosthodontist makes you feel otherwise, then refer elsewhere.

Referrals should be made as soon as possible. However (except for emergency procedures), treatment should not begin until a prosthodontic treatment plan has been developed. Cotreatment arrangements can then be made; this may avoid saving teeth subsequently deemed nonrestorable, or the premature extraction of teeth that could be utilized to support an interim prosthesis. Situations where the patient is referred with temporary restorations following completion of crowns or bridges should be avoided.

Reference

1. Prosthodontics.org [Internet]. A study of the attitudes of general dentists toward prosthodontists. Available from http://www. prosthodontics.org/pdf/study.pdf.



foundation for optimal esthetics

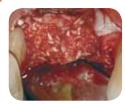

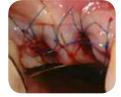

MinerOss particulate Mem-Lok membrane placed in extraction sutured in place over MinerOss.

Case courtesy of Lewis C. Cummings, DDS

2 year post-op study indicates excellent bone regeneration for BioHorizons implants.

Biologic Solutions

BioHorizons comprehensive Biologic product portfolio offers a wide range of evidence-based regeneration options to ensure ideal site development. Delivering optimal esthetics and successful implant placement is the goal of our proven hard and soft tissue products.

socket.



- MinerOss[®] blend of mineralized allograft cancellous and cortical chips that provide an osteoconductive scaffold for bone regeneration
- Mem-Lok[®] resorbable collagen membrane that is cell occlusive and slowly resorbing to promote clot maintenance and bone formation



• AlloDerm[®] – regenerative tissue matrix for use as an effective alternative to palatal tissue for soft tissue augmentation*

For more information, contact BioHorizons Customer Care: 1.888.246.8338 or shop online at www.biohorizons.com

*Histologic Evaluation of Autogenous Connective Tissue and Acellular Dermal Matrix Grafts in Humans. Cummings LC, Kaldahl WB, Allen EP. J Periodontol 2005;76(2):178-186. MinerOss® is manufactured by Osteotech, Inc. Mem-Lok® manufactured by Collagen Matrix, Inc. LifeCell™ and AlloDerm® are registered trademarks of LifeCell Corporation. Person depicted is a model and used only for illustrative purposes. SPMP09066 REV C MAY 2010



Tips from an Oral Surgeon

by Joel L. Rosenlicht, DMD

The following tips highlight ways in which your can aid the oral surgeon, there are many sending x-rays, referral notes, and the patient's health history). The following tips highlight ways in which you can aid the oral surgeon(s) to whom you refer your patients.

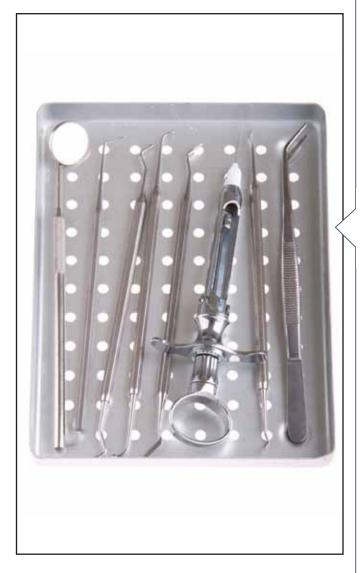

1. Recognize that, many times, having an abundance of tissue is advantageous and once the soft tissue has healed, manipulating the tissue to maximize esthetics can enhance the final restoration. Discuss with the surgeon in advance the exact procedure that is going to be done in conjunction with either soft tissue augmentation at the time or separate from implant placement so that maximum

Discuss with patients all their options prior to the removal of their teeth.

healing and augmentation of the soft tissue can take place. This should be followed by the development of the site with either an ovate pontic, or the reduction of soft tissue with burs or lasers to form the central portion of the emerging crown.

2[•] Teeth often are removed by a variety of practitioners and the future plan for the restoration may or may not be discussed. Discuss with patients all their options prior to the removal of their teeth. If a final decision cannot be made at that time, consider socket grafting so that options in the future can be preserved. By maintaining the established ridge, either a fixed conventional prosthesis and/or implants can be placed into that site. Socket grafting, also known as ridge preservation, involves placing bone graft material into the socket immediately following tooth extraction. Healing will remodel the graft over time to maintain the maximum amount of both hard and soft tissue in these situations.

3• Discuss, when impacted teeth such as canines, bicuspids, or even second molars need to be exposed for orthodontic traction for proper position, whether "Wilckodontics" (selectively performing monocortical corticotomies adjacent to teeth in conjunction with full orthodontic treatment) is a possibility. This could be done in conjunction with the exposure of the crowns of those teeth, as it does sometimes appear to significantly facilitate the movement in these very challenging orthodontic cases.

Congenitally missing teeth often have overlying deciduous teeth. This appears to be beneficial for the patient in order to maintain space and develop a good occlusion. The potential for ankylosis or the migration over submerged deciduous teeth needs to be considered. If any deciduous teeth appear to be submergent or ankylosed in bone, they must be removed at the earliest possible opportunity.

Tidbit

Many times, having an abundance of tissue is advantageous.

Tips from an Orthodontist

Communicate with the orthodontist your new approach to space allotment.

by David M. Sarver, DMD, MS

ow many times have you stopped in the middle of a procedure, slapped your forehead, and wondered, "Why am I doing it this way?" Usually it is because we were taught that way, or it is the way everyone does it, or the way we have always done it.

This case addresses the orthodontic preparation of the patient with an undersized or peg-shaped maxillary lateral incisor. For many years, when placing my orthodontic appliances, I would place a bracket on the undersized lateral, and used active coil springs to position the tooth between the canine and central (**Fig 1**), going back and forth as my dental colleague instructed me, "I need it 1/4 mm to the mesial." This often was followed at the next visit by the directive, "No, now 1/8 mm back to the distal!" It was very frustrating.

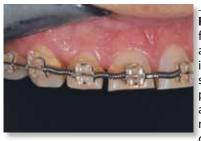

Figure 1: In preparation for the restoration of an undersized lateral incisor, or to make space for emergence profile in cases of attrition, needed space may be orthodontically created.

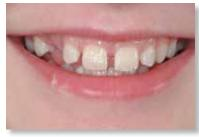

Figure 2a: The patient had excellent incisor display, transverse smile dimension, and consonant smile arc.

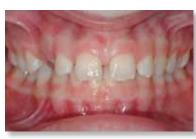

Figure 2b: She had a deep bite with a midline diastema and small maxillary lateral incisors.

L• Do not bother with the lateral until ample space has been prepared around it; then have the lateral temporarily restored to ideal dimensions—the size and shape desired for the final restoration. The orthodontist simply places the lateral bracket as he or she would for any lateral incisor. This way, ideal placement is relatively straightforward and much more accurate, theoretically delivering to the dentist a tooth in an ideal restorative position.

In my assessment of the functional and esthetic goals of treatment for this case I noted that the smile arc was consonant¹ and incisor display excellent **(Fig 2a)**. The teeth were generally spaced **(Fig 2b)**, with incomplete passive eruption²⁻⁵ on the lateral incisors and the canines unerupted.

Communicate with the orthodontist your new approach to space allotment. If possible, the undersized tooth should be temporized to ideal dimension before orthodontic appliances are even placed

2. I recommend simple composite bonding material, which is easily manipulated and modifiable during treatment, and a relatively good material on which to adhere an orthodontic bracket.

Encourage the orthodontist to keep a periodontal probe in the office (the orthodontist may actually have a diode laser in the office for use in these types of cases).⁶⁷

After initial orthodontic alignment, extra space was created on the mesial and distal aspects of the lateral, and the lateral intruded to attain better vertical gingival relations **(Fig 3)**. I recommend that the orthodontist create more room than needed so the temporary can be made to ideal dimension.

The lateral incisor bracket was removed so that excess gingival tissue could be removed with a diode laser so the height-to-width ratio could be visualized **(Fig 4)**.

5 The lateral was then temporized to ideal size and contour (**Fig 5**) and the lateral bracket was placed in order to finalize tooth position and close the remaining space (**Fig 6**). Orthodontic treatment was finished and the provisional restorations were replaced with the final, more esthetic restorations and a beautiful smile (**Figs 7a-7c**).

4 Ideally, you should be sure to see the patient for final approval before orthodontic appliances are removed.

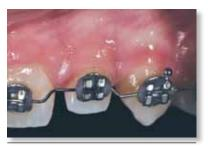

Figure 3: The laterals were intruded orthodontically and extra space was created for ideal tooth dimension for the temporary restoration.

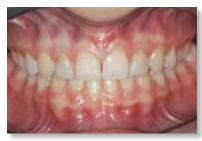

Figure 7a: Final occlusal and restorative result.

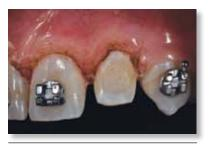

Figure 4: The bracket was removed and a diode laser used to remove excess gingival tissue.

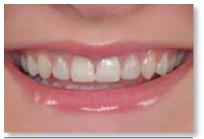

Figure 7b: Final smile.

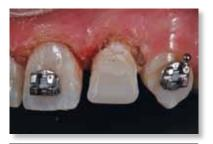

Figure 5: The lateral was bonded to the appropriate dimension.

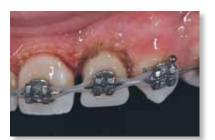

Figure 6: The bracket was placed to ideal position and closure of the remaining space was begun.



Figure 7c: Final full-face smile.

References

- Sarver DM. The smile arc—the importance of incisor position in the dynamic smile. Am J Orthod Dentofac Orthoped. 2001;120:98-111.
- Dolt AH, Robbins JW. Altered passive eruption: an etiology of short clinical crowns. Quintessence Int. 1997;28:363-72.
- 3. Evian CI, Cutler SA, Rosenberg ES, Shah RK. J Am Dent Assoc. 1993 Oct;124:107-10.
- Amsterdam MA. Form and function of the masticatory system. Philadelphia: University of Pennsylvania; 1991.
- Coslet JG, Vanarsdall R, Weisgold A. Diagnosis and classification of delayed passive eruption of the dentogingival junction in the adult. Alpha Omegan. 1977 Dec;70(3):24-8.
- Sarver DM. Principles of cosmetic dentistry in orthodontics: part 1. shape and proportionality of anterior teeth. Am J Dentofac Orthop. 2004 Dec;126:749-53.
- Sarver DM, Yanosky MR. Principles of cosmetic dentistry in orthodontics: part 2. soft tissue laser technology and cosmetic gingival contouring. Am J Dentofac Orthop. 2005 Jan;127:85-90.

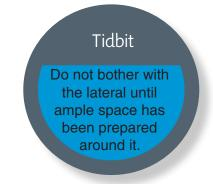

Our <u>Average</u> Approval is over \$12,000!

Let's talk. :-)



Visit springstoneplan.com Call 800-630-1663



Tips from an Endodontist

by John D. West, DDS, MSD

The most favorable interdisciplinary dental outcomes often occur when a trusted team treatment plans together in order to solve complex challenges. This "what do you do with this?" exchange enables the dentist to deliver responsible and successful treatment options. Collaborative dentistry requires impartiality, planning, and proper sequencing while presenting the patient with the optimal and alternative treatment plans. Remember, while there is only one diagnosis, there may be several treatment plans. The tips below will get you started in the right direction with your endodontist, patient, and team when the next challenging endodontic patient presents in your practice.

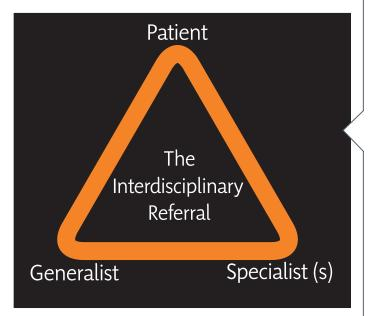

L• Trust and responsibility are critical. The patient has granted trust to the restorative dentist. In the referral to the endodontist, the dentist must accept responsibility for a successful referral and must recognize the profound nature of that transfer of patient trust to the endodontist. The dentist must inform the endodontist about the patient's "dental IQ" and dental values so that the endodontist can purposefully affirm and support the treatment plan.^{1,2}

2• Equality and confidence are vital. The referring dentist must not be fearful of exposing treatment inadequacies to the endodontist. Do not be afraid that the endodontist might believe they have more knowledge in a particular discipline. Remember, the endodontist knows a great deal about a very specific subject. The general dentist is the treatment "quarterback" and understands the big picture.³⁴

3. Teamwork and leadership are key. The general dentist knows the patient best and is responsible for teaching the endodontist² the preferred treatment sequence, expectations, and outcomes. Remember, while there is only one diagnosis, there may be several treatment plans.

None of these responsibilities can nor should be delegated. Sit down with your endodontist, share your practice philosophy, and learn how he or she can support your purpose. Have a two-way conversation before the referral process ever happens and learn what each of you needs and wants in order to produce a successful referral for patient, dentist, and endodontist.⁵

Determine whether endodontics or implants are more appropriate. Any endodontically diseased tooth can and should be saved if the root canal system can be sealed either nonsurgically or surgically, if the tooth is periodontally sound or can be made so⁵ and the tooth is restorable (i.e., 4 mm of 1-mm thick ferrule from height of bone to height of ferrule), and if doing so does not compromise dental esthetics. This is an objective and measureable treatment plan thought process. The best way to decide how to advise the patient about their choice is to think, "What would I do if it were me?" No one member of the interdisciplinary team should make a unilateral decision about endodontics versus implants unless the best interests of the patient are carefully evaluated by all relevant dental disciplines.⁶⁴⁸

References

- West JD, O'Connor RV, Cook DH. The interdisciplinary referral. Dent Today. 2002 Jun;21(11):98-105.
- Wilde JA. Create a bond of trust in only two minutes. Dent Econ. 1995 Jul;85(7):54, 56, 58-60.
- O'Connor RV. The exciting world of interdisciplinary dentistry. Int J Periodontics Restorative Dent. 2000 Aug;20(4):334-5.
- De St. Georges JM. The art of effective referrals. J Calif Dent Assoc. 1992 Mar;20(3)65-8.
- Silverson J. Keys to success with referral sources and patients: practice building through human relations. Cambridge (MA): American Association of Endodontists; 1993.
- West JD. Nonsurgical versus surgical endodontic retreatment: how do I choose? Dent Today. 2007 Apr;26(4):74, 76, 78-81.
- West JD. Endodontic predictability—restore or remove: how do I choose? In: M Cohen, editor. Interdisciplinary treatment planning: principles, design, implementation. Hanover Park (IL): Quintessence; 2008. p. 123-64.
- West JD. Endodontic failure in the esthetic zone: interdisciplinary decision making. In: Cohen M, editor. Interdisciplinary treatment planning. volume II: comprehensive case studies. Hanover Park (IL): Quintessence; 2011. p. 233-48. jCD

TIPS FOR COSMETIC DENTISTS WHEN REFERRING TO A PERIODONTIST

Communication is Key

Tidbit

Open lines of communication are among the most important facets of my practice. by Dan Holtzclaw, DDS, MS

s a specialist in the field of periodontics, I communicate Awith other dentists on a daily basis. For every patient I see, whether it is a simple exam or the most complex surgery, I generate a communication letter to the referring provider. Frankly, this is one of the most time-consuming aspects of my practice (as it is for many other periodontists I know). Not only are we generating notes in the patient's chart, but we are also generating a communication letter: double the work, double the effort, double the time. Although time-consuming and cumbersome, open lines of communication are among the most important facets of my practice. In fact, communication is recognized as one of the most crucial factors influencing the periodontal referral process. A study recently published in the Journal of Periodontology¹ ranked the importance of various factors in the periodontal referral process according to both periodontists and general practitioners. While the results of the study found that each group had different opinions as to what the most important factors were, both groups ranked quality communication in the top three critical factors of the general practitioner-periodontist referral process.

Periodontics is closely interrelated with restorative dentistry. In many cases, one cannot function properly without the other. A fixed partial denture placed on teeth with moderate to severe periodontal disease is often doomed to failure, just as a house built upon a poor foundation is going to crumble. While this seems fairly self-explanatory, one of the situations I see most frequently in cosmetic dentistry is veneers being placed on teeth that should have had crown lengthening prior to restorative treatment. Often, the patient has spent tens of thousands of dollars on a matching set of porcelain restorations, only to have them chronically irritate the gingivae. In addition to causing perpetually red, bleeding, and puffy gums, these restorations commonly are too short and out of proportion. Situations like this can be avoided by improved communication between the cosmetic dentist and the periodontist. Once you have established a relationship with your periodontist, you will mutually discover the most effective form of communication that works best for both of you.

The Critical Nature of Communication

A cosmetic dentist is essentially acting as a specialist with a practice scope limited to cosmetic restorations. As such, consider communicating to the dentists to whom you refer by sending them a letter fully explaining your plan. All too often, referring dentists send me a simple one-sentence explanation of what they want. For example, a letter may only say, "Evaluate maxillary anterior teeth" or "Crown lengthen #19." While this does provide some very basic information, it leaves much to be desired. A detailed letter explaining your plan will serve much better to explain your goals and the patient's desires. For example, instead of writing "Evaluate maxillary anterior teeth," something like the following would be far more helpful: "I plan to place porcelain veneers on teeth ##5-12. Please evaluate maxillary anterior to see if crown lengthening is needed prior to restoration placement. If so, please let me know how much additional tooth will be exposed following surgery." The more detail, the better. I was a general dentist for many years prior to becoming a periodontist, so I approach all of my patients from a general dentist's point of view. Unfortunately, many periodontists go straight from dental school to periodontal training and have never actually practiced "real world" restorative dentistry. If you do not provide detailed instructions to such providers, they may approach the case from a periodontal point of view rather than a restorative point of view. If this happens, and you have poor communication with one another, your end goals may be completely different.

- If you feel that a letter may not adequately express your needs, a phone call can also be a great way to communicate to your periodontist. This method of communication allows for a quick back-and-forth that may result in an exchange of ideas not achievable with a letter. Phone calls are fast and easy, and the simple act of speaking to one another adds a personal touch to the communication. The only problem with phone calls is that you can often end up playing "phone tag," without being able to reach one another in a timely manner.
- E-mail is another excellent means of communication. More and more, I am finding this to be the most efficient way to communicate with a referring provider. Like phone calls, e-mails are quick and easy, but, because they can be read anytime, e-mails eliminate the "phone tag" problem of not being able to reach one another. E-mails also enable you to send attachments such as photographs and diagrams. Most cosmetic dentists have computer programs that manipulate images to show a patient the prospective "before and after" results for certain treatments. Why not include these images in the communication to your referring provider? You use these images to help your patients to accept treatment; use them to help communicate your vision to the periodontist as well.

- Finally, another way in which some providers communicate is by having a face-to-face meeting. Dentists and periodontists can share ideas, evaluate radiographs together, handle models, etc. This is probably the most effective manner of communication, but it is also likely the most difficult to achieve, owing to both parties' busy schedules.
- Once you have established a relationship with your periodontist, you will mutually discover the most effective form of communication that works best for both of you. Sometimes it may be a combination of everything mentioned above. No matter which method you choose, the important thing to remember is to not allow the communication process to break down. Over time, one can sometimes become complacent and fall into a rut. Do not allow this to happen—keep the lines of communication open!

Reference

 Park C, Thomas M, Branscum A, Harrison E, Al-Sabbagh M. Factors influencing the periodontal referral process. J Periodontol. 2011;82(9):1288-94. jCD



Dr. Holtzclaw is co-editor-in-chief of the Journal of Implant & Advanced Clinical Dentistry. He owns a private practice in Austin, Texas. Disclosure: The author did not report any disclosures.

91

Cheating Natural Beauty

Increasingly, all-porcelain margins have been advocated to help alleviate the potential problems of margin exposure and periodontal tissue biocompatibility.

with Zirconia Restorations A Technical Approach to Esthetic Excellence

Sang K. Jun, CDT Norm Rosene, DDS lun/Rosene

Abstract

In their quest for perfection, dentists seek stronger, longer-lasting, and more esthetic materials. While porcelain-fused-to-metal (PFM) has been the "go-to" material for years, dentists are finding the characteristics of high-strength, all-ceramic materials more suitable for durable and esthetic restorations. All materials have advantages and drawbacks, including all-ceramic zirconia, which is growing in popularity. While addressing the characteristics of zirconia, the porcelain layering technique, and the role of thermal diffusivity when fabricating zirconia restorations, this article also discusses the ceramist's ability to achieve exceptional esthetics with zirconia restorations by understanding and controlling varying levels of optical properties to meet multifarious demands.



Figure 1: Fabrication of the customized zirconia abutment.

Introduction

When fabricating a restoration, whether it be anterior or posterior, strength and esthetics are two primary considerations. To satisfy both, many dentists have relied on porcelain-fused-to-metal (PFM) as their material of choice. However, it has proven difficult to fabricate long-term esthetic restorations utilizing PFM because they often lose their esthetic appearance with time, and covering the dark-colored metal coping proves challenging. Generally placed with subgingival margins, PFM restorations may contribute to recession of gingival tissues. The resulting exposure of the crown margin(s) often compromises the esthetics of the restoration.¹ Increasingly, all-porcelain margins have been advocated to help alleviate the potential problems of margin exposure and periodontal tissue biocompatibility.2

The quest for a durable material that transmits and refracts light like a natural tooth has led to various developments in restorative materials for esthetic restorative dentistry, including all-ceramic restorations.³ Most dentists would agree that all-ceramic restorations provide the most esthetically pleasing results. However, the propensity for fracture and chipping in past and current materials has caused dentists to seek even stronger, more dependable yet still esthetically pleasing all-ceramic materials.¹ As an alternative, zirconia-based all-ceramic restorations with layered porcelain are becoming more widely used. Although approved for single crowns, fixed partial dentures, and implant abutments, zirconia too has proven to have some disadvantages.⁴

As a fairly new material compared to others on the market, there has been insufficient research and therefore a lack of education and understanding regarding its scientific properties, causing a number of failures along the way.⁵ In a study by White and McLaren, zirconia was found to exhibit thermal diffusivity, heating faster and hotter and holding heat longer than other substructures.^{6,7} Because zirconia heats at a different rate than porcelain, the layered porcelain may not bond properly to the zirconia coping. As a result, there is a greater chance of separation and, consequently, chipping and fractures of the porcelain veneer overlay.⁴ White and McLaren demonstrated that during the porcelain firing cycle, utilizing a slower heating rate (41°C/minute) and then a slow-cool thermal cycle post firing minimized the residual stress at the porcelain/zirconia interface.67 This firing protocol decreased the risk of failure to less than 6% for the porcelain overlay, and less than 1% for the zirconia core.7 However, researchers and laboratory technicians are still conducting studies to determine the best way to prepare zirconia-based restorations, as the incidence of chipping and fracture is believed to result from the preparation method, not the material.⁴

Esthetically speaking, due to the nearly white color of zirconia, layering porcelain over zirconia presents less of a challenge than for PFM restorations. Pigmented zirconia copings can also be used.¹ If recession or age exposes zirconia margins, they are likely to be less objectionable when compared to conventional PFM margins.¹ Zirconia cores possess the capacity to mask a dark tooth preparation, but a minimum thickness of 0.5 mm is necessary to mask the dark stump shade. This requires ceramists to use proper veneering techniques to produce clinically acceptable, natural tooth-colored restorations.⁸

The artistic techniques and skills used by technicians and ceramists are of the utmost importance. For example, one study has demonstrated that with zirconia restorations, the type of veneering technique used by ceramists affected the transparency and translucency of the resulting restorations.⁸ Another study indicated that different ceramic layer thicknesses significantly influence the final color of PFM restorations, thus affecting how closely restorations achieved the desired shade.⁹ Additionally, other variables controlled by technicians and ceramists include ceramic condensation, thickness, temperature, and number of firing cycles, all of which also affect the esthetics and longevity of the final restorations.¹⁰

The artistic techniques and skills used by technicians and ceramists are of the utmost importance.

With zirconia, proper esthetics can be achieved by choosing stain or color with the least electromagnetic wave length, such as violet, to emphasize light diffusion and create the illusion of depth. Irregularly layering higher-opacity powder to reflect light from within, and blending or contrasting powders with different optical densities to refract or transmit light, creates the appearance of natural dentition. The porcelain layering procedure for layering zirconia restorations is similar to that of more conventional porcelain restorations.¹¹ The major difference is that when layering zirconia, the first layer should be fired at a hotter temperature than recommended by the manufacturer to perform as a bonding agent.¹²

The following describes a precise and artistic technique for fabricating an esthetic and natural-looking implant-supported zirconia restoration for the esthetic zone. When zirconia restorations are properly veneered, they can produce clinically excellent and highly esthetic results. Predictable color matching is possible, and the resulting restorations have the capacity to mask a dark background such as a dark tooth or core build-up material.¹³

Laboratory Protocol

Following creation of the customized zirconia abutment, the zirconia coping was seated on the abutment to check fit (Figs 1 & 2).¹⁴ The margin was cut back 0.5 mm to 1 mm to modify the gingival shade and match the adjacent teeth (Fig 3).

The desired shade of porcelain margin materials was applied to the gingival third of the restoration and fired according to the manufacturer's recommended temperature (Figs 4 & 5). The build-up technique was used to maximize esthetic results by layering one-half to a whole shade darker than the required shade (Fig 6).¹²

Base dentin (Fig 7) and dentin porcelains were built up to full contour (Fig 8). The dentin was cut back to suit the patient's age and the desired shape of the restoration (Fig 9). To embody natural tooth effects, the internal aspects of the restoration were characterized, including the internal incisal edge effects referred to as mamelons (Fig 10).¹² The appearance of the mamelons was created by feathering a thin, stain-like liquid along the incisal edge.¹²

Dentin was removed from the center of the restoration to create a high-value zone, often found in young teeth (Fig 11), and replaced with bright enamel or whitish translucent dentin based on the desired effect (Fig 12). The space between the dentin structures was then filled in with enamel to preserve the shape of the dentin structures (Fig 13). The enamel layer was completed, creating the illusion of depth by utilizing different enamel effects and various optical density powders (Figs 14 & 15).

To reflect the light outward, opacious dentin porcelain was layered roughly 1 mm above the tip of the coping on the palatal aspects of the restoration (Fig 16), then covered with dentin (Fig 17). Enamel porcelain was layered and marginal ridges created (Fig 18). Dentin was removed from the gingival interproximal and replaced with orange-colored opacious dentin (Fig 19).

After the first bake, adjustments were made as needed in the enamel/translucent layer (Figs 20 & 21). The translucent layer was completed using a whitish translucent on the high-value zone, and bluish translucent on the mesial and distal incisal edges (Fig 22). The restoration was fired a final time to create the lifelike esthetic result (Figs 23 & 24).



Figure 2: Zirconia coping was seated on the abutment to assess fit.



Figure 3: Margin was cut back 0.5 mm to 1 mm to modify gingival shade and match adjacent teeth.



Figure 4: The appropriate shade of porcelain margin materials was applied.



Figure 5: The restoration was fired according to manufacturer recommendations.

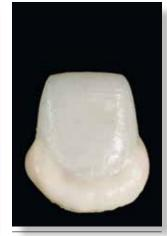

Figure 6: Shade was built up using one-half or a whole shade darker than the required shade.



Figure 7: Base dentins were built up.

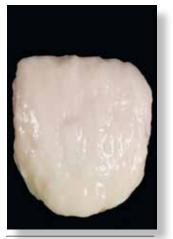

Figure 8: Dentin was built up to full contour.

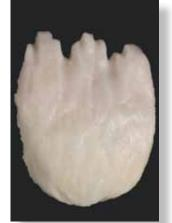

Figure 9: Dentin was cut back according to desired shape and the patient's age.

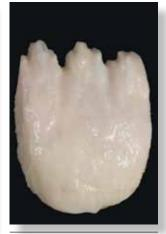

Figure 10: Internal aspects of the tooth were characterized.

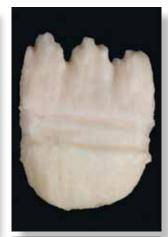

Figure 11: Dentin was removed from the center of the tooth.

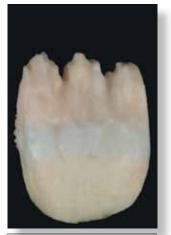

Figure 12: Dentin was replaced with a bright or white translucent dentin.

96

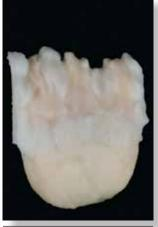

Figure 13: Incisal edges were layered with enamel to preserve the shape of the dentin.

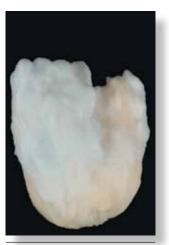

Figure 14: Enamel layer was built up.

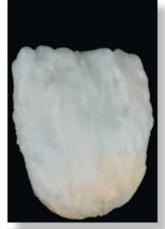

Figure 15: Completed enamel layer.

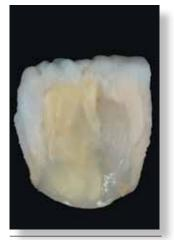

Figure 16: Dentin was built up on the palatal aspects of the restoration.

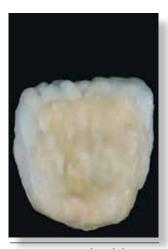

Figure 17: Completed dentin layer.

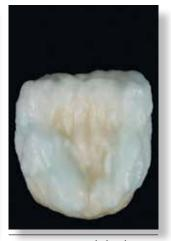

Figure 18: Enamel skin layer was built up with marginal ridges and cingulum.

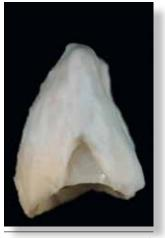

Figure 19: Dentin was removed from the interproximal gingival and replaced with orangecolored opacious dentin.

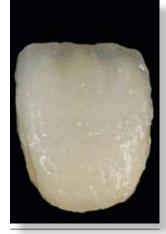

Figure 20: The restoration was fired.

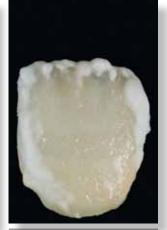

Figure 21: Adjustments were made as needed in the enamel/translucent layer.

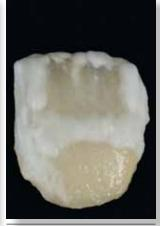

Figure 22: Whitish and bluish translucents, respectively, were applied to the high-value zone and on the mesial and distal incisal edges.

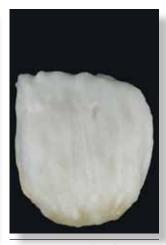

Figure 23: Completed translucent layer.



Figure 24: The restoration was fired a final time.

Conclusion

Although there are many factors that affect the esthetics and strength of allceramic restorations,^{10,15} ultimately it is the precise and artistic technique for fabricating an esthetic and natural-looking implant-supported zirconia restoration that produces a clinically acceptable and highly esthetic result. Therefore, continuing education and effective communication enhance restorative longevity and esthetic excellence. Dentists and technicians must keep abreast of new techniques, understand the patient's needs and expectations, and agree upon the treatment plan. If, as in this case, an oral surgeon or other specialist is needed, interdisciplinary efforts can be combined to execute a successful, esthetic, and long-lasting restoration (Figs 25-32).

97

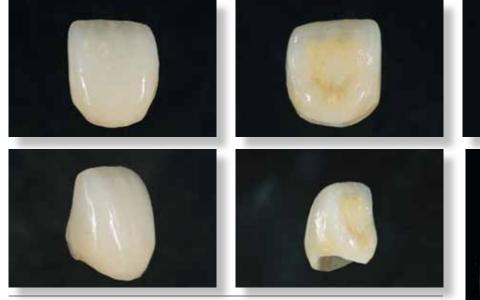

Figures 25-30: Views of the final restorations.

Acknowledgment

The author thanks oral surgeon Dr. Mark Womack (Chico, CA) for his excellent implant surgery and placement.

References

- Christensen GJ. Choosing an all-ceramic restorative material: porcelain-fusedto-metal or zirconia based? J Am Dent Assoc. 2007 May;138(5):662-5.
- 2. Padbury A Jr., Eber R, Wang HL. Interactions between the gingiva and the margin of restorations. J Clin Periodontol. 2003 May;30(5):379-85.
- 3. Raptis NV, Michalakis KX, Hirayama H. Optical behavior of current ceramic systems. Int J Periodontics Restorative Dent. 2006 Feb;26(1):31-4.
- Roediger M, Gersdorff N, Huels A, Rinke S. Prospective evaluation of zirconia posterior fixed partial dentures: four-year clinical results. Int J Prosthodont. 2010;23(2):141-8.
- McLaren EA, Whiteman Y. Ceramics: rationale for material selection. Compend Contin Educ Dent. 2010 Nov-Dec;31(9):666-8, 670, 672 passim; quiz 680, 700.
- Kahng L. Understanding zirconia backgrounds for custom shade matching. J Cosmetic Dent. 2009;24(4):94-100.
- McLaren EA, White SN. Survival of In-Ceram crowns in a private practice: a prospective clinical trial. J Prosthet Dent. 2000;83(2):216-22.
- Luo XP, Zhang L. Effect of veneering techniques on color and translucency of Y-TZP. J Prosthodont. 2010 Aug;19(6):465-70. Epub 2010 Jun 8.

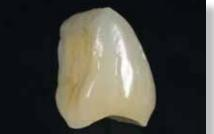

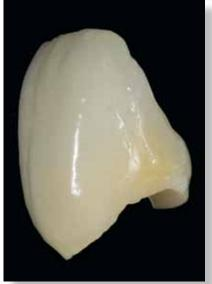

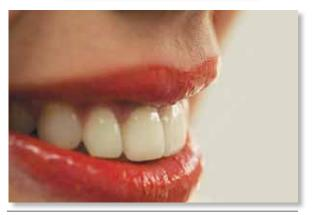

Figure 31: Postoperative right lateral view of restored maxillary central incisors.

- Corciolani G, Vichi A, Louca C, Ferrari M. Influence of layering thickness on the color parameters of a ceramic system. Dent Mater. 2010 Aug;26(8):737-42. Epub 2010 Apr 24.
- Barão VA, Gennari-Filho H, Goiato MC, dos Santos DM, Pesqueira AA. Factors to achieve aesthetics in all-ceramic restorations. J Craniofac Surg. 2010 Nov;21(6):2007-12.
- Vichi A, Louca C, Corciolani G, Ferrari M. Color related to ceramic and zirconia restorations: a review. Dent Mater. 2011 Jan;27(1):97-108. Epub 2010 Nov 30.

- McLaren EA, Giordano RA. Zirconia-based ceramics: material properties, esthetics, and layering techniques of a new veneering porcelain, VM9. Quintessence Dent Technol. 2005;28:99-111.
- Aboushelib MN, Dozic A, Liem JK. Influence of framework color and layering technique on the final color of zirconia veneered restorations. Quintessence Int. 2010 May;41(5):e84-9.
- 14. Watkin A, Kerstein RB. Improving darkened anterior peri-implant tissue color with zirconia custom implant abutments. Compend Contin Educ Dent. 2008 May;29(4):238-40, 242.
- 15. Madan N, Gandhi A. Electro-cautery as an adjunct to crown-lengthening surgery in the management of badly broken down tooth—a case report [Internet]. 2010. Available from: http://www.ispub.com/ journal/the-internet-journal-of-dental-science/volume-9-number-1. html. **jCD**



Figure 32: Postoperative full-face image.



Sang K. Jun is the owner of Bay Dental Laboratory, in Monterey, California. He also is the founder of Sang Jun Arts and Science, in Monterey.



Dr. Rosene graduated from the University of California-San Francisco School of Dentistry in 1985. He has a private practice in Chico, California. Disclosure: The authors did not report any disclosures.

Cosmetic Case Presentation Training

An Ethical on-line course teaches how to gain acceptance for your best services in Any Economy

- \Rightarrow THE NEGATIVE: Requires work by you and your team
- \Rightarrow **THE POSITIVES**:
 - \Rightarrow Teaches a system leading to more acceptance of insurance-free comprehensive dentistry
 - ⇒ Ideal for those with higher levels of training (advanced compendiums, fellowships, specialties) who want use their advanced skills to help more patients
 - ⇒ Provides a lifetime of positive ROI on your investment in 12 on-line sessions + live coaching
 - \Rightarrow Implement as you learn. All materials are on-line for access by the entire team
 - \Rightarrow Designed for offering treatment plans from a baseline of \$5,000 to \$50,000 and more
 - \Rightarrow Not just "tips" but a sequence of events from the first phone call to consultation
 - ⇒ Free membership in the Master Dentists Academy

Limited Time Trial Offer - First lesson \$1.00

Register at: www.masterdentistsacademy.com/aacd Enter Code "AACD" to receive \$496 off first month's tuition or call 866-464-6887

99

The best cosmetic dentists know that in order to **earn** more, they must *learn* more.

Join AACD in Washington, DC, for the annual scientific session, and learn from the best. www.AACDconference.com

Educators Include

Christian Coachman, DDS, CDT Eric Van Dooren, DDS David Garber, DMD Carl Misch, DDS Gordon Christensen, DDS, MSD, PhD Ronald Goldstein, DDS

Learn Outside the Lines

28th Annual AACD Scientific Session May 2 - May 5, 2012 Washington, DC • Gaylord National

AAD

American Academy of Cosmetic Dentistry*

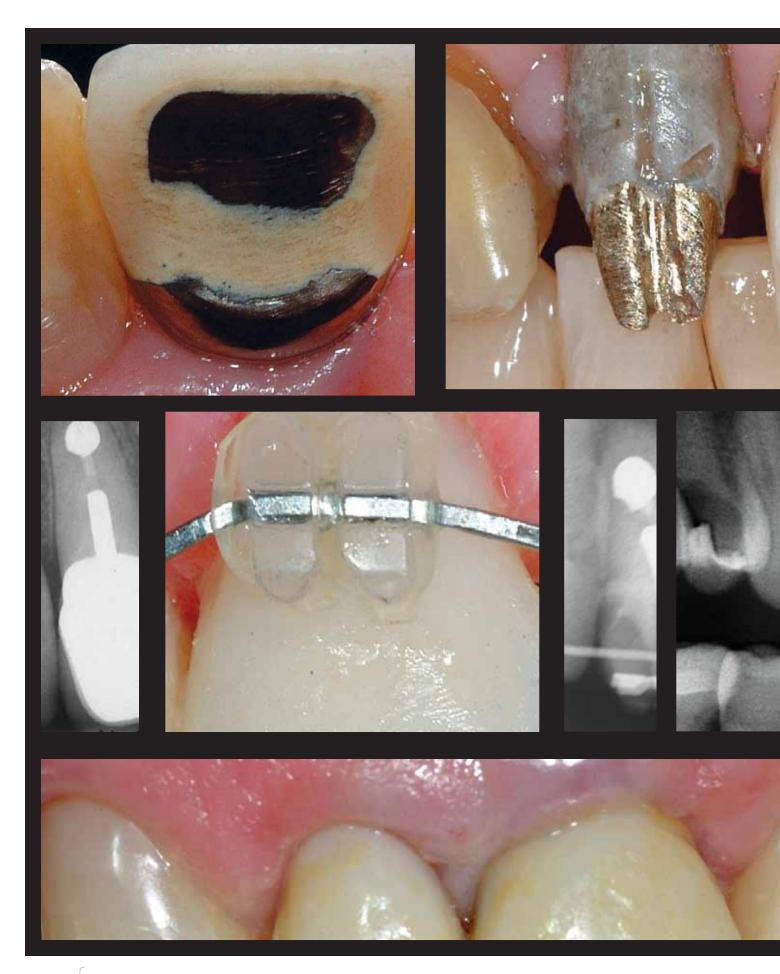

ANTERIOR EXTRACTION & IMPLANT PLACEMENT IN A SEVERELY DEFICIENT SITE

Multidisciplinary Enhancement of Hard and Soft Tissue Profiles

> Sergio Rubinstein, DDS Maurice A. Salama, DMD Henry Salama, DMD David A. Garber, DMD Mark B. Jacob, DDS

The digital version of this article features a webinar opportunity to learn more about this topic.

Abstract

Achieving optimal esthetic restorative results associated with anterior extraction and tooth replacement continues to be one of the most challenging endeavors in reconstructive cosmetic dentistry. When implant therapy is the treatment of choice, the margin for error is further decreased dramatically and methods to minimize and/or eliminate the potential for failure must be employed. This is especially relevant when the tooth to be extracted is associated with significant hard and soft tissue deficiencies. Assessing the patient's expectations, establishing a thorough diagnosis, and choosing the optimal therapeutic options to sequence and design treatment are key considerations for predictable success. Part 1 of this two-part article describes just such a clinical challenge related to the replacement of a severely compromised central incisor, with special emphasis placed on the utilization of pre-extraction orthodontic therapy to enhance the hard and soft tissue profile of the future implant receptor.

> 103

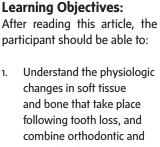

- following tooth loss, and combine orthodontic and surgical techniques and treatment sequencing to help achieve predictable success.
- Understand the benefits of monitoring the actual progress of treatment compared to the original treatment goals, as well as utilizing a team approach and multiple treatment modalities to obtain an ideal result.
- Recognize the possible benefits of "hopeless" teeth in the ideal treatment sequence for an excellent outcome.

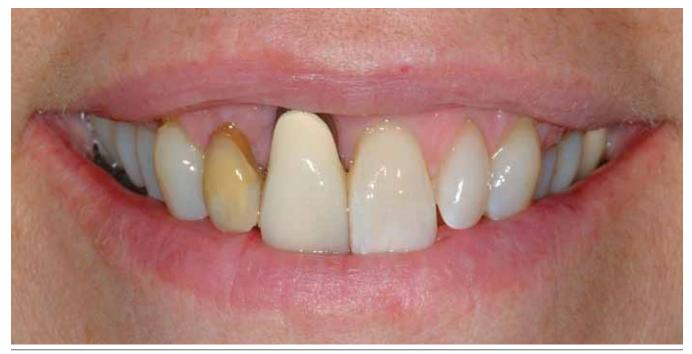

Figure 1: Image displaying the patient's high lip line. She also was unhappy with the cosmetic deformity related to her right central incisor.

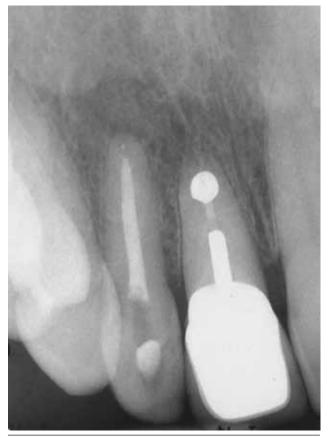

Figure 2: Periapical of #7 and #8.

Introduction

Extraction and implant placement is a functionally predictable therapeutic modality. Esthetic predictability, however, can sometimes prove elusive. This is especially true for the implant replacement of severely compromised anterior teeth with hard and soft tissue deficiencies within the esthetic zone. For the exacting patient facing such circumstances, it becomes incumbent on the clinician to recognize the challenge(s) through a thorough diagnostic protocol and thereafter to choose the optimal therapeutic options for overcoming them. With so many documented therapeutic options for techniques and materials available to clinicians today for reconstructing hard and soft tissue deficiencies, making optimal choices depends very much on the patient's expectations and the specific nature of the site being reconstructed.

This article highlights the decision-making process for the successful replacement of a hopeless maxillary central incisor exhibiting significant deficiencies in a challenging esthetic environment. In addition, special focus is placed on the benefits of utilizing pre-extraction adjunctive orthodontic eruption therapy to optimize the hard and soft tissue of the potential implant recipient site.

Clinical Case

A 57-year-old female presented with a non-contributory medical history except for oral bisphosphonate therapy over a five-year period. The bisphosphonate therapy was discontinued just prior to seeking a dental consultation. The patient's chief complaint at her first appointment was a significant concern about the existing right central incisor, particularly related to the considerable recession, exposed root, and associated cosmetic deformity (Fig 1).

An oral examination recorder generalized (+) mobility levels across her entire dentition except for the maxillary right central IN CONJUNCTION WITH THE GIN-GIVAL RECESSION AND APICO-ECTOMY, THE MAJORITY OF THE OSSEOUS LABIAL PLATE OF THE RIGHT CENTRAL INCISOR HAD RESORBED.

incisor, which exhibited a Class II+ mobility. All posterior teeth presented with a balanced occlusion, a little localized recession, and a history of mild bone loss but were otherwise periodontally stable. The upper right lateral and central incisor had undergone endodontic therapy several years earlier, with the upper central incisor requiring a subsequent apicoectomy (Fig 2).

In conjunction with the gingival recession and apicoectomy, the majority of the osseous labial plate of the right central incisor had resorbed. While the defect on the labial of #8 was significant, it was also localized. Important influencing considerations were the anatomy of the soft tissue defect, having a triangular shape, as well as the lack of any attached gingivae (Fig 3).

Relevant Diagnostic Influences

Relevant diagnostic influences were as follows:

- high patient expectations
- high lip line
- gingival recession resulting in uneven gingival margins
- lack of attached gingivae, #8
- lack of labial plate of bone, #8
- lack of cosmetic smile parameters of balance, harmony, and continuity of form
- lack of shade match, #7.

Upon a thorough clinical evaluation, the lingual aspect of the crown showed aggressive occlusal adjustment on the porcelain and the metal substructure (Fig 4).

Discussion

The interdisciplinary team evaluated all possible treatment options for addressing the patient's chief complaint and enhancing the smile display. Principal among them were regaining balance, harmony, and continuity of form within the esthetic zone. A major concern was the expected position of the interproximal papillae around the central incisor with the anticipated treatment modalities.

To accomplish this goal, reconstruction of the lost bone and soft tissue in the area of the right central incisor is a primary consideration. Myriad surgical techniques are available today that are capable of accomplishing this. To correct such an extensive defect, however, all surgical protocols would require a staged approach of multiple procedures involving both bone

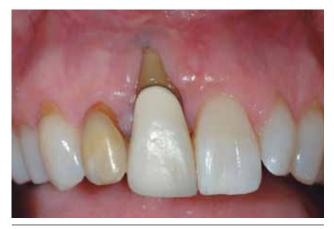

Figure 3: Advanced gum recession of 9 mm with loss of the labial bone. No attached gingivae, with the surrounding tissue extremely inflamed and exhibiting bleeding upon probing.

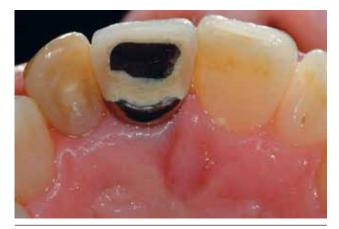

Figure 4: There was a history of aggressive occlusal adjustment on the #8 crown.

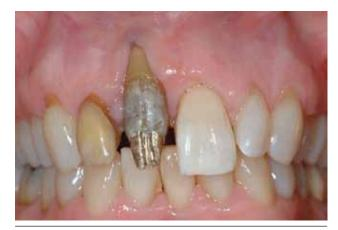

Figure 5a: Labial view of the right central incisor without the PFM crown.

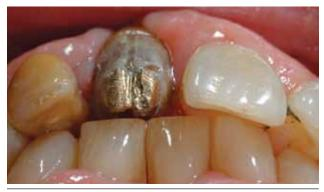

Figure 5b: Incisal view of teeth in occlusion. The gold post is touching the opposing incisor with no clearance for the final restoration.

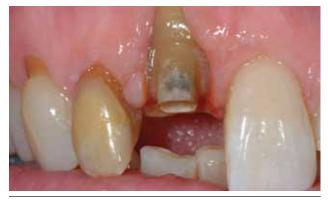

Figure 5c: Adequate incisal clearance must be created for the orthodontic eruption of the root to be accomplished in the absence of occlusal trauma.

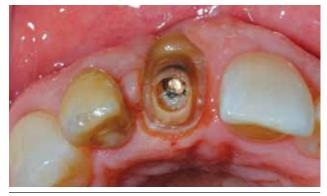

Figure 5d: Incisal view of the canal preparation, creating enough internal retention to prevent dislodgment of the provisional.

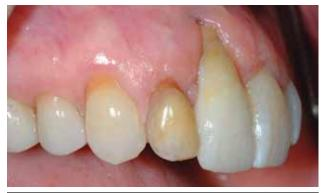

Figure 5e: Provisional restoration permanently cemented.

and soft tissue augmentation^{1,2} with subsequent corrective procedures often required. A patient with a recent five-year history of bisphosphonate therapy would need to be cautioned about such an aggressive approach if a suitable option presented itself. A possible alternative, adjunctive orthodontic eruption, is often considered when the hopeless tooth in question retains a relatively intact apical fiber apparatus capable of influencing the surrounding tissue. This orthodontic therapeutic modality is well documented and has been utilized effectively to help correct restorative, periodontal as well as esthetic clinical challenges.³⁻⁹

The literature also validates that orthodontic eruption stimulates bone deposition at the crest as the tooth migrates coronally. In addition, it has also been widely demonstrated that coronal soft tissue enhancement and an increase in keratinized gingivae can also be predictably accomplished utilizing orthodontic eruption.^{3,7,10} Therefore, whenever possible, the orthodontic solution is always considered right along with surgical options in the correction of hard and soft tissue defects. For this patient in particular, with a history of bisphosphonate therapy, it would also allow the team to more safely evaluate, along with appropriate blood tests, the clinical osseous response and metabolism prior to extraction or more involved surgical intervention such as bone and soft tissue grafting.

Sequence of Therapy

The porcelain-fused-to-metal (PFM) crown was removed to evaluate the remaining tooth structure, existing post, and tooth preparation (Fig 5a). An incisal view showed the tooth/post structure had no lingual/incisal clearance with the opposing dentition, possibly leading to active occlusal trauma¹¹⁻¹⁴ and the mobility pattern evident at initial examination (Fig 5b).

The lack of the lingual concave contour on the post did not allow for a proper anatomy on the final crown, which precluded the final restoration from functioning properly in a harmonic occlusal scheme either in centric occlusion or excursive movements. With caution, the post/tooth interface was opened with a thin diamond bur and, using an ultrasonic scaler, the post was removed and followed by significant tooth preparation to provide the necessary occlusal clearance of tooth/root structure. This allowed for enough clearance during orthodontic eruption (Fig 5c).

The intaglio of the canal was prepared as well, to be a part of the provisional restoration and provide the required retention so that the temporary would not dislodge during orthodontic treatment. This retention was maximized by also permanently cementing it with a resin glass ionomer cement (Fig 5d).

Utilizing a transparent index from a study model and wax-up, a direct technique provisional was fabricated utilizing a bis-acryl composite material. The anatomy of the central incisor was reproduced to match the contour of the adjacent central incisor (Fig 5e).

Orthodontic Treatment

Any orthodontic intervention must be instituted only after inflammatory control has been accomplished. Therefore, oral hygiene instruction, scaling, and root-planing, as well as closed curettage, were performed prior to commencing orthodontic therapy. In addition, adequate retention is always necessary and often requires the inclusion of a minimum of two adjacent teeth, one on each side of the tooth being erupted, to be included in the mechanics deployed.

The orthodontic plan was to bring the root coronally and in a palatal direction to enable the adjacent soft tissue to cover the exposed root.^{3,7,10} Occlusal adjustment to create space with the opposing arch was implemented periodically and as needed, so that the tooth would not be under any undesirable occlusal load.

As the tooth was erupted, a narrower part of the root was brought coronally and diastemas appeared (Fig 6). Therefore, a direct composite facing was created over the existing provisional to reproduce again the full contour of the upper central incisor. New bracket was placed, again more gingivally, as orthodontic treatment had not been completed (Fig 7).

Following five weeks of the new orthodontic treatment, a periapical radiograph was taken to verify the progress and evaluate how much root still remained (Fig 8).

It was determined that orthodontic treatment was complete as the desired gingival architecture had been regenerated. At this point, the orthodontic mechanics were stabilized for three months to allow the tissue surrounding the erupted tooth to fully mature and mineralize prior to any surgical procedures (Fig 9).

After three months of splinting, the braces were removed, the remaining root fragment of the central incisor was extracted, and the lateral incisor previously endodontically treated was prepared for a new provisional supporting a cantilever central incisor. The gingival contour of the central incisor was purposely under-contoured to allow for a larger volume of soft tissue to mature around it. Having a normal gingival contour would tend to direct the healing soft tissue in a gingival direction and the intent was to create as much volume of soft tissue as possible (Fig 10).

To prevent any undesirable rotation of the provisional, it was cemented temporarily on the lateral incisor and a lingual wire was bonded to the adjacent central incisor (Fig 11).

Three months after extraction and temporization, a flap revealed adequate bone volume was created post-orthodontic eruption (Fig 12). However, given the demanding esthetic environment and the expectations of the patient, it was decided to over-engineer the case and further enhance labially utilizing a corti-cancellous autogenous graft in a staged approach (Fig 13).

After proper healing of the bone graft and allowing the soft tissue to mature (Fig 14), implant planning was done with the advantage of computerized tomography. Not only was the intent to plan for the best implant position in relation to an esthetic outcome, but also to measure the bone density after all implemented treatment modalities.

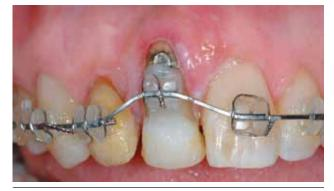

Figure 6: As the tooth is erupted, a narrower part of the root is brought coronally and diastemas appear.

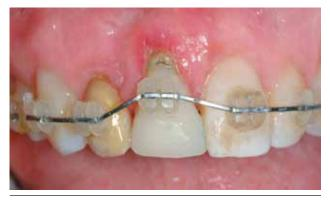

Figure 7: Modification of existing provisional to maintain original mesio-distal tooth width and form. Gingival tissues are rapidly adapting to the new tooth position.

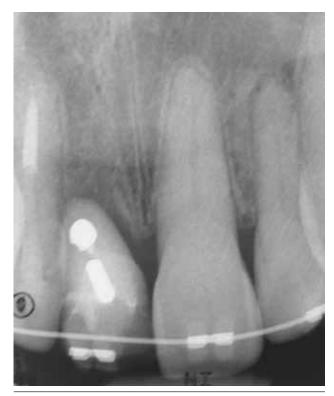

Figure 8: Radiograph after five weeks of orthodontic treatment.

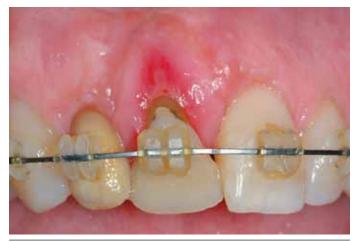

Figure 9: New orthodontic treatment completed in five weeks to meet the original objective of improving soft tissues and balancing gingival levels.

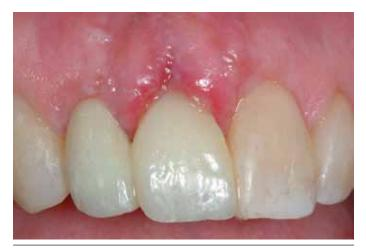

Figure 10: The #8 pontic using a subgingivally under-contoured provisional restoration splinted and cantilevered to the lateral incisor and bonded to the adjacent central incisor.

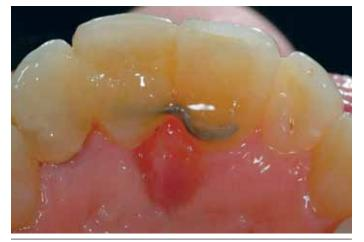

Figure 11: Lingual wire bonded to the adjacent central incisor to prevent rotation on the provisional.

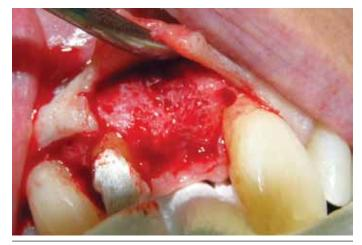

Figure 12: Bone profile post-orthodontic enhancement.

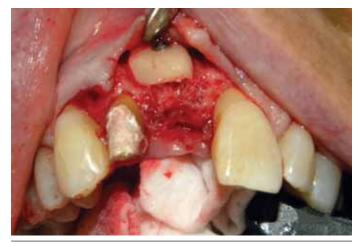

igure 13: Bone graft in place, screw-retained for increased stability.

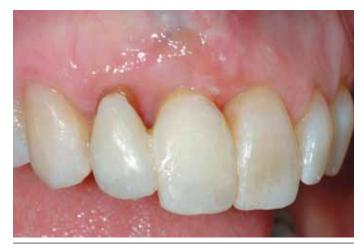

Figure 14: Provisional in place after the healing of the bone graft.

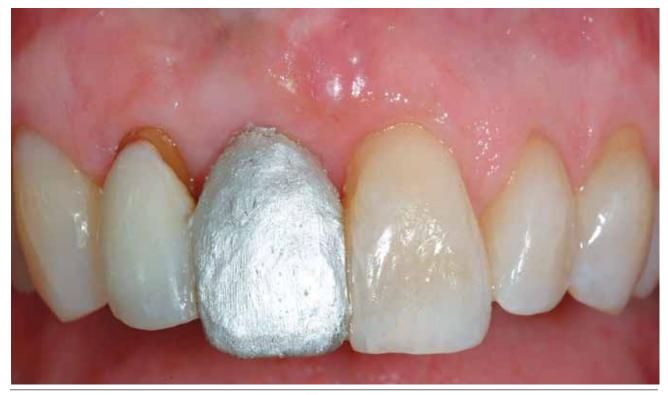

Figure 15: Colloidal silver painted over existing provisional to highlight tooth contours on the CT image.

After four months of healing, colloidal silver was painted on the provisional to have as a radiopaque reference of the outer contours of the provisional in relation to the available buccalpalatal bone. A computerized tomogram (CT) was taken to generate a digitally-planned surgery (Fig 15).

With the CT information, the implant type, size, width, and length were selected and placed in the best position to enable the projected final restoration to have a properly placed implant (Fig 16). A final impression was taken to create an accurate model to use for a computer-generated surgical guide.

Four months later the provisional was removed and the implant placed with the use of the computer-generated guide, which resembled the computerized planned position. The tissue was allowed to heal for six months^{1,2,8,9,15} (Fig 17).

Once it was determined the implant was osseo-integrated, it was conservatively uncovered and a stock abutment was utilized to support a provisional (Figs 18a & 18b). It is important to let the soft tissue heal for several weeks and mature around the abutment. Once the proper soft tissue profile has been created around the implant-abutment-provisional restoration, a final impression can be taken in order to finalize the restoration in the laboratory.

Conclusion

Clearly, when a tooth has been lost or recently extracted and is associated with significant deficiencies, surgical reconstruction or restorative illusions are the only options remaining to clinicians. However, when a hopeless tooth still retains a critical degree of intact apical attachment apparatus, then "orthodontic

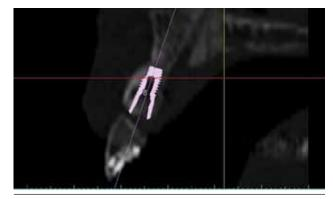

Figure 16: Computerized planning for best possible implant placement.

A MAJOR CONCERN WAS THE EXPECTED POSITION OF THE INTERPROXIMAL PAPILLAE AROUND THE CENTRAL INCISOR WITH THE ANTICIPATED TREATMENT MODALITIES.

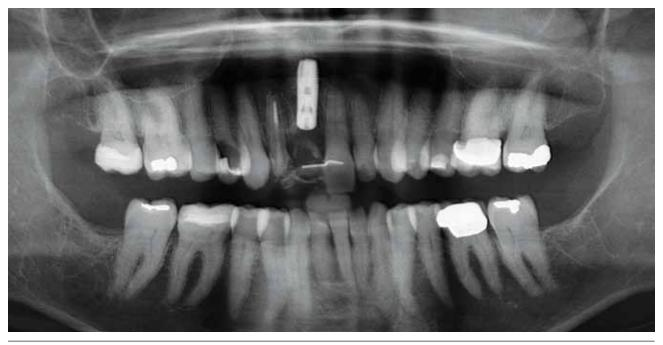

Figure 17: Periapical radiograph showing implant in position.

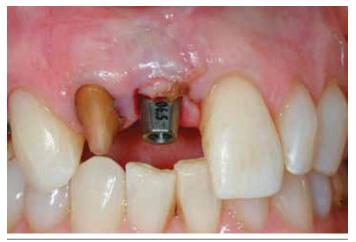

Figure 18a: Implant conservatively uncovered and stock abutment placed to support a provisional restoration.

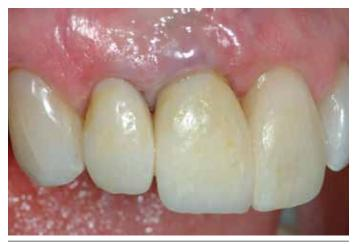

Figure 18b: Lateral and central incisors with provisional restorations.

extrusion" may be a viable modality to recreate lost hard and soft tissue profiles. This is especially true for patients that may require a cautious surgical approach. Therefore, we must revise our treatment design and make the necessary adjustments during therapy based on the implemented techniques, anticipated results, and host response. Mid-course evaluation can be critical and extremely helpful, even if a change of treatment modalities or sequencing is required. In the case discussed here, multiple treatment modalities—orthodontic, surgical, digital, and restorative—were utilized to regain balance, harmony, and continuity of form in a challenging esthetic environment.

Knowledge and experience can lead us to a proper decisionmaking process. Part 1 of this article described the diagnosis and tissue reconstructive phase of a severely deficient and hopeless central incisor. Through orthodontic enhancement of bone and soft tissue followed by surgical bone augmentation, an optimal foundation was established for an ideally positioned implant placement. In Part 2 of this article, the authors will describe the restorative and finalizing steps required to successfully follow through on the tissue reconstructive phase and achieve the desired esthetic result.

References

- Touati B. Treatment planning for esthetic anterior single-tooth implants. In: R Romano, editor. The art of treatment planning: dental and medical approaches to the face and smile. London: Quintessence; 2009. p. 67-73.
- Saadoun PA. Multifactorial parameters in peri-implant soft tissue management. In: R Romano, editor. The art of treatment planning: dental and medical approaches to the face and smile. London: Quintessence 2009. p. 77-153.
- 3. Salama H, Salama M. The role of orthodontic extrusive remodeling in the enhancement of soft and hard tissue profiles prior to implant placement:

KNOWLEDGE AND EXPERIENCE CAN LEAD US TO A PROPER DECISION- MAKING PROCESS.

a systematic approach to the management of extraction site defects. Int J Periodontics Restorative Dent. 1993 Aug;13(4):312-33.

- Korayem M, Flores-Mir C, Nassar U, Olfert K. Implant site development by orthodontic extrusion: a systematic review. Angle Orthod. 2008 Jul;78(4):752-60.
- Ghezzi C, Masiero S, Silvestri M, Rasperini G. Orthodontic treatment of periodontally involved teeth after tissue regeneration. Int J Periodontics Restorative Dent. 2008 Dec;28(6):559-67.
- Maeda S, Ono Y, Nakamura K, Kuwahara T. Molar uprighting with extrusion for implant site bone regeneration and improvement of the periodontal environment. Int J Periodontics Restorative Dent. 2008 Aug;28(4):375-81.
- 7. Ogihara S, Marks MH. Enhancing the regenerative potential of guided tissue regeneration to treat an intrabony defect and adjacent ridge deformity by orthodontic extrusive force. J Periodontol. 2006 Dec;77(12):2093-100.
- 8. Rubinstein S, Nidetz A, Hoshi M. A multidisciplinary approach to single-tooth replacement. QDT. 2004;27:157-175.
- 9. Rubinstein S, Nidetz A, Heffez L, Toshi F. Prosthetic management of implants with different osseous levels. QDT. 2006;29:147-56.
- Mantzikos T, Shamus I. Forced eruption and implant site development: Soft tissue response. Am J Orthod Dentofac Orthoped. 1997 Dec;112(6):596-606.
- Ramfjord SP, Ash MM Jr. Significance of occlusion in the etiology and treatment of early, moderate and advanced periodontitis. J Periodontol. 1981 Sep;52(9):511-7.
- 12. Ericsson I, Lindhe J. Lack of effect of trauma from occlusion on the recurrence of experimental periodontitis. J Clin Periodontol. 1977 May;4(2):115-27.
- Schluger S, Youdelis R, Page R, Johnson R. Occlusal traumatism as an etiologic factor. In: Periodontal disease. Philadelphia: Lea & Febiger; 1978. p. 107-132.
- 14. Poiate IA, de Vasconcellos AB, de Santana RB, Poiate E. Three-dimensional stress distribution in the human periodontal ligament in masticatory, parafunctional, and trauma loads: finite element analysis. J Periodontol. 2009 Nov;80(11):1859-67.
- Schropp L, Isidor F, Kostopoulos L, Wenzel A. Optimizing anterior esthetic with immediate implant placement and single-implant treatment. Int J Periodontics Restorative Dent. 1999;19(1):21-9. jCD



Dr. Rubinstein received his dental degree in 1980 and completed a specialty program in periodontal prosthetics at the University of Illinois College of Dentistry. He has a practice in Skokie, Illinois. Dr. Rubinstein can be contacted at oralrehab1@gmail.com

Dr. Maurice Salama is a visiting professor of periodontics at Nova University in Ft. Lauderdale, Florida, and a clinical assistant professor of periodontics at the Medical College of Georgia. He has a practice in Atlanta, Georgia.

Dr. Henry Salama is director of implant surgery at the University of Pennsylvania (UP) School of Dental Medicine. He also is a clinical assistant professor in the UP's Department of Restorative Dentistry. He has a practice in Atlanta, Georgia.

Dr. Garber is a clinical professor of oral rehabilitation and clinical professor of periodontics at the Medical College of Georgia. He also is a clinical professor in the department of prosthodontics at the University of Texas Health Science Center. He has a practice in Atlanta, Georgia.

Dr. Jacob is director of oral and maxillofacial surgery and facial trauma, and co-director of a general dental practice residency at NorthShore University HealthSystem in Highland Park, Illinois.

Disclosure: The authors have relationships with numerous manufacturers and have financial interest in most new developments in the science and art of dentistry over the past two decades. They did not report any disclosures specific to the content of this article.

AACD Self-Instruction Continuing Education Information



General Information

This continuing education (CE) self-instruction program has been developed by the American Academy of Cosmetic Dentistry (AACD) and an advisory committee of the *Journal of Cosmetic Dentistry*.

Eligibility and Cost

The exam is free of charge and is intended for and available to AACD members only. It is the responsibility of each participant to contact his or her state board for its requirements regarding acceptance of CE credits. The AACD designates this activity for 3 continuing education credits.

Testing and CE

The self-instruction exam comprises 10 multiplechoice questions. To receive course credit, AACD members must complete and submit the exam and answer at least 70% of the questions correctly. Participants will receive tests results immediately after taking the examination online and can only take each exam once. The exam is scored automatically by the AACD's online testing component. The deadline for completed exams is one calendar year from the publication date of the issue in which the exam appeared. The exam is available online at www.aacd. com. A current web browser is necessary to complete the exam; no special software is needed.

Note: Although the AACD grants these CE credits, it is up to the receiving governing body to determine the amount of CE credits they will accept and grant to participants.

Verification of Participation (VOP)

VOP will be sent to AACD members via their My-AACD account upon pass completion. Log onto www.aacd.com to sign into your MyAACD account.

For members of the Academy of General Dentistry (AGD): The AACD will send the AGD proof of your credits earned on a monthly basis. To do this, AACD must have your AGD member number on file. Be sure to update your AGD member number in your AACD member profile on MyAACD.com.

All participants are responsible for sending proof of earned CE credits to their state dental board or agency for licensure purposes.

Disclaimer

AACD's self-instruction exams may not provide enough comprehensive information for participants to implement into practice. It is recommended that participants seek additional information as required. The AACD Self-Instruction Program adheres to the guidelines set forth by the American Dental Association Continuing Education Recognition Program (CERP), and the AGD Program Approval for Continuing Education (PACE).

Questions and Feedback

For questions regarding a specific course, information regarding your CE credits, or to give feedback on a CE self-instruction exam, please contact the AACD Executive Office by e-mailing meetings@aacd.com or by calling 800.543.9220 or 608.222.8583.



American Academy of Cosmetic Dentistry is an ADA CERP Recognized Provider CONTINUING APPROVED EDUCATION

ADA CERP is a service of the American Dental Association to assist dental professionals in identifying quality providers of continuing dental education. ADA CERP does not approve or endorse individual courses or instructors, nor does it imply acceptance of credit hours by boards of dentistry. AACD designates this activity for 3 continuing education credits. Concerns or complaints about a CE provider may be directed to the provider or to ADA CERP at www.ada.org/goto/cerp.

Reconstructive Phase Therapy (Implants)

The 10 multiple-choice questions for this Continuing Education (CE) self-instruction exam are based on the article, "Anterior Extraction & Implant Placement in a Severely Deficient Site: Multidisciplinary Enhancement of Hard and Soft Tissue Profiles," by Drs. Sergio Rubinstein, Maurice A. Salama, Henry Salama, David A. Garber, and Mark B. Jacob. This article appears on pages 102-111.

The examination is free of charge and available to AACD members only. AACD members must log onto www.aacd.com to take the exam. **Note that only Questions 1 through 5 appear here in the printed version of the** *jCD*; **they are for readers' informa-tion only**. The complete, official self-instruction exam is available online only—completed exams submitted any other way will not be accepted or processed. A current web browser is necessary to complete the exam; no special software is needed. The AACD is a recognized credit provider for the Academy of General Dentistry, American Dental Association, and National Association of Dental Laboratories. For any questions regarding this self-instruction exam, call the AACD at 800.543.9220 or 608.222.9540.

- 1. The most likely reason for the Class II+ mobility and recession of the maxillary right central incisor is:
- a. history of bisphosphonate therapy.
- b. excessive tooth brushing.
- c. active occlusal trauma.
- d. failed root canal.
- 2. Of the following, the most clinically difficult diagnostic influence(s) would be:
- a. high lip line and high patient expectations.
- b. low lip line and gingival recession.
- c. uneven gingival margins.
- d. lack of lingual plate of bone.
- A major concern in this case is the interproximal papillae around the central incisor. In order to correct this extensive defect:
- a. multiple surgical procedures to augment bone and soft tissue should be completed at the same time.
- b. multiple procedures involving bone and soft tissue augmentation will be needed with a staged approach.
- c. [the defect cannot be managed well due to the history of bisphosphonate therapy].
- d. the hopeless tooth should be extracted as soon as possible to preserve bone and soft tissue.

- 4. Regarding correction of hard and soft tissue defects, orthodontic eruption:
- a. should be considered after the hard and soft tissue defects have been corrected.
- b. will eliminate the need for surgical correction of hard and soft tissue defects.
- c. will enhance coronal soft tissue and increase keratinized gingivae.
- will minimize bone deposition at the crest as the tooth migrates coronally.
- 5. During orthodontic eruption, the tooth was:
- a. erupted coronally and in a palatal direction to allow the adjacent soft tissue to cover the exposed root.
- b. erupted in a buccal direction to enable bone and soft tissue to follow the tooth from the palatal side.
- c. first submerged to create additional bone and soft tissue at the base of the tooth prior to eruption.
- d. monitored to maintain light occlusion to stimulate bone formation.

To see and take the complete exam, log onto www.aacd.com.

All-new AACD live education experience series Unplugged Madison, WI | March 9-10, 2012 **BONDING** with Corky Willhite, DDS

Register today! Attendance extremely limited. www.aacd.com/unplugged



Advertiser Index

3M ESPE	
AACD	aacd.com 60, 71, 78,
Academy of Facial Esthetics	FacialEsthetics.org
Aurum Ceramic Dental Laboratorie	s aurumgroup.com 51
Big Case Marketing	bigcasemarketing.com99
BioHorizons	BioHorizon.com84
ChaseHealthAdvance	ChaseHealthAdvance.com56
Cosmedent	cosmedent.com 19
Dear Doctor	deardoctor.com82
Ivoclar Vivadent	ivoclarvivadent.com IFC, IBC
Knight Dental Group	knightdentalgroup.com41
LK Dental Studio	lkdentalstudio.com
MAC, by Dental Technologies Inc	BC
Patient News	patientnews.com5
PerioProtect	PerioProtect.com
Rosemont Media	rosemontmedia.com63
Seattle Study Club	seattlestudyclub.com74
Six Month Smiles	sixmonthsmiles.com11
Springstone Patient Financing	springstoneplan.com

Experience the power of bluephase.

"Excellent combination of performance, features, and cost."

lig

- An independent, non-profit, dental education and product testing foundation (Clinicians Report, Oct. 2010)*

The power to cure all materials, all the time!

I y w a v e

With 1,200 mW/cm2 of power and patented polywave[™] LED technology, bluephase G2 gives you the ability to cure all dental materials all the time.^{**} A corded "back-up" power supply and an internal cooling system provide continuous curing even during the most extensive cases. **Contact your dealer representative today to experience the power of bluephase**[®]!



ivoclarvivadent.com

*Contact lvoclar Vivadent for the full report or go to www.cliniciansreport.org. Call us toll free at 1-800-533-6825 in the U.S., 1-800-263-8182 in Canada. ©2011 lvoclar Vivadent, Inc. bluephase, and polywave are trademarks of lvoclar Vivadent. ** All materials known to date in the range of 380 – 515 nm

bluephase® G2



Kim Malotky actual macstudio patient

Dentistry by Dr. Ann Malotky redding, california

MACSTUDIO. A SMILE FOR EVERY STORY[™]

MACSTUDIO, by MicroDental, is a family of highly aesthetic and functional restorations that are designed to help create lasting impressions for your patients and practice.

By combining master level artistic and technical skills, MACSTUDIO restorations are crafted with the ultimate attention to detail and expertise. Featuring a truly collaborative approach to smile design, MACSTUDIO is a perfect complement to many occlusal philosophies—whether the patient requires a single unit or a complex aesthetic rehabilitation.

To offer your patients the life-changing and AACD GALLERY AWARD-WINNING dentistry that has been achieved using MACSTUDIO restorations, contact MicroDental today.

DUBLIN, CALIFORNIA 800.229.0936 LAS VEGAS, NEVADA 800.933.6838 VANCOUVER, BC 800.561.0926



www.macstudio.com